



PATIENT

Oscar Friedrich

SPECIES

Feline

BREED

DSH

SEX

MN

AGE

17 years

WEIGHT

15.5 lbs

INTERPRETED BY

Tam Mengine, DVM,
 DABVP (canine/feline
 practice)

IMAGING PERFORMED BY

Becca Hamilton

HOSPITAL NAME

Martinsville Veterinary
 Hospital

REFERRING VET

Dr. Shendell

INVOICE

10992

DATE

12/19/2025

PRESENTING CLINICAL SIGNS

Murmur, behavior changes,

Abnormal PE/Chem/CBC/UA Results: ProBNP 1,064 pmol/L.

PRESENTING CLINICAL SIGNS.

ULTRASONOGRAPHIC EXAMINATION OF THE HEART

FELINE CARDIAC PARAMETERS	BODY WEIGHT (kg)	HR (BPM)	IVSd (cm)	LVIDd (cm)	LVWd (cm)	FS (%)	EF (%)
NORMAL PARAMETER	-----	150-240	0.3-0.6	1.0-2.1	0.25-0.6	35-67	80-100
PATIENT	7.0 kg	NM	0.5	1.8	0.7	70	NM
FELINE CARDIAC PARAMETERS	LA/AO (m-mode long axis)	LA/AO HEART BASE (Sisson)	LAD LA MAX 4 Chamber		LVOT VEL. (m/s)	RVOT VEL. (m/s)	IVRT (m/)
NORMAL PARAMETER	<1.5	1.6	0.7-1.7		<1.6	<1.3	40-60
PATIENT	1.45	1.45	NM		1.01	0.85	65
Adapted from June Boon, Veterinary Echocardiography, 1998 Sisson D et al. JVIM 1991; 5: 232, Jacobs et al. Am J Vet Res 1985; 46:1705							

Cardiac Presentation

The **left atrium** is of normal size with no evidence of spontaneous echocardiographic contrast or thrombus formation. The **left ventricle** is normal in diameter with increased free wall thickness in diastole, and demonstrates good systolic function. The interventricular septum is of normal thickness in diastole. The **right atrium** is subjectively of normal size and **right ventricle** dimensions and systolic function are subjectively normal. There was no evidence of chordae tendineae rupture or valvular prolapse in either valve and no vegetative lesions were seen. The **mitral, tricuspid, aortic and pulmonary valves** all exhibit normal appearance and function. The **main pulmonary artery** appears normal. There is no evidence of pulmonary hypertension. There is no evidence of pericardial or pleural effusion, and no masses are seen.

ULTRASONOGRAPHIC FINDINGS

Hypertrophic Cardiomyopathy (HCM) Phenotype – ACVIM Stage B1

INTERPRETATION OF THE FINDINGS & FURTHER RECOMMENDATIONS

- If not already performed, a blood pressure measurement and T4 level should be checked, as systemic hypertension and hyperthyroidism can cause a reversible HCM phenotype.
- There is no cardiac medication warranted at this time.



PATIENT

Oscar Friedrich

SPECIES

Feline

BREED

DSH

SEX

MN

AGE

17 years

WEIGHT

15.5 lbs

INTERPRETED BY

Tam Mengine, DVM,
 DABVP (canine/feline
 practice)

**IMAGING
 PERFORMED BY**

Becca Hamilton

HOSPITAL NAME

Martinsville Veterinary
 Hospital

REFERRING VET

Dr. Shendell

INVOICE

10992

DATE

12/19/2025

- HCM is a progressive disease in some cats, thus if the patient is asymptomatic, recheck echocardiogram in 6 - 12 months is recommended. The client should monitor for clinical signs such as respiratory distress or signs of an aortic thromboembolism, which would warrant emergent care.
- Serial monitoring with proBNP may help provide evidence of disease progression in the absence of echocardiogram, and if there is significant progression of proBNP levels, then an urgent recheck echocardiogram would be indicated.
- If anesthesia is needed, then the following recommendations would apply:
 1. Avoid drugs that may cause tachycardia, such as ketamine, xylazine, atropine and glycopyrrolate. Atropine or glycopyrrolate can be used if the HR falls below 130 and blood pressure is low during the procedure.
 2. Pre-medicate with an opiate, and if needed a benzodiazapene. Oral gabapentin 2 hours prior to the procedure can also help lessen anesthetic needs.
 3. Induction with propofol or alfaxalone
 4. Maintenance anesthesia on isoflurane or sevoflurane
 5. The safety of dexmedetomidine in cats with HCM is debated, but a single dose of 3-5ug/kg IV is likely safe, if needed.
 6. IV fluids should be used at modest doses, starting at 2ml/kg/hr.
 7. Continuous monitoring of ECG, pulse ox and blood pressure is recommended.





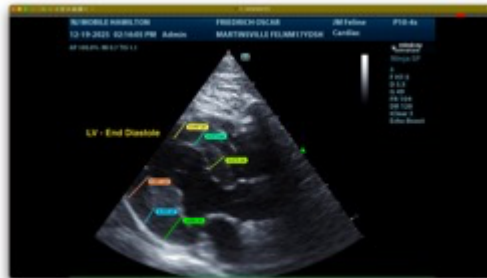

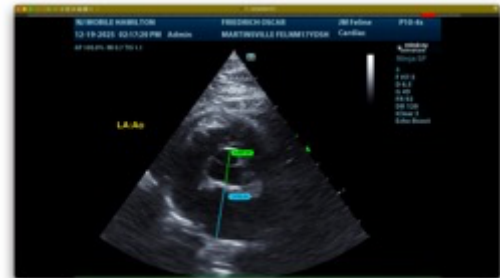

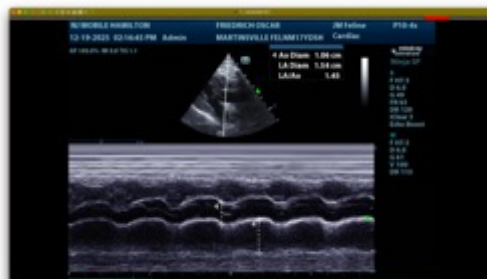

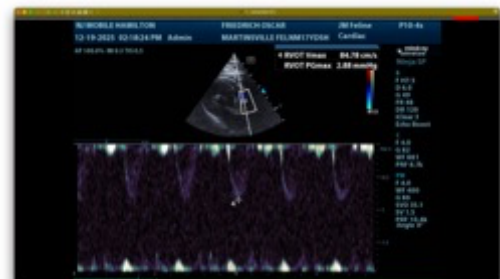

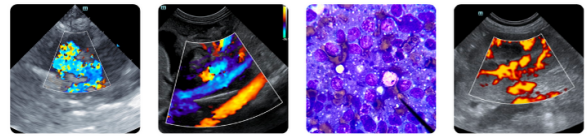

PATIENT

Oscar Friedrich

SPECIES

Feline

BREED

DSH

SEX

MN

AGE

17 years

WEIGHT

15.5 lbs

INTERPRETED BY

Tam Mengine, DVM,
DABVP (canine/feline
practice)

**IMAGING
PERFORMED BY**

Becca Hamilton

HOSPITAL NAME

Martinsville Veterinary
Hospital

REFERRING VET

Dr. Shendell

INVOICE

10992

DATE

12/19/2025



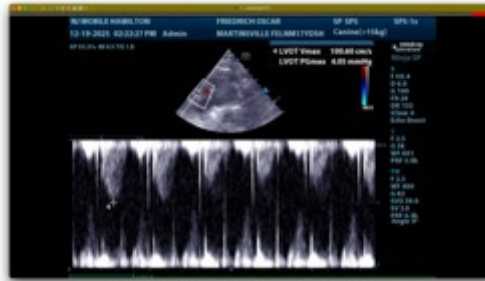

The information and recommendations provided are based on the images presented by the referring veterinarian/sonographer. No evaluation can be communicated regarding pathology that was not visible in the image/video clips provided.

Thank you for this referral. If the clinical or image interpretation does not parallel your findings or if I can be of any further assistance please contact me.

Tam Mengine, DVM, DABVP (canine/feline practice)

info@SonoPath.com