



**PATIENT PRESENTING CLINICAL SIGNS**

Kau-Kau Paredes S: not eating for the past 2 days vomiting with hairballs, bile no c/s/d o said that backyard was being fumigated for poison ivy 2 weeks ago indoor/outdoor o changed diet on Friday, since then not eating was eating kitten food, dry now eating adult, lams O: mild dehydrated, 5% tense on abdomen palpation

**SPECIES**

Feline

**RADIOGRAPHIC STUDY OF ABDOMEN AND THORAX**

Orthogonal views of the abdomen and thorax are available for review totaling 6 images. Two ventrodorsal views, and four lateral views.

**BREED**

Domestic Short Hair

**RADIOGRAPHIC FINDINGS**

**ABDOMEN**

**SEX**

Male

The stomach contains a moderate amount of gas admixed with heterogeneous opaque ingesta material, which redistributes with the patient position.

The small intestines are normally distributed, of normal diameter, contain a moderate amount of gas, and mildly homogeneous soft tissue fluid material.

**AGE**

1 Year

No evidence of radiopaque gastrointestinal foreign material or mechanical obstruction.

The spleen is mildly diffusely enlarged with convex peripheral and mesenteric margins.

The liver and renal silhouettes are normal in size, shape, and contour.

**INTERPRETED BY**

Tilde Rodrigues Froes, DMV, MSc., Dr. Med Vet., Dipl. CBraRVet

The urinary bladder is moderately filled with the apex in the plane of cranial L6 and is homogeneously soft tissue opaque.

The descending colon contains a small amount of heterogeneous soft tissue opaque fecal material.

The abdominal serosal detail is normal.

**HOSPITAL NAME**

Animal Paradise Hospital

**THORAX**

The cervical and thoracic trachea are normal.

The cardiac silhouette spans approximately 55% of the thoracic width, 2.5 intercostal spaces, with normal shape and contour. (VHS = 7.5). The pulmonary vessels are normal.

**REFERRING VET**

Dr. Kristen Hellwarth

The pulmonary parenchyma is normal in opacity.

The pleural space and mediastinum are normal.

**INVOICE**

59699

The diaphragm and thoracic wall are unremarkable.

The collimated musculoskeletal structures are unremarkable.

**DATE**

8-15-23



**PATIENT RADIOGRAPHIC DIAGNOSIS**

- Kau-Kau Paredes
- Mild splenomegaly, considering the patient's age, the differentials diagnosis includes hypersplenism, lymphoid hyperplasia, extramedullary hematopoiesis, correlated systemic infectious agent (FIP, FIV), less likely infiltrative round cell neoplasia.
  - No evidence of mechanical gastrointestinal obstruction, radiopaque foreign material, or indirect signs of linear foreign material.
  - Normal thorax.
- SPECIES**
- Feline

**INTERPRETATION OF THE FINDINGS & FURTHER RECOMMENDATIONS**

**BREED** Domestic Short Hair

The radiographic findings of mild splenomegaly could or could not be correlated to the present clinical signs. An association of this finding with laboratory analysis is suggested.

**SEX** Male

There are no radiographic signs of abnormalities in the gastrointestinal tract that explains the clinical signs. Consider as differential diagnosis, nonobstructive gastroenteritis, dietary indiscretion, inflammatory bowel diseases, or infectious parasitic. Recommend supportive care and consider abdominal ultrasound if patient fails to improve or worsens, and for analysis of the spleen and better evaluation of the gastrointestinal tract's wall layering, content, and motility.

**AGE**

1 Year

**INTERPRETED BY**

Tilde Rodrigues Froes, DMV, MSc., Dr. Med Vet., Dipl. CBraRVet

**HOSPITAL NAME**

Animal Paradise Hospital

**REFERRING VET**

Dr. Kristen Hellwarth

**INVOICE**

59699

**DATE**

8-15-23





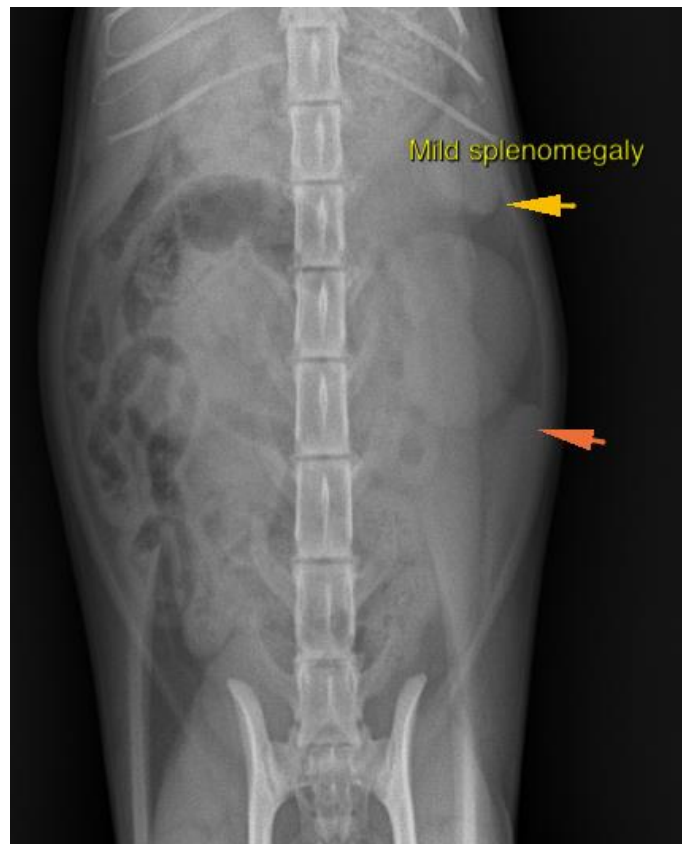

**PATIENT**

Kau-Kau Paredes

**SPECIES**

Feline

**BREED**

Domestic Short Hair

**SEX**

Male

**AGE**

1 Year

**INTERPRETED BY**

Tilde Rodrigues Froes,  
DMV, MSc., Dr. Med  
Vet., Dipl. CBraRVet

**HOSPITAL NAME**

Animal Paradise  
Hospital

**REFERRING VET**

Dr. Kristen Hellwarth

**INVOICE**

59699

**DATE**

8-15-23



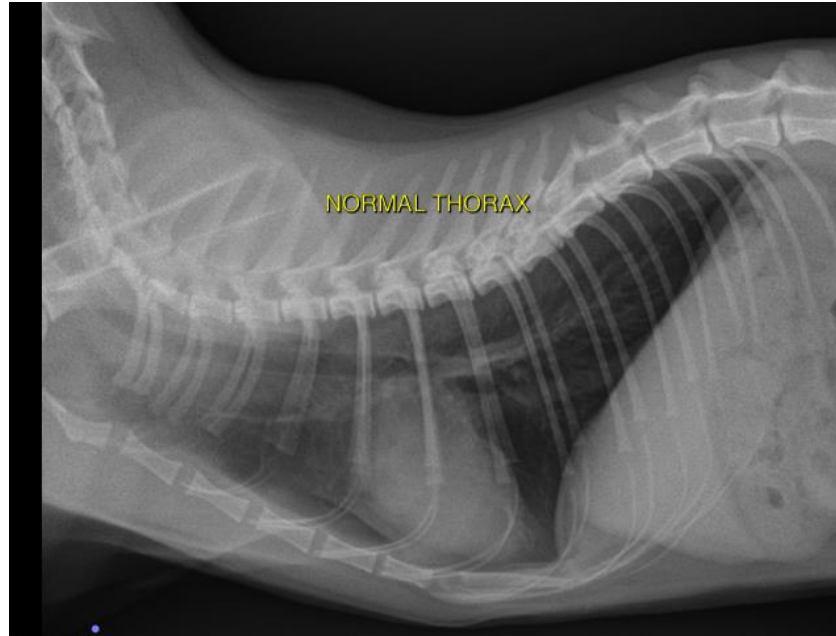

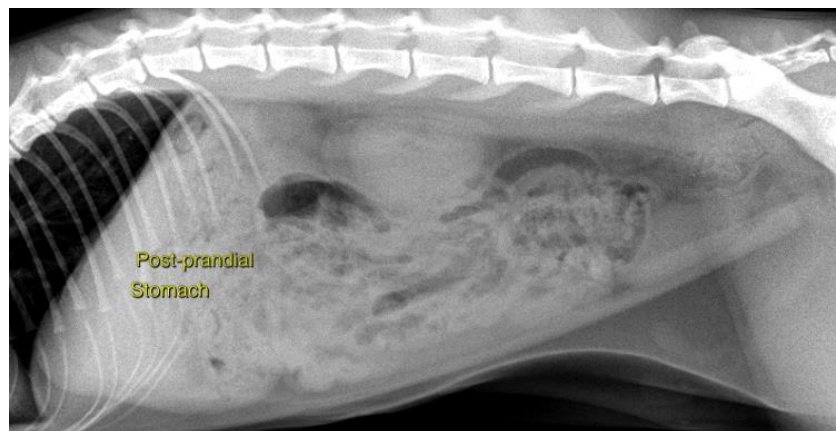

The information and recommendations provided are based on the images presented by the referring veterinarian. No evaluation can be communicated regarding pathology that was not visible in the image/video clips provided.

Thank you for this referral. If the clinical or image interpretation does not parallel your findings or if I can be of any further assistance please contact me.

Tilde Rodrigues Froes, DMV, MSc., Dr. Med.Vet., Dipl.CBraRVet  
info@sonopath.com