


PATIENT

Hunter Walcott

PRESENTING CLINICAL SIGNS

Anorexic and vomiting and diarrhea for 2 days.
 Abnormal PE/Chem/CBC/UA Results: Chem screen WNL

SPECIES

Canine

RADIOGRAPHIC STUDY OF THE ABDOMEN

One lateral view of the abdomen.

BREED

Pomeranian X

RADIOGRAPHIC FINDINGS

The stomach contains a small amount of gas admixed with heterogeneous soft tissue opaque fluid and ingesta material.

The distal duodenum is air-filled and normal.

SEX

Neutered Male

The small intestines are loosely coiled, mildly distended in diameter, contain moderate amount of gas and homogeneous soft tissue fluid material.

No evidence of gastrointestinal mechanical obstruction or radiopaque foreign material.

AGE

16 Years

The descending colon is empty, with minimal gas and homogeneous fluid retention.

The liver and spleen head are normal in size, shape, and contour.

The renal silhouettes are normal in size and shape, and contour. A tiny mineral opaque structure is seen superimposing the left renal parenchyma.

INTERPRETED BY

Tilde Rodrigues Froes,
 DMV, MSc., Dr. Med
 Vet., Dipl. CBraRVet

The urinary bladder is empty.

The prostate is not identified, normal.

The abdominal serosal detail is normal.

HOSPITAL NAME

New Bridge VP

Collimated Spine:

The C6-C7 and C7-T1 intervertebral spaces are collapsed, the L4-L5 is narrowed, and multifocal completely or incompletely bridged by spondylosis deformans.

REFERRING VET

Dr. Abina Glennon

The collimated thorax is normal.

RADIOGRAPHIC DIAGNOSIS
INVOICE

44569

- Mild abnormal intestinal luminal distention. The differential diagnosis includes a nonspecific nonobstructive gastroenteritis and colitis.
- Tiny mineralization focus in the left renal parenchyma, likely collecting system. The differential diagnosis includes summation artifact.
- C6-C7, C7-T1, and L4-L5 chronic disc disease, associated spondylosis deformans, with or without spinal or nerve root impingement.

DATE

8/10/23



PATIENT

Hunter Walcott

SPECIES

Canine

BREED

Pomeranian X

SEX

Neutered Male

AGE

16 Years

INTERPRETED BY

Tilde Rodrigues Froes, DMV, MSc., Dr. Med Vet., Dipl. CBraRVet

HOSPITAL NAME

New Bridge VP

REFERRING VET

Dr. Abina Glennon

INVOICE

44569

DATE

8/10/23

INTERPRETATION OF THE FINDINGS & FURTHER RECOMMENDATIONS

There is a mild generalized intestinal dilatation, the differential diagnosis includes an unspecific nonobstructive gastroenteritis (dietary, viral, inflammatory), colitis and functional ileus. A mild concurrent pancreatitis is not completely excluded. Recommend supportive care and repeat abdominal imaging, ultrasound or radiographs if patient fails to improve or worsens. An abdominal ultrasound may be useful to evaluate the gastrointestinal tract, including gastrointestinal wall layering and thickness.





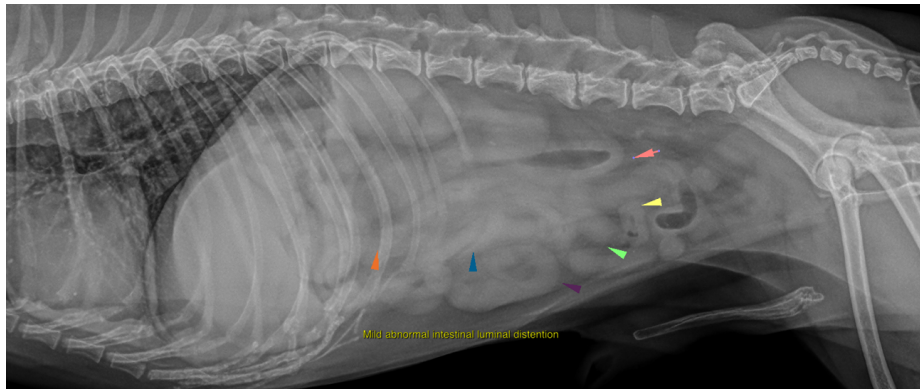

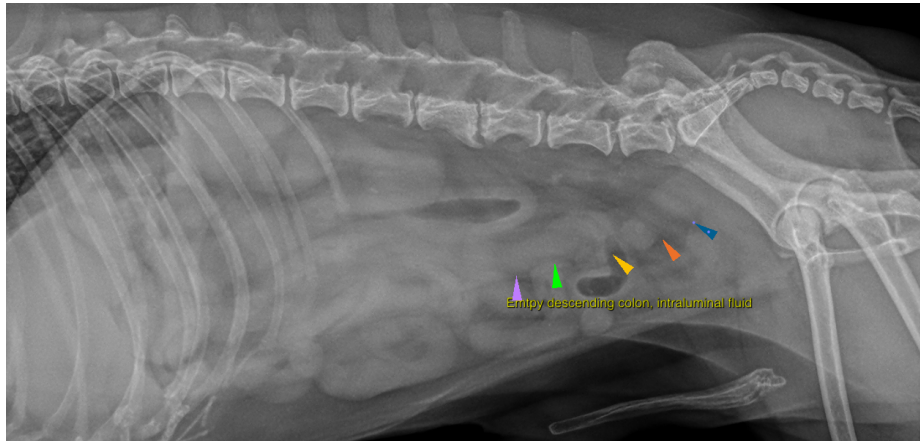

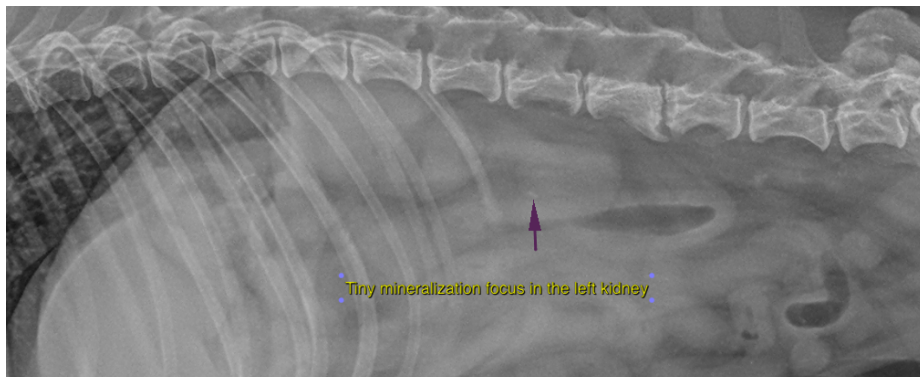

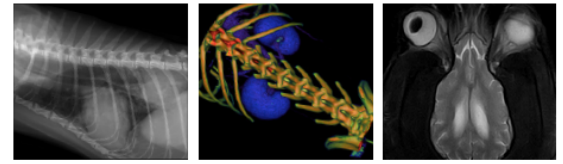

PATIENT

Hunter Walcott

The information and recommendations provided are based on the images presented by the referring veterinarian. No evaluation can be communicated regarding pathology that was not visible in the image/video clips provided.

SPECIES

Canine

Thank you for this referral. If the clinical or image interpretation does not parallel your findings or if I can be of any further assistance please contact me.

BREED

Pomeranian X

Tilde Rodrigues Froes, DMV, MSc., Dr. Med.Vet., Dipl.CBraRVet
info@sonopath.com

SEX

Neutered Male

AGE

16 Years

INTERPRETED BY

Tilde Rodrigues Froes,
DMV, MSc., Dr. Med
Vet., Dipl. CBraRVet

HOSPITAL NAME

New Bridge VP

REFERRING VET

Dr. Abina Glennon

INVOICE

44569

DATE

8/10/23