



## PATIENT

Lluvia Medina

## SPECIES

Feline

## BREED

DSH

## SEX

Female Spayed

## AGE

2Y

## WEIGHT

10lbs

## INTERPRETED BY

Tilde Rodrigues Froes,  
DMV, MSc., Dr. Med  
Vet., Dipl. CBraRVet

## IMAGING PERFORMED BY

Amarilys Cala

## HOSPITAL NAME

Miami Springs Animal  
Hospital

## REFERRING VET

Dr. Peter Krolkowski

## INVOICE

73594

## DATE

2-3-26

## PRESENTING CLINICAL SIGNS

History:

- Lluvia is presenting neurologic issues, including rapid eye movement and instability in eye position.
- The patient has experienced convulsions and seizures, with two episodes occurring one month ago and another three days prior to the clinic visit.
- Lluvia has a good appetite, though it is not as strong as usual. She continues to urinate and defecate normally.

Abnormal PE/Chem/CBC/UA Results:    GLU / GGT / TBIL / Na / WBC / LYM / EOS --- HIGH

## COMPUTED TOMOGRAPHIC STUDY OF THE HEAD

A pre- and post-contrast CT study of the head are provided for review totaling 2 series. One pre-contrast series of the head bone algorithm. One post-contrast series of the head, soft tissue algorithm.

## COMPUTED TOMOGRAPHIC FINDINGS

The brain parenchyma demonstrates normal attenuation with no evidence of intracranial mass effect or abnormal contrast enhancement.

There is no evidence of falx cerebri deviation or ventriculomegaly.

The calvarium and facial bones are intact and within normal limits.

The globes and retrobulbar spaces are unremarkable.

The cribriform plate is intact.

The nasal cavities and turbinates are within normal limits.

The oropharynx, nasopharynx, and soft palate are unremarkable.

The frontal sinuses are within normal limits.

The tympanic bullae and external auditory canals are unremarkable.

The Triadan 309 and 401 are absent.

The temporomandibular joints are bilaterally congruent.

The medial retropharyngeal and mandibular lymph nodes are within normal limits.

The mandibular, zygomatic, and parotid salivary glands are unremarkable.

## COMPUTED TOMOGRAPHIC DIAGNOSIS

- No tomographic abnormalities identified within the head.
- No evidence of intracranial mass, hydrocephalus, or structural abnormalities detectable by CT.
- Triadan 309 and 401 are absent.



## PATIENT

Lluvia Medina

## SPECIES

Feline

## BREED

DSH

## SEX

Female Spayed

## AGE

2Y

## WEIGHT

10lbs

## INTERPRETED BY

Tilde Rodrigues Froes,  
DMV, MSc., Dr. Med  
Vet., Dipl. CBraRVet

## IMAGING PERFORMED BY

Amarilys Cala

## HOSPITAL NAME

Miami Springs Animal  
Hospital

## REFERRING VET

Dr. Peter Krolkowski

## INVOICE

73594

## DATE

2-3-26

## INTERPRETATION OF THE FINDINGS & FURTHER RECOMMENDATIONS

The computed tomographic examination of the head is unremarkable, with no identifiable intracranial or extracranial abnormalities that could explain the reported neurologic signs. It should be noted that computed tomography has limited sensitivity for detecting intracranial inflammatory, infectious, epileptogenic, metabolic, or degenerative diseases, particularly those affecting the brain parenchyma without mass effect.

Given the patient's history of seizures and abnormal ocular movements, magnetic resonance imaging (MRI) of the brain is suggested for further evaluation. Additional considerations include cerebrospinal fluid (CSF) analysis.





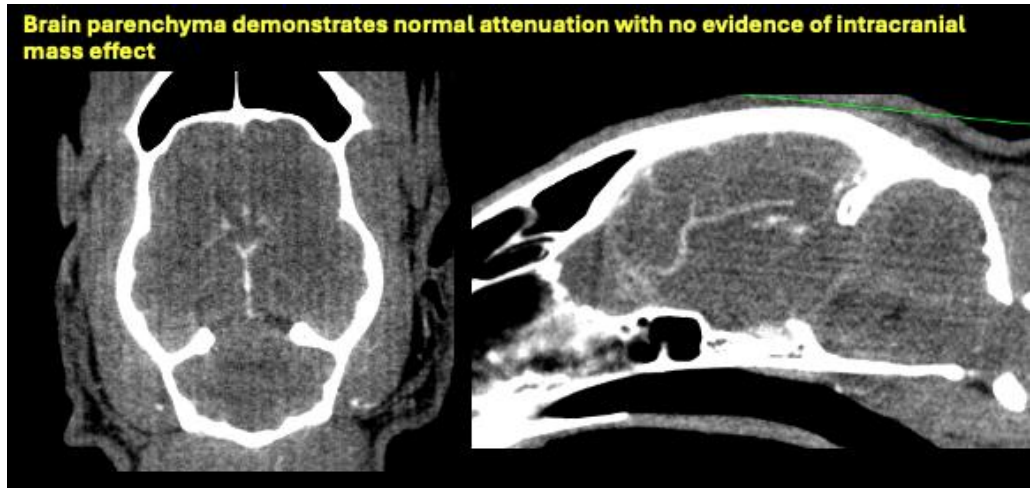

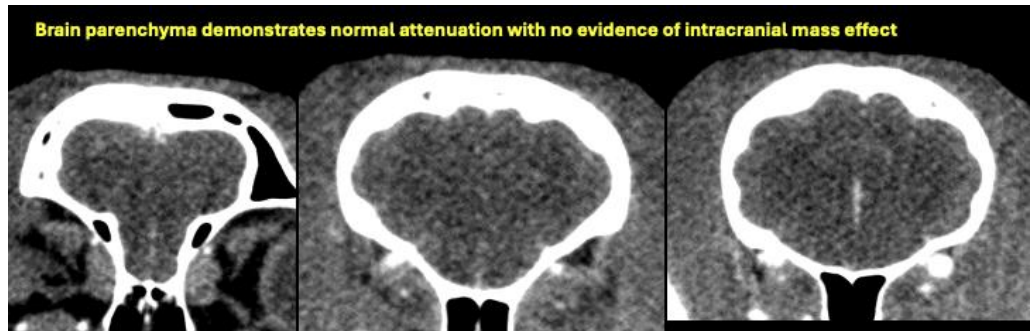

## PATIENT

Lluvia Medina

## SPECIES

Feline

## BREED

DSH

## SEX

Female Spayed

## AGE

2Y

## WEIGHT

10lbs

## INTERPRETED BY

Tilde Rodrigues Froes,  
DMV, MSc., Dr. Med  
Vet., Dipl. CBraRVet

## IMAGING PERFORMED BY

Amarilys Cala

## HOSPITAL NAME

Miami Springs Animal  
Hospital

## REFERRING VET

Dr. Peter Krolkowski

## INVOICE

73594

## DATE

2-3-26



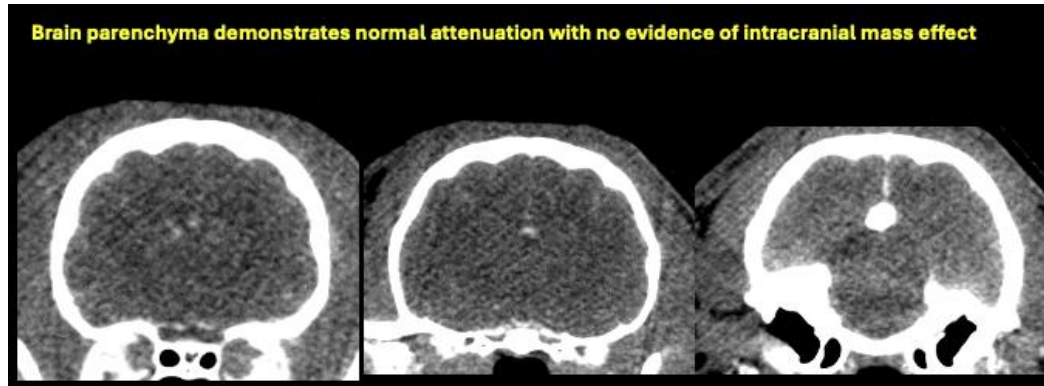

The information and recommendations provided are based on the images presented by the referring veterinarian. No evaluation can be communicated regarding pathology that was not visible in the image/video clips provided.

Thank you for this referral. If the clinical or image interpretation does not parallel your findings or if I can be of any further assistance, please contact me.

Tilde Rodrigues Froes, DMV, MSc., Dr. Med.Vet., Dipl.CBraRVet  
[info@sonopath.com](mailto:info@sonopath.com)