
PATIENT PRESENTING CLINICAL SIGNS

Thor Nuttall History: Presented for coughing for 2 weeks. Today not E/D. Lethargic. Temp 103.7 DVM: LUNGS HAVE REFERRED UPPER AIRWAY SOUNDS. HOARSE COUGH ELICITED. SIGNIFICANT MUCOID LIGHT YELLOW NASAL DISCHARGE. NO OCULAR DISCHARGE. WET MUCUS SOUNDS IN THE TRACHEA.

SPECIES

Canine

RADIOGRAPHIC STUDY OF THE THORAX
BREED

A complete set of radiographs of the thorax is provided for review.

Labrador Retriever

RADIOGRAPHIC FINDINGS

Multifocal mild spondylosis formation is seen along the cranial thoracic spine.

SEX

The extrathoracic soft tissues present homogeneous without abnormalities.

Neutered Male

The heart is of normal size and shape, there is no evidence of cardiac chamber or vascular enlargement. The pulmonary vasculature is within normal limits.

AGE

7 Years 6 Months

The cranial mediastinum presents the expected soft tissue opacity. The mediastinal width is less than twice the width of the vertebral column at the same level.

The trachea is normal in diameter and presents the anticipated course. The luminal outline of the trachea is smooth.

INTERPRETED BY

Sebastian Schaub,
 DVM Dr. med. vet.
 DipECVDI

The left cranial lung lobe – most accentuated the caudal compartment – presents a moderately reduced volume with a midline shift of the heart to the left. The ventral dependent aspects of the lung parenchyma bilaterally present ill-defined patchy regions of significant ground glass opacification to soft tissue opacification with air-bronchograms. The remainder of the lung parenchyma present a generalized moderate unstructured reticular lung pattern.

HOSPITAL NAME

Elizabeth AH

The diaphragm is well delineated with even surface and the expected mild cranial bulging of the diaphragmatic cupola.

RADIOGRAPHIC DIAGNOSIS
REFERRING VET

Sareena Enloe, DVM

- Ventrally distributed alveolar lung pattern and generalized moderate interstitial pattern of the lung
- Dystelectasis left cranial lung lobe
- Spondylosis deformans

INVOICE

12999

DATE

9/8/21

INTERPRETATION OF THE FINDINGS & FURTHER RECOMMENDATIONS

The radiographic study is consistent with active pneumonia and underlying primary bacterial infection or primary viral with bacterial superinfection is considered most likely here.



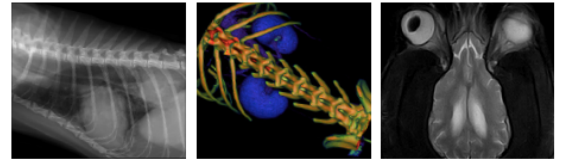

PATIENT

Thor Nuttall

SPECIES

Canine

BREED

Labrador Retriever

SEX

Neutered Male

AGE

7 Years 6 Months

INTERPRETED BY

Sebastian Schaub,
DVM Dr. med. vet.
DipECVDI

HOSPITAL NAME

Elizabeth AH

REFERRING VET

Sareena Enloe, DVM

INVOICE

12999

DATE

9/8/21



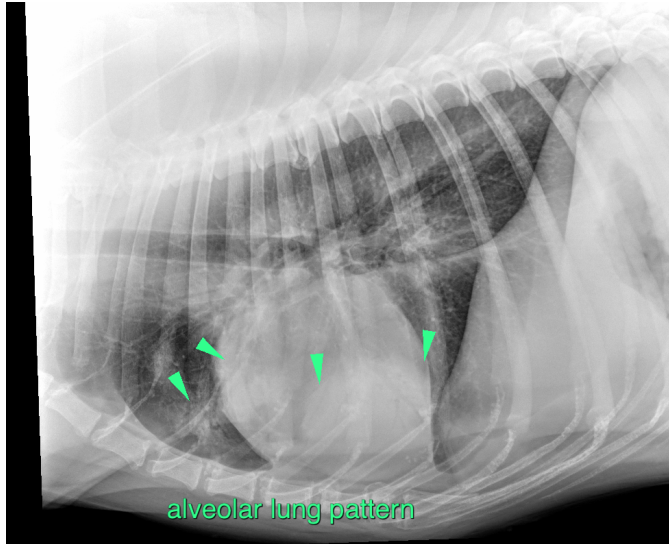

The information and recommendations provided are based on the images presented by the referring veterinarian. No evaluation can be communicated regarding pathology that was not visible in the image/video clips provided.

Thank you for this referral. If the clinical or image interpretation does not parallel your findings or if I can be of any further assistance please contact me.

Sebastian Schaub, Sebastian Schaub, DVM, Dr. med. vet. DipECVDI
sebast.schaub@gmail.com