



PATIENT PRESENTING CLINICAL SIGNS

Enzo Dicristina History: Lethargy, reluctant to jump, poor energy for age. Bloodwork, including Lyme, negative. Pain in lumbar and neck noted

SPECIES RADIOGRAPHIC STUDY OF THE CERVICAL & LUMBAR SPINE

Canine Radiographs of the cervical and lumbar spine in two orthogonal imaging planes are provided for review.

BREED RADIOGRAPHIC FINDINGS

Retriever Mix The vertebral endplates C2/C3 present mild spondylosis formation. The remainder of the osseous and soft tissue structures of the cervical spine are within normal limits.

SEX The intervertebral disc space L5/L6 is mildly narrowed.

Neutered Male The vertebral endplates of the lumbosacral junction present mild spondylosis formation.

AGE RADIOGRAPHIC DIAGNOSIS

- 3 Years 11 Months
- Possible discopathy L5/L6
 - Mild spondylosis deformans C2/C3 and L7/S1

INTERPRETATION OF THE FINDINGS & FURTHER RECOMMENDATIONS

INTERPRETED BY Sebastian Schaub, DVM Dr. med. vet. DipECVDI
 The discopathy L5/L6 might or might not be associated with compressive myelopathy that can be a source for pain. No additional clinically relevant pathologies of the cervical & lumbar spine are appreciated.

HOSPITAL NAME Check the stifle joints as they present signs of degenerative joint disease and joint effusion.

Blairstown AH

REFERRING VET

Dr. Clegg

INVOICE

17534

DATE

9/30/22



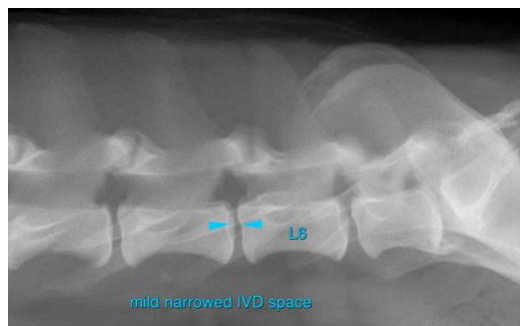

The information and recommendations provided are based on the images presented by the referring veterinarian/sonographer. No evaluation can be communicated regarding pathology that was not visible in the image/video clips provided.



PATIENT

Enzo Dicristina

Thank you for this referral. If the clinical or image interpretation does not parallel your findings or if I can be of any further assistance please contact me.

SPECIES

Canine

Sebastian Schaub, Sebastian Schaub, DVM, Dr. med. vet. DipECVDI
sebast.schaub@gmail.com

BREED

Retriever Mix

SEX

Neutered Male

AGE

3 Years 11 Months

INTERPRETED BY

Sebastian Schaub,
DVM Dr. med. vet.
DipECVDI

HOSPITAL NAME

Blairstown AH

REFERRING VET

Dr. Clegg

INVOICE

17534

DATE

9/30/22