



PATIENT PRESENTING CLINICAL SIGNS

Max Alves History: Licking right front paw, swollen 4th digit

Abnormal PE/Chem/CBC/UA Results: owner declined bloodwork and additional radiographs today.

SPECIES

Canine

RADIOGRAPHIC STUDY OF THE FRONT PAWS

Radiographs of the right front paw in a dorsopalmar and mediolateral projection and the left front paw in a dorsopalmar view are provided for review.

BREED

Schnauzer Mix

RADIOGRAPHIC FINDINGS

The distal segment of the fourth digit presents a moderate circumferential soft tissue swelling.

SEX

Neutered Male

Extensive lysis of the distal two thirds of the distal phalanx of the fourth digit is seen with a gas opacity within the respective nail.

No additional abnormalities are appreciated.

AGE

15 Years

RADIOGRAPHIC DIAGNOSIS

- Monostotic aggressive osteolytic lesions distal phalanx fourth digit right front paw with associated soft tissue swelling

INTERPRETED BY

Sebastian Schaub,
DVM Dr. med. vet.
DipECVDI

INTERPRETATION OF THE FINDINGS & FURTHER RECOMMENDATIONS

Potentials include either severe onychitis or neoplastic transformation (e.g. squamous cell carcinoma, melanoma) of the fourth digit of the right front limb. Amputation of the respective digit is the therapy of choice.

HOSPITAL NAME

Sunset AH

REFERRING VET

Dr. Christina Polit

INVOICE

13343

DATE

9/28/21



PATIENT

Max Alves

SPECIES

Canine

BREED

Schnauzer Mix

SEX

Neutered Male



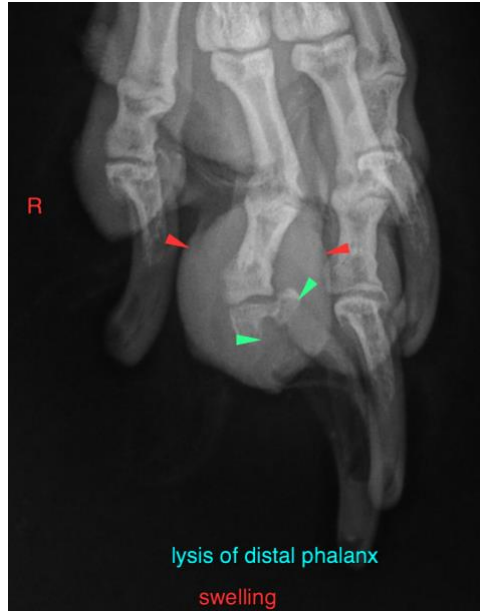

AGE

15 Years

The information and recommendations provided are based on the images presented by the referring veterinarian. No evaluation can be communicated regarding pathology that was not visible in the image/video clips provided.

INTERPRETED BY

Sebastian Schaub,
DVM Dr. med. vet.
DipECVDI

Thank you for this referral. If the clinical or image interpretation does not parallel your findings or if I can be of any further assistance please contact me.

Sebastian Schaub, Sebastian Schaub, DVM, Dr. med. vet. DipECVDI
sebast.schaub@gmail.com

HOSPITAL NAME

Sunset AH

REFERRING VET

Dr. Christina Polit

INVOICE

13343

DATE

9/28/21