



PATIENT PRESENTING CLINICAL SIGNS

Sabah Gonzalez History: Chronic Intermittent Pseudomonas ear infections, Increasing "snoring" Per Family
Abnormal PE/Chem/CBC/UA Results: Super Chemistry, CBC, T4 all WNL

SPECIES RADIOGRAPHIC STUDY OF THE SKULL

Feline Radiographs of the skull – including a laterolaterale and open mouth projection of the nasal cavity – are provided for review.

BREED RADIOGRAPHIC FINDINGS

DSH The osseous structures of the skull are within normal limits. The nasal cavity is aerated and presents the expected striation caused by the conchal and turbinate structures.

SEX The nasopharynx is aerated.

Spayed Female The external ear canals contain gas and can be appreciated up to the level of the tympanic bulla respectively.

AGE No abnormalities of the soft tissue structures are appreciated.

12 Years RADIOGRAPHIC DIAGNOSIS

- Normal skull

INTERPRETED BY

Sebastian Schaub,
DVM Dr. med. vet.
DipECVDI

INTERPRETATION OF THE FINDINGS & FURTHER RECOMMENDATIONS

The radiographic study of the skull presents no abnormalities, no nasopharyngeal polyp is appreciated as potential source for the increased snoring. If there is strong clinical suspicion for upper airway obstruction, a CT study of the skull can be used as an advanced imaging modality.

HOSPITAL NAME

Summit Dog & Cat H

REFERRING VET

Dr. Traci M. Vogler

INVOICE

13270

DATE

9/23/21



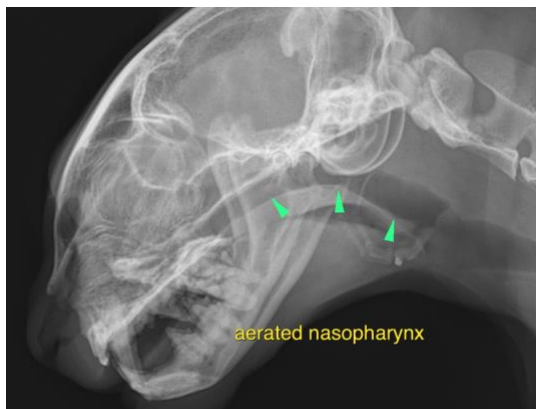

The information and recommendations provided are based on the images presented by the referring veterinarian. No evaluation can be communicated regarding pathology that was not visible in the image/video clips provided.



PATIENT

Sabah Gonzalez

Thank you for this referral. If the clinical or image interpretation does not parallel your findings or if I can be of any further assistance please contact me.

SPECIES

Feline

Sebastian Schaub, Sebastian Schaub, DVM, Dr. med. vet. DipECVDI
sebast.schaub@gmail.com

BREED

DSH

SEX

Spayed Female

AGE

12 Years

INTERPRETED BY

Sebastian Schaub,
DVM Dr. med. vet.
DipECVDI

HOSPITAL NAME

Summit Dog & Cat H

REFERRING VET

Dr. Traci M. Vogler

INVOICE

13270

DATE

9/23/21