



PATIENT

Soleil Gakov

PRESENTING CLINICAL SIGNS

Soleil is a 2 year old female spayed Golden Doodle that was presented for right hind leg lameness. On the exam she was painful on palpation of right hind 3rd digit. The right hind 3rd digit was also inflamed.

SPECIES

Canine

RADIOGRAPHIC STUDY OF THE RIGHT TARSAL JOINT/HIND PAW

Multiple radiographs of the right tarsal joint/hind paw are provided for review.

BREED

Golden Doodle

RADIOGRAPHIC FINDINGS

The osseous and surrounding soft tissue structures of the right tarsal joint are within normal limits.

The fourth digit of the right hind paw presents with a circumferential homogeneous soft tissue swelling, no abnormalities of the osseous structures of the affected phalanx are appreciated.

SEX

Spayed Female

No additional abnormalities of the osseous and surrounding soft tissue structures of the right hind paw are appreciated.

AGE

2 Years

RADIOGRAPHIC DIAGNOSIS

- Soft tissue swelling fourth digit right hind paw

INTERPRETED BY

Sebastian Schaub, DVM
Dr. med. vet. DipECVDI

INTERPRETATION OF THE FINDINGS & FURTHER RECOMMENDATIONS

The soft tissue swelling of the fourth digit of the right hind paw is not specific, an inflammatory (e.g. migrating foreign body, onychitis) or traumatic origin are considered most likely. There is no evidence of fracture or luxation.

HOSPITAL NAME

Beaches-Fallingbrook
Veterinary Clinic

REFERRING VET

Dr Matt Haghighat

INVOICE

54206

DATE

9-21-22



PATIENT

Soleil Gakov

SPECIES

Canine

BREED

Golden Doodle

SEX

Spayed Female

AGE

2 Years

INTERPRETED BY

Sebastian Schaub, DVM
Dr. med. vet. DipECVDI

HOSPITAL NAME

Beaches-Fallingbrook
Veterinary Clinic

REFERRING VET

Dr Matt Haghighat

INVOICE

54206

DATE

9-21-22





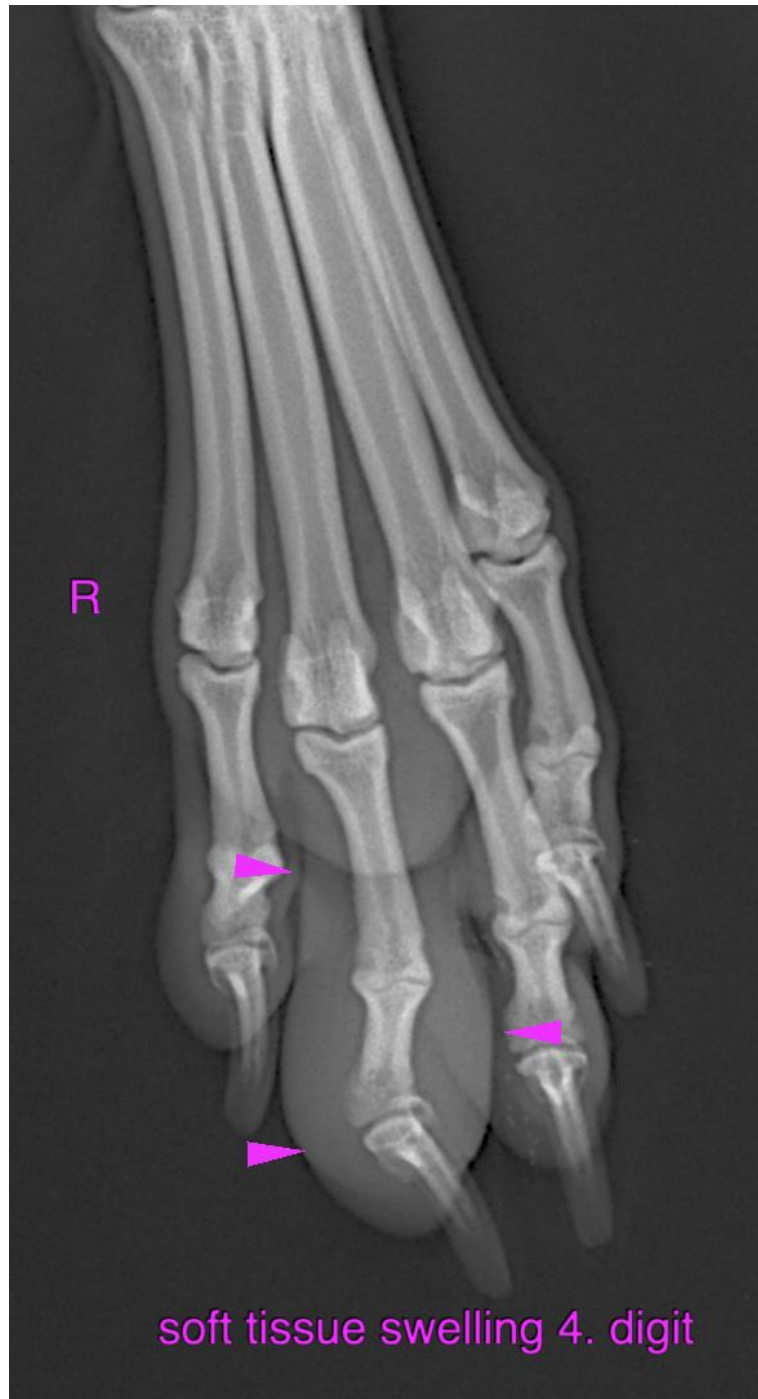

PATIENT

Soleil Gakov

SPECIES

Canine

BREED

Golden Doodle

SEX

Spayed Female

AGE

2 Years

INTERPRETED BY

Sebastian Schaub, DVM
Dr. med. vet. DipECVDI

HOSPITAL NAME

Beaches-Fallingbrook
Veterinary Clinic

REFERRING VET

Dr Matt Haghight

INVOICE

54206

DATE

9-21-22

The information and recommendations provided are based on the images presented by the referring veterinarian/sonographer. No evaluation can be communicated regarding pathology that was not visible in the image/video clips provided.

Thank you for this referral. If the clinical or image interpretation does not parallel your findings or if I can be of any further assistance please contact me.

Sebastian Schaub, Sebastian Schaub, DVM, Dr. med. vet. DipECVDI
sebast.schaub@gmail.com