SonoPath Teleradiology

EDUCATIONAL TELECONSULTATION SERVICES™

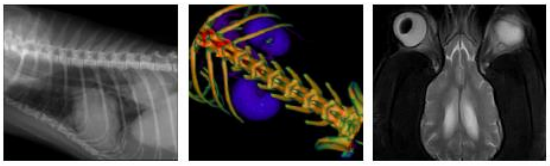

SonoPath.com
1-800-838-4268 info@sonopath.com

PATIENT

Nomial Tsang

SPECIES

Canine

BREED

Golden Retriever Mix

SEX

Male Neutered

AGE

5 Years, 11 Months

INTERPRETED BY

Sebastian Schaub, DVM
Dr. med. vet. DipECVDI

HOSPITAL NAME

Northvale Veterinary Clinic

REFERRING VET

Dr. Stefanie Simon

INVOICE

54182

DATE

9-20-22

PRESENTING CLINICAL SIGNS

Intermittent lameness on both HLs but otherwise walking and running fine.
Abnormal PE/Chem/CBC/UA Results: SDMA 15, BUN 31, creat 1.2 USG 1.063, all else WNL.

RADIOGRAPHIC STUDY OF THE PELVIS

Radiographs of the pelvis in two orthogonal imaging planes are provided for review.

RADIOGRAPHIC FINDINGS

The vertebral endplates of the lumbosacral junction present mild spondylosis formation.

The periarticular bones of both coxofemoral joints present moderate osteophyte new bone formation, R>L. The joint space of both coxofemoral joints is incongruent and diverging medially.

RADIOGRAPHIC DIAGNOSIS

- Bilateral degenerative osteoarthrosis coxofemoral joints bilaterally
- Spondylosis deformans L7/S1

INTERPRETATION OF THE FINDINGS & FURTHER RECOMMENDATIONS

The degenerative joint disease of the coxofemoral joints is considered as a sequela to bilateral hip dysplasia and can be a possible explanation for the presenting clinical signs.

SonoPath Teleradiology

EDUCATIONAL TELECONSULTATION SERVICES™

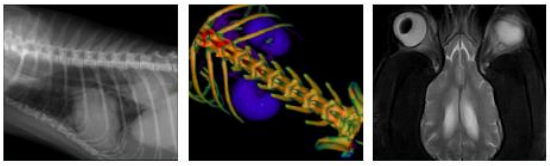

SonoPath.com
1-800-838-4268 info@sonopath.com

PATIENT

Nomial Tsang

SPECIES

Canine

BREED

Golden Retriever Mix

SEX

Male Neutered

AGE

5 Years, 11 Months

INTERPRETED BY

Sebastian Schaub, DVM
Dr. med. vet. DipECVDI

HOSPITAL NAME

Northvale Veterinary Clinic

REFERRING VET

Dr. Stefanie Simon

INVOICE

54182

DATE

9-20-22

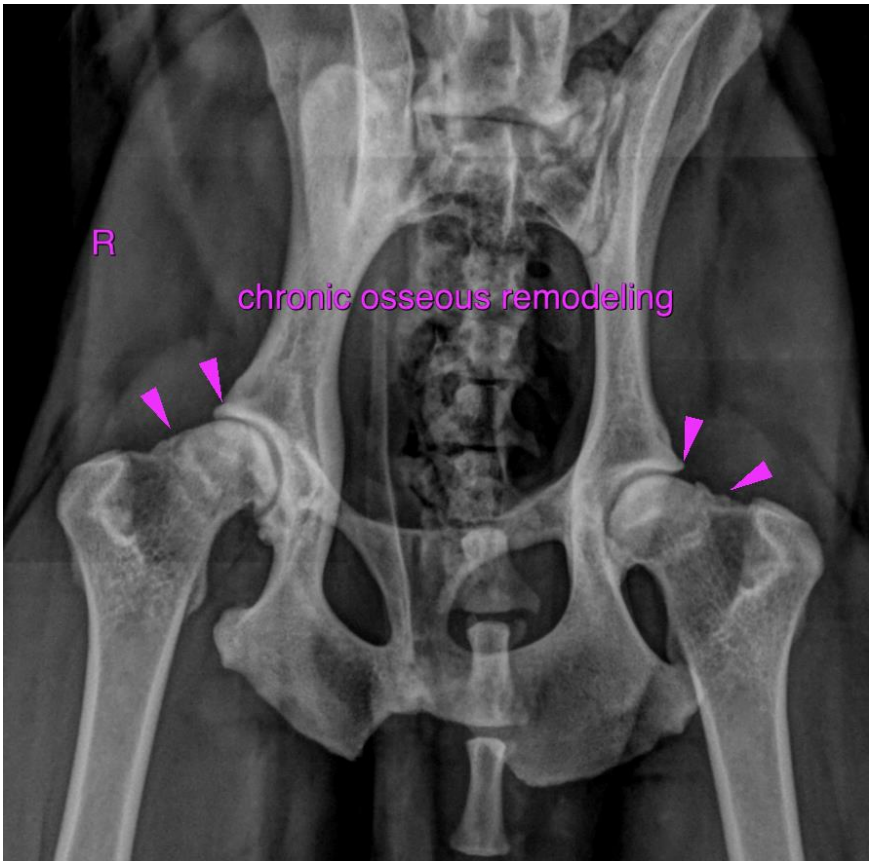

The information and recommendations provided are based on the images presented by the referring veterinarian/sonographer. No evaluation can be communicated regarding pathology that was not visible in the image/video clips provided.

Thank you for this referral. If the clinical or image interpretation does not parallel your findings or if I can be of any further assistance please contact me.

Sebastian Schaub, Sebastian Schaub, DVM, Dr. med. vet. DipECVDI
sebast.schaub@gmail.com