



PATIENT PRESENTING CLINICAL SIGNS

Tom Mittens Song History: Owner concerned about clicking noise at joints when walking and jumping
Abnormal PE/Chem/CBC/UA Results:

SPECIES RADIOGRAPHIC STUDY OF THE PELVIS AND STIFLE JOINTS

Feline A complete set of radiographs of the pelvis and stifle joints is provided for review.

RADIOGRAPHIC FINDINGS

BREED

Scottish Fold

The osseous and surrounding soft tissue structures of the pelvis – including the coxofemoral joints – are within normal limits.

Both stifle joints present with smooth osseous margins and normal expansion of the infrapatellar fat-pad, unremarkable.

SEX

Neutered Male

The pictured most proximal aspect of the right tarsal joint presents evidence of mild degenerative osteoarthritis.

AGE

3 Years

RADIOGRAPHIC DIAGNOSIS

- Normal pelvis and coxofemoral joints
- Normal stifle joints
- Degenerative osteoarthritis tarsal joints

INTERPRETED BY

Sebastian Schaub,
DVM Dr. med. vet.
DipECVDI

INTERPRETATION OF THE FINDINGS & FURTHER RECOMMENDATIONS

No abnormality is noted, explaining the described clicking noise. Check if the clicking noise can be elicited on manipulation of the stifle joints suggestive for meniscal pathology.

HOSPITAL NAME

The Collegeway AH

As there are no signs of lameness, the clinical relevance of the degenerative changes of the tarsal joints is questionable.

REFERRING VET

Dr. Ehab Hanna

INVOICE

13166

DATE

9/18/21





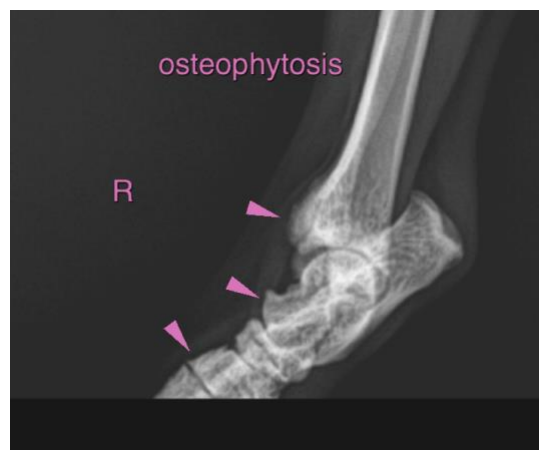

PATIENT

The information and recommendations provided are based on the images presented by the referring veterinarian. No evaluation can be communicated regarding pathology that was not visible in the image/video clips provided.

Tom Mittens Song

SPECIES

Thank you for this referral. If the clinical or image interpretation does not parallel your findings or if I can be of any further assistance please contact me.

Feline

Sebastian Schaub, Sebastian Schaub, DVM, Dr. med. vet. DipECVDI
sebast.schaub@gmail.com

BREED

Scottish Fold

SEX

Neutered Male

AGE

3 Years

INTERPRETED BY

Sebastian Schaub,
DVM Dr. med. vet.
DipECVDI

HOSPITAL NAME

The Collegeway AH

REFERRING VET

Dr. Ehab Hanna

INVOICE

13166

DATE

9/18/21