



PATIENT PRESENTING CLINICAL SIGNS

Princess Mendez History: Lethargic
Abnormal PE/Chem/CBC/UA Results: Diag- ALT 751, TBIL 1.6, BUN 166, CRE 5.9, Phos 8.8 FPL- Normal T4- 1.61

SPECIES RADIOGRAPHIC STUDY OF THE THORAX AND ABDOMEN

Feline A complete set of radiographs of the thorax and abdomen is provided for review.

BREED RADIOGRAPHIC FINDINGS

DSH **Thorax**
The surrounding bony structures are within normal limits.

SEX The extrathoracic soft tissues present homogeneous without abnormalities.

Female The heart is of normal size and shape, there is no evidence of cardiac chamber or vascular enlargement. The pulmonary vasculature is within normal limits.

AGE The trachea is normal in diameter and presents the anticipated course. The luminal outline of the trachea is smooth.
16 Years Generalized mild thickening of the bronchial walls is seen.

INTERPRETED BY The lung parenchyma presents the expected architecture and opacity; the intrapulmonary vascular branching is seen up to the third order lung vessels.

Sebastian Schaub, DVM Dr. med. vet. DipECVDI The diaphragm is well delineated with even surface and the expected mild cranial bulging of the diaphragmatic cupola.

HOSPITAL NAME Abdomen

Animal Paradise H The surrounding bony structures are within normal limits.

The subcutaneous fat along the ventral abdominal wall presents a increased volume and mild to moderate soft tissue striation.

REFERRING VET The serosal detail is maintained throughout the peritoneal and retroperitoneal space.

Dr. Elshafie The hepatic volume is moderately increased and the ventral margins present mild convexity; the liver presents a uniform soft tissue opacity.

INVOICE 13124 The splenic head is in the anticipated position and within normal limits for size and opacity.

DATE 9/15/21 Both kidneys are seen and present with normal size, shape, delineation and opacity. The urinary bladder is in its anticipated position. No radiopaque calculi are noted throughout the upper and lower urinary tract.



PATIENT Princess Mendez
 The stomach is in its anticipated position and presents normal content. The small intestinal loops are of even diameter and non-dilated, a small amount of gas is seen within the small intestinal loops and considered within normal limits.

The colon is seen in the expected position and presents with appropriate content.

SPECIES **RADIOGRAPHIC DIAGNOSIS**

Feline

- Hepatomegaly with mild convexity of ventral margins
- Steatitis along ventral abdominal wall
- Mild bronchial pattern

BREED

DSH

INTERPRETATION OF THE FINDINGS & FURTHER RECOMMENDATIONS

SEX

Female

Potentials for the hepatomegaly include metabolic hepatic disease, hepatitis or neoplastic infiltration. The ventral convex bulging of the liver is increasing the odds for neoplastic transformation, the gallbladder protruding ventrally beyond the hepatic surface is a potential. Recommend a complete abdominal ultrasound examination for further workup.

AGE

16 Years

The focal steatitis can be caused by ventral sacking of subcutaneous infusion. Rule out inflammation (e.g. fat-necrosis, early stage of abscess formation) or less likely neoplastic transformation.

The mild bronchial pattern is suggestive for mild inflammatory bronchial disease – possible subclinical.

INTERPRETED BY

Sebastian Schaub,
 DVM Dr. med. vet.
 DipECVDI

HOSPITAL NAME

Animal Paradise H

REFERRING VET

Dr. Elshafie

INVOICE

13124

DATE

9/15/21





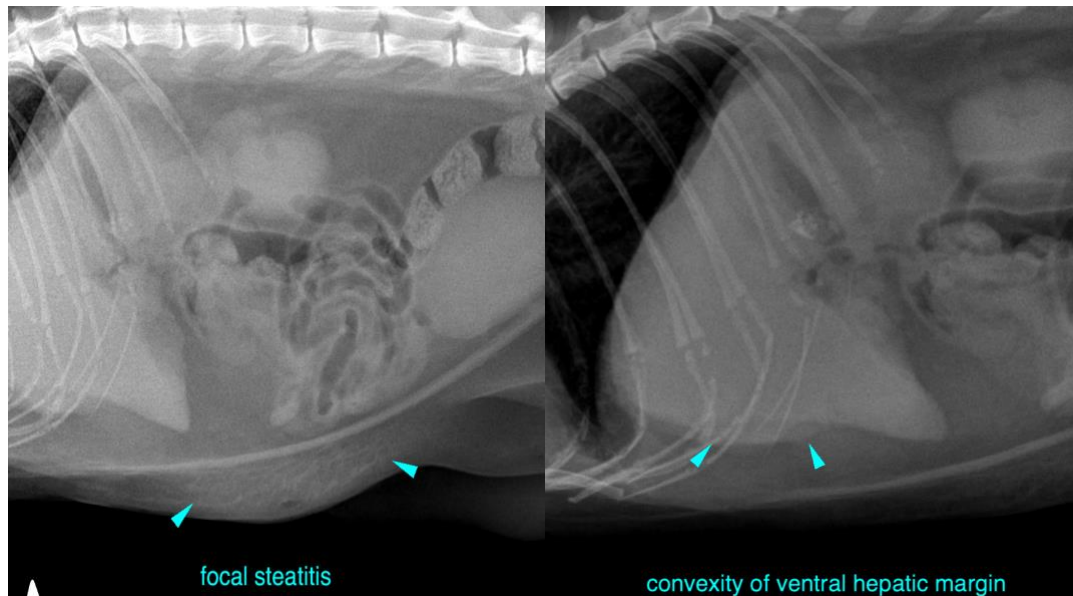

PATIENT

Princess Mendez

SPECIES

Feline

BREED

DSH

SEX

Female

AGE

16 Years



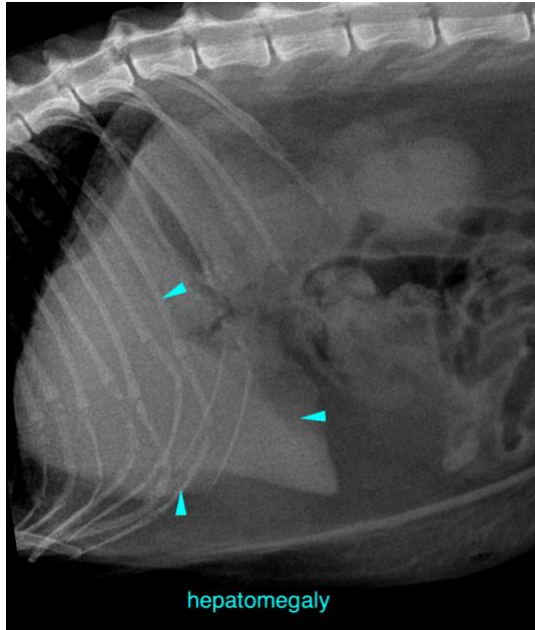

The information and recommendations provided are based on the images presented by the referring veterinarian. No evaluation can be communicated regarding pathology that was not visible in the image/video clips provided.

INTERPRETED BY

Sebastian Schaub,
DVM Dr. med. vet.
DipECVDI

Thank you for this referral. If the clinical or image interpretation does not parallel your findings or if I can be of any further assistance please contact me.

Sebastian Schaub, Sebastian Schaub, DVM, Dr. med. vet. DipECVDI
sebast.schaub@gmail.com

HOSPITAL NAME

Animal Paradise H

REFERRING VET

Dr. Elshafie

INVOICE

13124

DATE

9/15/21