

**PATIENT PRESENTING CLINICAL SIGNS**

Rosie Jonas History: Patient has a long history of neck pain. She is also Addisonian. Today presented for acute lameness on the right front leg. Long-term medications: Cytopoint, gabapentin, prednisone at physiologic dose, Proin ER, Glycoflex (glucosamine/chondroitin)

SPECIES

Canine Abnormal PE/Chem/CBC/UA Results: Exam today: non-weight bearing to toe-touching lameness on the right front leg. Could not elicit pain on long bone palpation or range of motion. There was some crepitus on flexion or extension of the carpus. PU/PD. Recent labs unremarkable. Having some urine accidents. Submitting urinalysis and urine culture.

BREED

Australian Shepherd

RADIOGRAPHIC STUDY OF THE RIGHT ELBOW AND CARPAL JOINT

A complete set of radiographs of the right elbow&carpal joint is provided for review.

SEX**RADIOGRAPHIC FINDINGS**

Spayed Female

A small osseous spur is seen at the right lateral humeral epicondyle.

AGE

The remainder of the osseous and soft tissue structures of the right front limb present no abnormalities.

12 Years 6 Months

RADIOGRAPHIC DIAGNOSIS

- Small exostosis right lateral humeral epicondyle

INTERPRETED BY

Sebastian Schaub,
DVM Dr. med. vet.
DipECVCI

INTERPRETATION OF THE FINDINGS & FURTHER RECOMMENDATIONS

The radiographic study of the right front limb presents without clinically relevant abnormalities. Contusion might be a potential here.

HOSPITAL NAME

Gentle Doctor AH

REFERRING VET

Dr. Taylor Morrison

INVOICE

13070

DATE

9/13/21



PATIENT

Rosie Jonas

SPECIES

Canine

BREED

Australian Shepherd

SEX

Spayed Female

AGE

12 Years 6 Months

INTERPRETED BY

Sebastian Schaub,
DVM Dr. med. vet.
DipECVDI

HOSPITAL NAME

Gentle Doctor AH

REFERRING VET

Dr. Taylor Morrison

INVOICE

13070

DATE

9/13/21



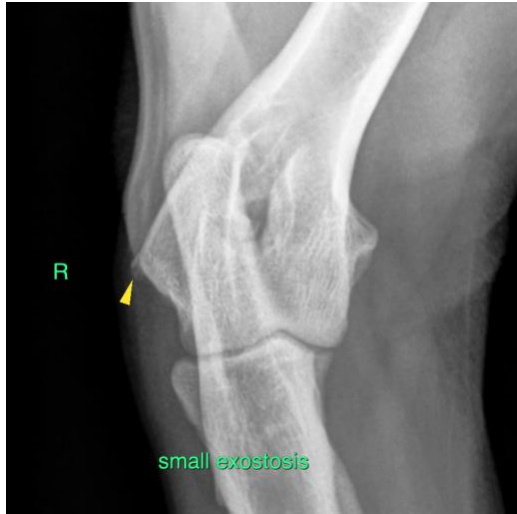

The information and recommendations provided are based on the images presented by the referring veterinarian. No evaluation can be communicated regarding pathology that was not visible in the image/video clips provided.

Thank you for this referral. If the clinical or image interpretation does not parallel your findings or if I can be of any further assistance please contact me.

Sebastian Schaub, Sebastian Schaub, DVM, Dr. med. vet. DipECVDI
sebast.schaub@gmail.com