



PATIENT

Lulu Griffin

PRESENTING CLINICAL SIGNS

Acute onset RF lameness started in January after playing ball. Intermittent. Worse after resting and at the end of the day.
Abnormal PE/Chem/CBC/UA Results: Discomfort on hyperextension of elbow

SPECIES

Canine

RADIOGRAPHIC STUDY OF THE SHOULDER AND ELBOW JOINTS

Radiographs of the shoulder and elbow joints are provide for review.

BREED

Portuguese Water
Dog

RADIOGRAPHIC FINDINGS

The shoulder joints presents smooth osseous margins, unremarkable.

The proximocranial margin of the right radial head presents a mild pointed margin. The tip of the contour of the medial coronoid process of the right elbow joint is ill defined in comparison to the left elbow joint.

SEX

FS

The left elbow joints presents without abnormalities.

AGE

5 Years

RADIOGRAPHIC DIAGNOSIS

- Suspect coronoid pathology right elbow joint
- Small osteophyte cranial aspect right radial head
- Normal shoulder joints

INTERPRETED BY

Sebastian Schaub, DVM
Dr. med. vet. DipECVDI

INTERPRETATION OF THE FINDINGS & FURTHER RECOMMENDATIONS

The ill-defined contour of the medial coronoid process of the right elbow joint is suggestive for coronoid disease. Recommend cross-sectional imaging for further workup.

HOSPITAL NAME

Ruidoso Animal Clinic

The shoulder joints and left elbow joint are within normal limits.

REFERRING VET

Amanda Favis

INVOICE

47362

DATE

9-10-21



PATIENT

Lulu Griffin

SPECIES

Canine

BREED

Portuguese Water
Dog

SEX

FS

AGE

5 Years

INTERPRETED BY

Sebastian Schaub, DVM
Dr. med. vet. DipECVDI

HOSPITAL NAME

Ruidoso Animal Clinic

REFERRING VET

Amanda Favis

INVOICE

47362

DATE

9-10-21





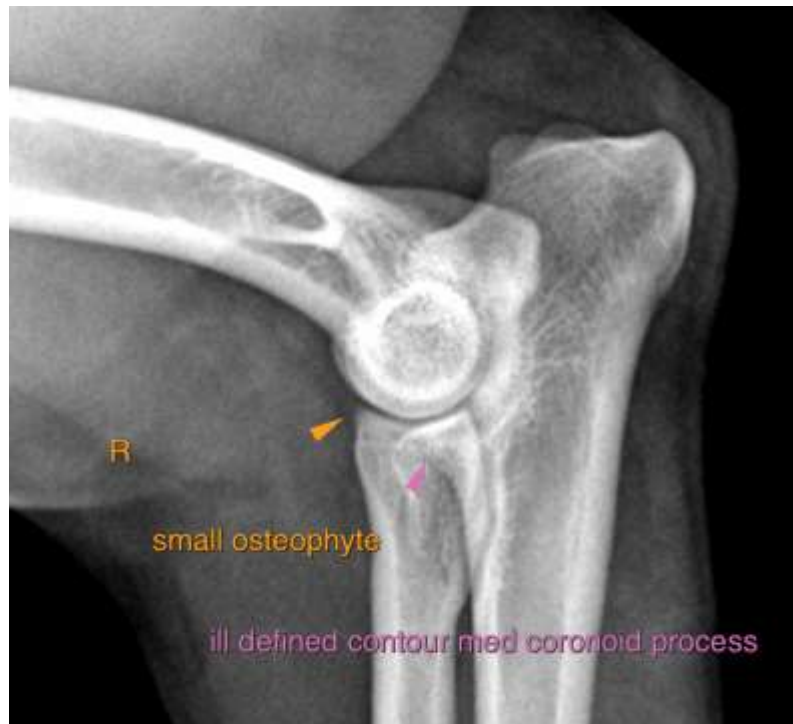

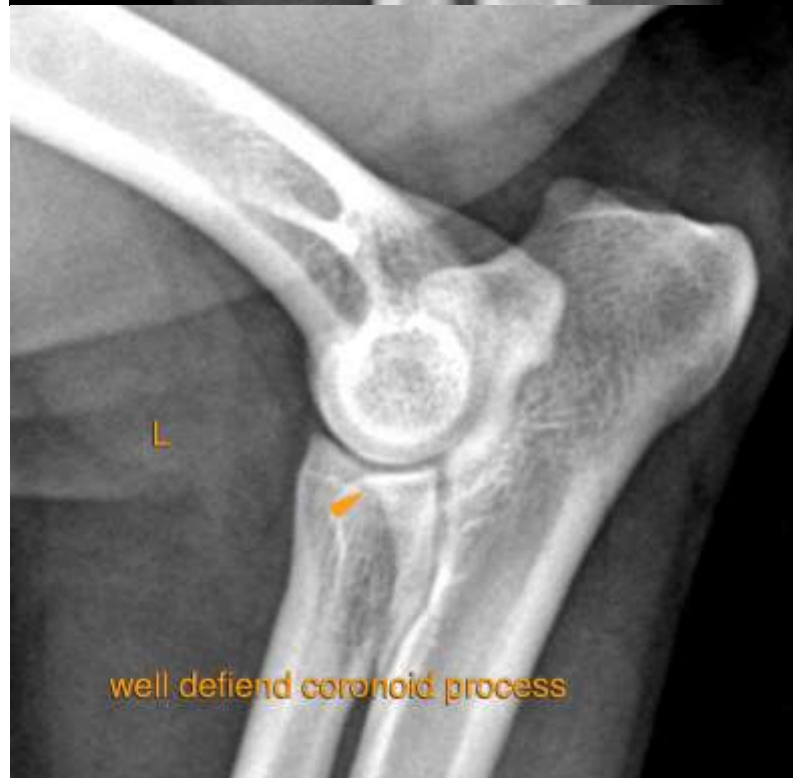

PATIENT

Lulu Griffin

SPECIES

Canine

The information and recommendations provided are based on the images presented by the referring veterinarian. No evaluation can be communicated regarding pathology that was not visible in the image/video clips provided.

BREED

Portuguese Water
Dog

Thank you for this referral. If the clinical or image interpretation does not parallel your findings or if I can be of any further assistance please contact me.

Sebastian Schaub, Sebastian Schaub, DVM, Dr. med. vet. DipECVDI
sebast.schaub@gmail.com

SEX

FS

AGE

5 Years

INTERPRETED BY

Sebastian Schaub, DVM
Dr. med. vet. DipECVDI

HOSPITAL NAME

Ruidoso Animal Clinic

REFERRING VET

Amanda Favis

INVOICE

47362

DATE

9-10-21