



PATIENT PRESENTING CLINICAL SIGNS

TURK BROADHEAD History: Hx of diet related DCM . Was on pimobendan for 1 1/2 years and has since resolved with normal fractional shortening. Recently has been quiet, anti-social, mild panting, some vomiting (vomits water)

SPECIES Abnormal PE/Chem/CBC/UA Results: Labs pending.

Canine RADIOGRAPHIC STUDY OF THE THORAX & ABDOMEN

A complete set of radiographs of the thorax and abdomen is provided for review.

BREED RADIOGRAPHIC FINDINGS

GSP Thorax:

SEX The surrounding bony structures are within normal limits.

Neutered Male The extrathoracic soft tissues present homogeneous without abnormalities.

AGE The vertebral heart score is stationary in comparison to the previous radiographic study with VHS = 11. There is no evidence of overt cardiac chamber or vascular enlargement. The pulmonary vasculature is within normal limits.

12 Years

The cranial mediastinum presents the expected soft tissue opacity. The mediastinal width is less than twice the width of the vertebral column at the same level.

INTERPRETED BY

Sebastian Schaub, DVM Dr. med. vet. DipECVDI The trachea is normal in diameter and presents the anticipated course. The luminal outline of the trachea is smooth.

The bronchial tree presents with thin walls and tapers uniformly towards the periphery as expected.

HOSPITAL NAME

Pinebrook AH The lung parenchyma presents the expected architecture and opacity; the intrapulmonary vascular branching is seen up to the third order lung vessels.

The diaphragm is well delineated with even surface. The left crus of the diaphragm is in a relative cranial position in comparison to the right side, stationary.

REFERRING VET

Dr. Britt Dubil **Abdomen:**

INVOICE The surrounding bony structures are within normal limits.

12491 No abnormalities of the extraabdominal soft tissues are noted. The abdominal wall is smooth and thin.

The serosal detail is maintained throughout the peritoneal and retroperitoneal space.

DATE

8/9/21



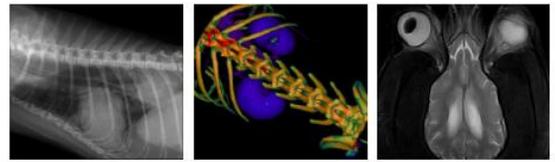

PATIENT

Turk Broadhead

The hepatic volume is mildly increased and the caudoventral margins are slightly rounded.

The splenic head is in the anticipated position and within normal limits for size and opacity. The splenic body and tail are considered normal for position, size, shape and opacity.

SPECIES

Canine

Both kidneys are seen and present with normal size, shape, delineation and opacity. The urinary bladder is in its anticipated position. No radiopaque calculi are noted throughout the upper and lower urinary tract.

BREED

GSP

The stomach is in its anticipated position and presents normal content.

The small intestinal loops are of even diameter and non-dilated, a small to moderate amount of gas is seen within the small intestinal loops.

SEX

Neutered Male

The colon is seen in the expected position and presents with appropriate content.

RADIOGRAPHIC DIAGNOSIS

- Mild hepatomegaly
- Stationary vertebral heart score
- Stationary mild asymmetry of the diaphragm

AGE

12 Years

INTERPRETATION OF THE FINDINGS & FURTHER RECOMMENDATIONS

INTERPRETED BY

Sebastian Schaub,
DVM Dr. med. vet.
DipECVDI

Potentials for the mild hepatomegaly include metabolic hepatic disease, hepatitis or less likely neoplastic infiltration. No additional clinically relevant abnormalities are appreciated. An abdominal ultrasound examination can be considered for further evaluation of the abdominal organs and rule out pathology not assessed by radiography.

HOSPITAL NAME

Pinebrook AH

REFERRING VET

Dr. Britt Dubil

INVOICE

12491

DATE

8/9/21



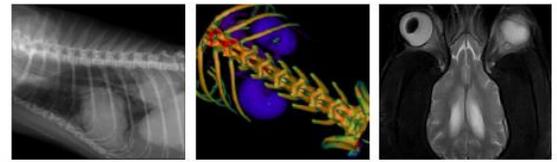

PATIENT

Turk Broadhead

SPECIES

Canine

BREED

GSP

SEX

Neutered Male

AGE

12 Years

INTERPRETED BY

Sebastian Schaub,
DVM Dr. med. vet.
DipECVDI

HOSPITAL NAME

Pinebrook AH

REFERRING VET

Dr. Britt Dubil

INVOICE

12491

DATE

8/9/21



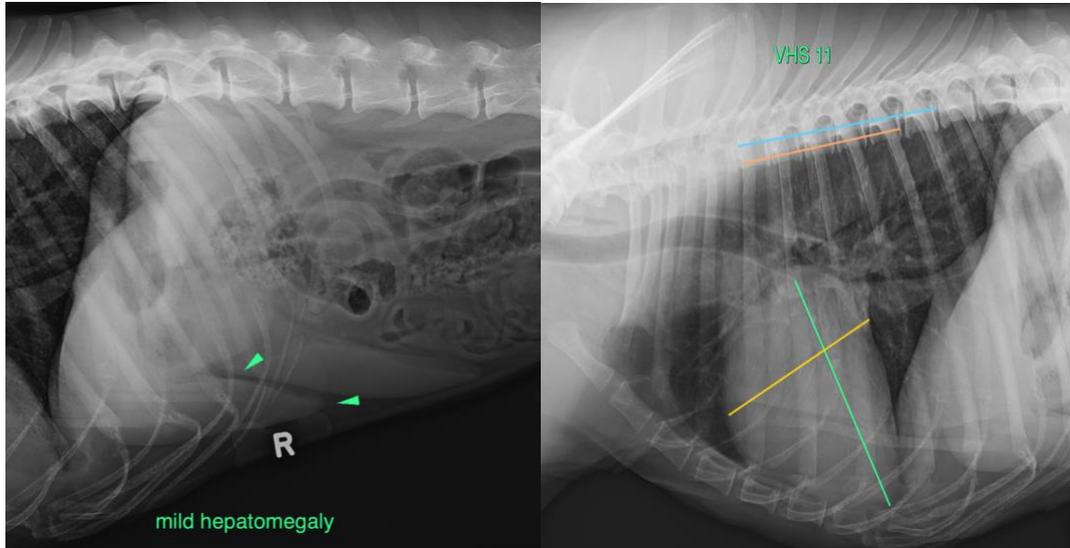

The information and recommendations provided are based on the images presented by the referring veterinarian. No evaluation can be communicated regarding pathology that was not visible in the image/video clips provided.

Thank you for this referral. If the clinical or image interpretation does not parallel your findings or if I can be of any further assistance please contact me.

Sebastian Schaub, Sebastian Schaub, DVM, Dr. med. vet. DipECVDI
sebast.schaub@gmail.com