



PATIENT PRESENTING CLINICAL SIGNS

Bosco Hrevnak History: p presents for v/d since wednesday. o states he switched p to a grain free diet right before v/d started. immediatly switched back to regular food but p continues to have v/d. o tried feeding chk & rice-not helping. o states p does eat chicken bones sometimes, not sure if p has gotten any recently. p vomited 5x this morning

SPECIES

Canine Abnormal PE/Chem/CBC/UA Results: Hydration: 5-7% dehydrated Mentation: QAR EENT: No nasal discharge; clear no discharge OU; clean no exudate AU; No cough on tracheal palpation. Oral Cavity: mild dental tartar present Lymph Nodes: Symmetrical, no changes in size, shape, consistency Skin:

BREED

Mixed

Good hair coat, no signs of ectoparasites. No lesions noted. CV/Respiratory: No murmur/arrhythmia or crackles/wheezing auscultated. Synchronous pulses, normal rate. Normal bronchovesicular sounds. Abd/GI: Soft non painful abdomen, no organomegaly, no abnormalities on abdominal palpation Uro/Perineum: N Musculoskeletal: Normal ambulation, no lameness noted. BCS 5/9 Neurological: Appropriate

SEX

Male

RADIOGRAPHIC STUDY OF THE ABDOMEN

Radiographs of the abdomen in three imaging planes are provided for review.

AGE

5 Years 8 Months

RADIOGRAPHIC FINDINGS

The surrounding bony structures are within normal limits.

INTERPRETED BY

Sebastian Schaub,
DVM Dr. med. vet.
DipECVDI

No abnormalities of the extraabdominal soft tissues are noted. The abdominal wall is smooth and thin.

The serosal fat in the caudal abdomen presents a mild soft tissue striation.

The liver is appropriate in position, size and presents uniform opacity.

HOSPITAL NAME

DPC Veterinary H

The splenic head is in the anticipated position and within normal limits for size and opacity. The splenic body and tail are considered normal for position, size, shape and opacity.

REFERRING VET

Dr. White

Both kidneys are seen and present with normal size, shape, delineation and opacity. The urinary bladder is in its anticipated position and mildly distended. No radiopaque calculi are noted throughout the upper and lower urinary tract.

The stomach is in its anticipated position and contains a mild amount of gas.

INVOICE

12481

The small intestinal loops are of even diameter and non-dilated, a small amount of gas is seen within the small intestinal loops and considered within normal limits.

The colon is seen in the expected position and moderately distended by fluid and appears hypomotile.

DATE

8/8/21



PATIENT RADIOGRAPHIC DIAGNOSIS

- Bosco Hrevnak
- Fluid filled, potential adynamic colon
 - Empty stomach
 - Possible very mild peritoneal effusion – likely secondary to suspected gastroenteritis

SPECIES INTERPRETATION OF THE FINDINGS & FURTHER RECOMMENDATIONS

Canine The findings are compatible with gastroenteritis with a secondary fluid filled adynamic colon. There is no evidence of radiopaque foreign material or signs for gastrointestinal mechanical obstruction.

BREED Recommend empirical management including respective gastrointestinal diet.

Mixed

SEX

Male

AGE

5 Years 8 Months



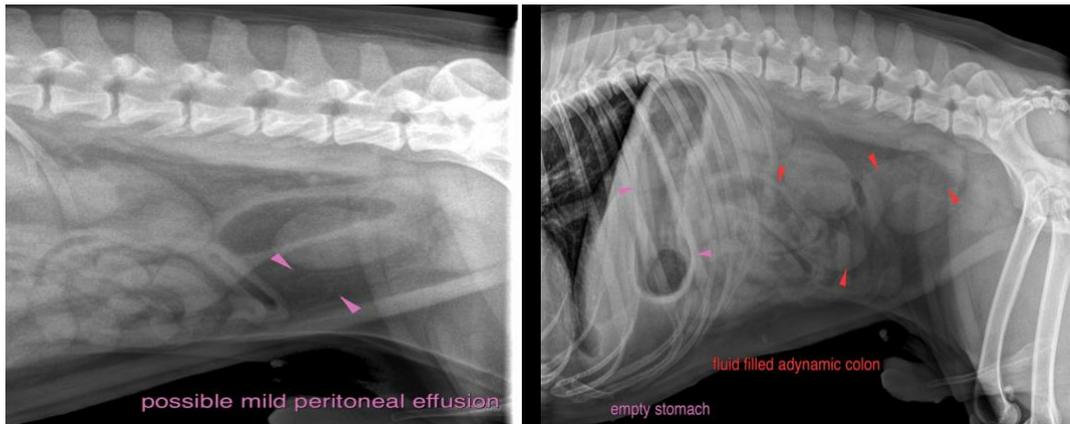

INTERPRETED BY

Sebastian Schaub,
DVM Dr. med. vet.
DipECVDI

The information and recommendations provided are based on the images presented by the referring veterinarian. No evaluation can be communicated regarding pathology that was not visible in the image/video clips provided.

HOSPITAL NAME

DPC Veterinary H

Thank you for this referral. If the clinical or image interpretation does not parallel your findings or if I can be of any further assistance please contact me.

Sebastian Schaub, Sebastian Schaub, DVM, Dr. med. vet. DipECVDI
sebast.schaub@gmail.com

REFERRING VET

Dr. White

INVOICE

12481

DATE

8/8/21