



**PATIENT PRESENTING CLINICAL SIGNS**

Kyo Adinolfe History: Tuesday came back from being outside and was limping on right hind.  
Abnormal PE/Chem/CBC/UA Results: RIGHT HIND: SWOLLEN AND TENDER FROM MID METATARSAL AREA TO TOES. MISSING TOE NAIL ON D3 AND D4. 3 LEGGED LAME.

**SPECIES**

Feline

**RADIOGRAPHIC STUDY OF THE RIGHT HIND PAW**

Radiographs of the right hind paw in orthogonal imaging planes are provided for review.

**BREED**

DSH

**RADIOGRAPHIC FINDINGS**

The third and fourth digit of the right hind paw presents with a circumferential, homogeneous soft tissue swelling, III > IV. The osseous and soft tissue structures of the right hind paw are within normal limits.

**SEX**

Male

The remainder of the osseous and soft tissue structures of the right hind paw are within normal limits.

**RADIOGRAPHIC DIAGNOSIS**

**AGE**

- Soft tissue swelling third and fourth digit right hind paw, III > IV

2 Years 3 Months

**INTERPRETATION OF THE FINDINGS & FURTHER RECOMMENDATIONS**

**INTERPRETED BY**

Sebastian Schaub,  
DVM Dr. med. vet.  
DipECVDI

Due to the acute onset of clinical signs and missing nails, a traumatic origin of the soft tissue swelling of the third and fourth digit of the right hind limb is considered likely. The radiographic study presents no signs of fracture.

**HOSPITAL NAME**

Elizabeth AH

**REFERRING VET**

Dr Leon Anderson,  
DVM

**INVOICE**

23809

**DATE**

8/4/23



**PATIENT**

Kyo Adinolfe

**SPECIES**

Feline

**BREED**

DSH

**SEX**

Male

**AGE**

2 Years 3 Months



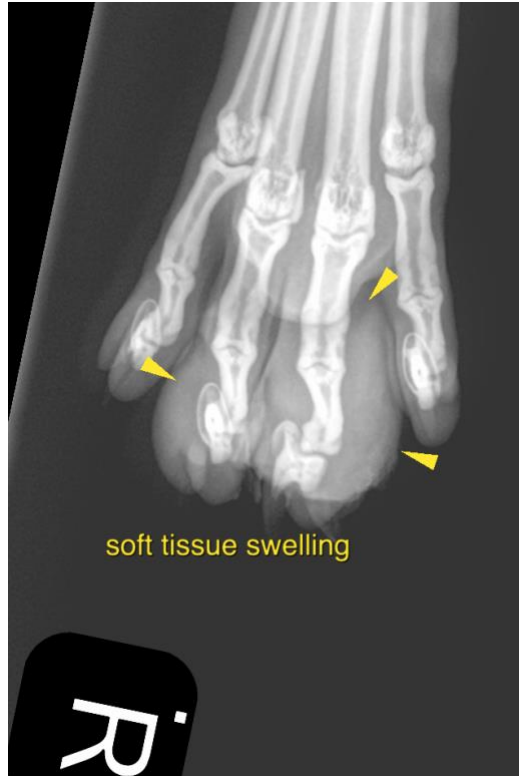

**INTERPRETED BY**

Sebastian Schaub,  
DVM Dr. med. vet.  
DipECVDI

**The information and recommendations provided are based on the images presented by the referring veterinarian/sonographer. No evaluation can be communicated regarding pathology that was not visible in the image/video clips provided.**

Thank you for this referral. If the clinical or image interpretation does not parallel your findings or if I can be of any further assistance please contact me.

**HOSPITAL NAME**

Elizabeth AH

**Sebastian Schaub**, Sebastian Schaub, DVM, Dr. med. vet. DipECVDI  
info@Sonopath.com

**REFERRING VET**

Dr Leon Anderson,  
DVM

**INVOICE**

23809

**DATE**

8/4/23