



PATIENT

Luna Zinchenko

PRESENTING CLINICAL SIGNS

Fetus count

RADIOGRAPHIC STUDY OF THE ABDOMEN

Radiographs of the abdomen in two imaging planes are provided for review.

SPECIES

Feline

RADIOGRAPHIC FINDINGS

The surrounding bony structures are within normal limits.

BREED

Sphynx

No abnormalities of the extraabdominal soft tissues are noted. The abdominal wall is smooth and thin.

The serosal detail is maintained throughout the peritoneal and retroperitoneal space.

SEX

Female

The liver is appropriate in position, size and presents uniform opacity.

The splenic head is in the anticipated position and within normal limits for size and opacity. The splenic body and tail are considered normal for position, size, shape and opacity.

AGE

1 Year, 1 Month

Both kidneys are seen and present with normal size, shape, delineation and opacity. The urinary bladder is in its anticipated position. No radiopaque calculi are noted throughout the upper and lower urinary tract.

The uterine horns are significantly enlarged, and the intestinal tract is displaced cranially and dorsally by the mass effect. Faintly mineralized fetal skeletal structures are noted within the uterine horns

INTERPRETED BY

Sebastian Schaub, DVM
Dr. med. vet. DipECVDI

RADIOGRAPHIC DIAGNOSIS

- Gravid uterus

HOSPITAL NAME

DPC Veterinary
Hospital

INTERPRETATION OF THE FINDINGS & FURTHER RECOMMENDATIONS

The fetal skeletal structures are not well mineralized at this point, impeding fetal count – I can appreciate 6 fetal spines.

REFERRING VET

Dr. Rivera

INVOICE

53846

DATE

8-31-22



PATIENT

Luna Zinchenko

SPECIES

Feline

BREED

Sphynx

SEX

Female

AGE

1 Year, 1 Month

INTERPRETED BY

Sebastian Schaub, DVM
Dr. med. vet. DipECVDI

HOSPITAL NAME

DPC Veterinary
Hospital

REFERRING VET

Dr. Rivera

INVOICE

53846

DATE

8-31-22



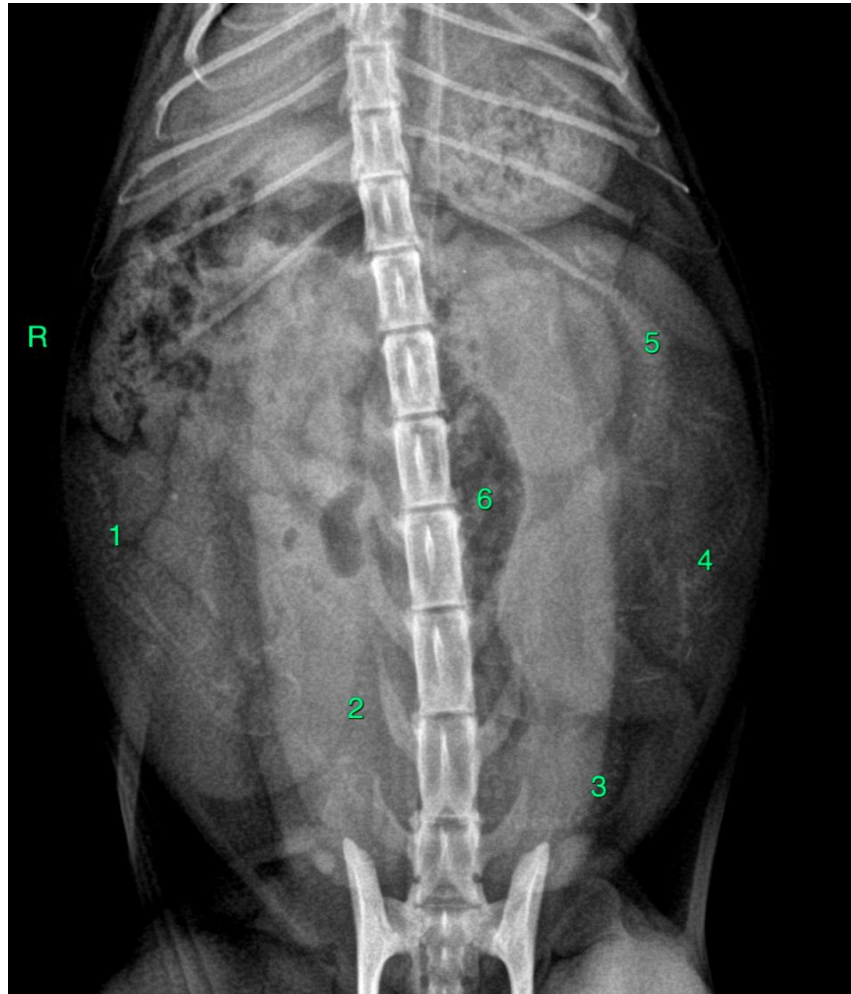

The information and recommendations provided are based on the images presented by the referring veterinarian/sonographer. No evaluation can be communicated regarding pathology that was not visible in the image/video clips provided.

Thank you for this referral. If the clinical or image interpretation does not parallel your findings or if I can be of any further assistance please contact me.

Sebastian Schaub, Sebastian Schaub, DVM, Dr. med. vet. DipECVDI
sebast.schaub@gmail.com