SonoPath Teleradiology

EDUCATIONAL TELECONSULTATION SERVICES™

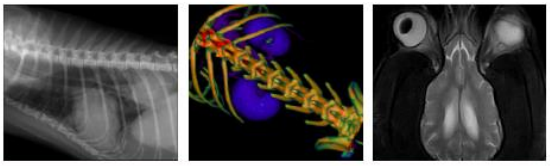

SonoPath.com
1-800-838-4268 info@sonopath.com

PATIENT

Leo Boud

SPECIES

Canine

BREED

Pit x

SEX

Male (N)

AGE

3-13-2019

INTERPRETED BY

Sebastian Schaub, DVM
Dr. med. vet. DipECVDI

HOSPITAL NAME

Cottage Grove
Veterinary Clinic

REFERRING VET

Damewood

INVOICE

53822

DATE

8-30-22

PRESENTING CLINICAL SIGNS

Lame when stands up for the first few steps then resolves

RADIOGRAPHIC STUDY OF THE LEFT SHOULDER JOINT

Radiographs of the left shoulder joint in two orthogonal imaging planes are provided for review.

RADIOGRAPHIC FINDINGS

The left shoulder joint presents smooth osseous margins. There is a mild semicircular sclerosis of the intertubercular sulcus of the left humerus. At the cranioproximal aspect of the greater tubercle of the left humerus, a small ovoid shaped mineralized body is seen, measuring 3 mm in size.

RADIOGRAPHIC DIAGNOSIS

- Equivocal mild sclerosis intertubercular sulcus left humerus
- Suspect calcifying tendinopathy left supraspinatus muscle – commonly an incidental finding

INTERPRETATION OF THE FINDINGS & FURTHER RECOMMENDATIONS

The mild sclerosis can indicate tendinopathy of the left bicipital tendon – check if pain can be elicited on maximum flexion of the right shoulder joint and accompanying pressure on the bicipital tendon . If clinical findings are suggestive for pathology of the left bicipital tendon, an ultrasound examination of the left shoulder joint can be used as advanced imaging modality.

SonoPath Teleradiology

EDUCATIONAL TELECONSULTATION SERVICES™

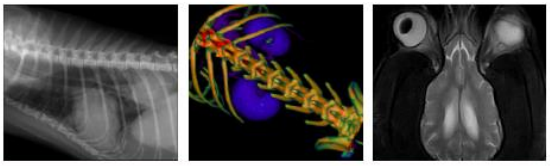

SonoPath.com
1-800-838-4268 info@sonopath.com

PATIENT

Leo Boud

SPECIES

Canine

BREED

Pit x

SEX

Male (N)

AGE

3-13-2019

INTERPRETED BY

Sebastian Schaub, DVM
Dr. med. vet. DipECVDI

HOSPITAL NAME

Cottage Grove
Veterinary Clinic

REFERRING VET

Damewood

INVOICE

53822

DATE

8-30-22

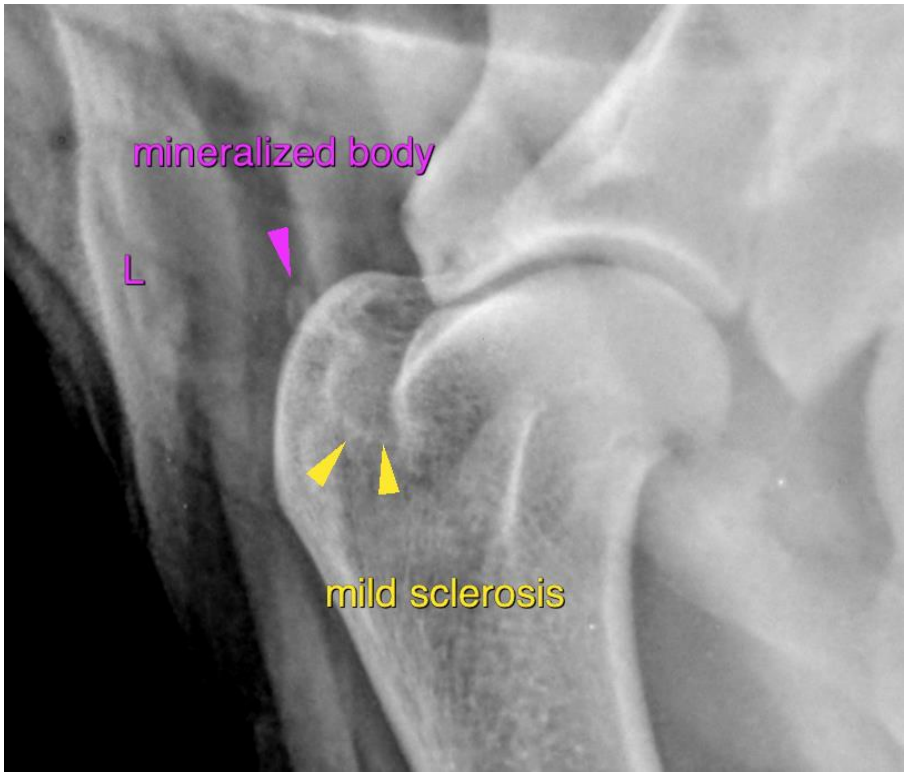

The information and recommendations provided are based on the images presented by the referring veterinarian/sonographer. No evaluation can be communicated regarding pathology that was not visible in the image/video clips provided.

Thank you for this referral. If the clinical or image interpretation does not parallel your findings or if I can be of any further assistance please contact me.

Sebastian Schaub, Sebastian Schaub, DVM, Dr. med. vet. DipECVDI
sebast.schaub@gmail.com