



PATIENT

Bailey Russell

PRESENTING CLINICAL SIGNS

Patient presented 2 weeks ago for dry honking coughing fits. Minimal improvement on simplicef and temaril P trial. The rest of the exam is wnl. Bailey is still eating and drinking normally. Does occasionally go to dog daycare.

SPECIES

Canine

RADIOGRAPHIC STUDY OF THE THORAX

Radiographs of the thorax in three imaging planes are provided for review.

BREED

Mal/Poo

RADIOGRAPHIC FINDINGS

At the caudal aspect of the humeral head of one shoulder joint, moderate osteophyte new bone formation is seen.

The extrathoracic soft tissues present homogeneous without abnormalities.

SEX

MN

The heart is of normal size and shape, there is no evidence of cardiac chamber or vascular enlargement. The pulmonary vasculature is within normal limits.

The cranial mediastinum presents the expected soft tissue opacity. The mediastinal width is less than twice the width of the vertebral column at the same level.

AGE

12 Years

The trachea is normal in diameter and presents the anticipated course. The luminal outline of the trachea is smooth.

The right middle lung lobe presents evidence of mild to moderate peribronchial cuffing.

INTERPRETED BY

Sebastian Schaub, DVM
Dr. med. vet. DipECVDI

The lung parenchyma presents the expected architecture and opacity; the intrapulmonary vascular branching is seen up to the third order lung vessels.

The diaphragm is well delineated with even surface and the expected mild cranial bulging of the diaphragmatic cupola.

HOSPITAL NAME

Gentle Doctor Animal
Hospital

RADIOGRAPHIC DIAGNOSIS

- Bronchial lung pattern, predominantly right middle lung lobe
- Degenerative osteoarthritis one shoulder joint.

REFERRING VET

Dr. Rotthaus

INTERPRETATION OF THE FINDINGS & FURTHER RECOMMENDATIONS

The bronchial pattern of the right middle lung lobe is suggestive for bronchitis, viral, bacterial, parasitic causes need to be considered. If clinical signs are refractory to empirical therapy, recommend complementing workup by bronchoscopy including BAL.

INVOICE

53790

DATE

8-29-22



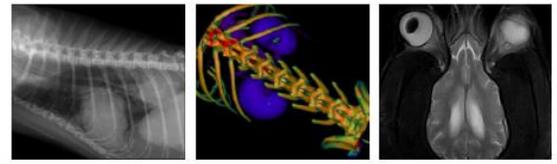

PATIENT

Bailey Russell

SPECIES

Canine

BREED

Mal/Poo

SEX

MN

AGE

12 Years

INTERPRETED BY

Sebastian Schaub, DVM
Dr. med. vet. DipECVDI

HOSPITAL NAME

Gentle Doctor Animal
Hospital

REFERRING VET

Dr. Rotthaus

INVOICE

53790

DATE

8-29-22



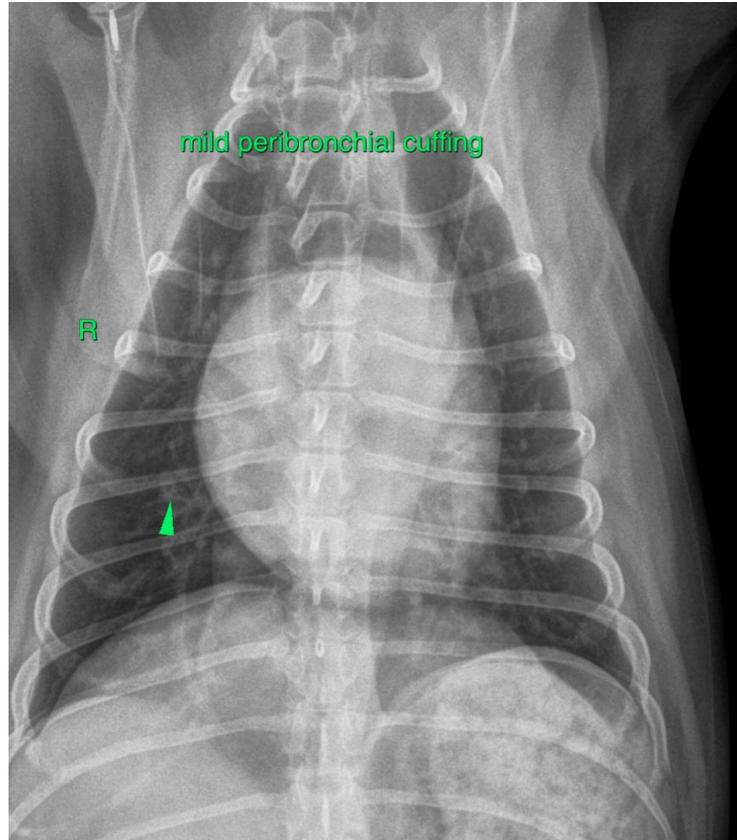

The information and recommendations provided are based on the images presented by the referring veterinarian/sonographer. No evaluation can be communicated regarding pathology that was not visible in the image/video clips provided.

Thank you for this referral. If the clinical or image interpretation does not parallel your findings or if I can be of any further assistance please contact me.

Sebastian Schaub, Sebastian Schaub, DVM, Dr. med. vet. DipECVDI
sebast.schaub@gmail.com