



PATIENT PRESENTING CLINICAL SIGNS

Linda Trelles History: S: E/D/U/D OK NO C/S/V/D Here for masses underneath axilla o said he was here 3 months ago for the same problem O: severe dental calculus and gingivitis, trench mouth mammary masses small on L side cranial mammary gland, larger one on R side cranial mammary gland heart murmur III/VI A: r/o neoplasia r/o cardiac ds dental ds P: cbc/chem/T4 UA sent home urine container 2 view rads with consult surgical estimate for mammary gland mass removal with biopsy to lab x 2 level 2-3 with spay and dental recommend echocardiogram

SPECIES

Canine

RADIOGRAPHIC STUDY OF THE THORAX & ABDOMEN

BREED

Maltese

Thorax

The surrounding bony structures are within normal limits.

SEX

Female

The extrathoracic soft tissues present homogeneous without abnormalities.

The caudal contour of the cardiac silhouette is steep and the caudal cardiac waist is lost. The pulmonary vasculature is within normal limits.

AGE

11 Years

The cranial mediastinum presents the expected soft tissue opacity. The mediastinal width is less than twice the width of the vertebral column at the same level.

The trachea is normal in diameter and presents the anticipated course. The luminal outline of the trachea is smooth.

INTERPRETED BY

Sebastian Schaub,
DVM Dr. med. vet.
DipECVDI

The bronchial tree presents with thin walls and tapers uniformly towards the periphery as expected. In the most ventral aspect of the right caudal lung lobe, an ill-defined region of alveolar pattern is noted. The lung parenchyma presents the expected architecture and opacity; the intrapulmonary vascular branching is seen up to the third order lung vessels.

HOSPITAL NAME

Animal Paradise
Hospital

The diaphragm is well delineated with even surface and the expected mild cranial bulging of the diaphragmatic cupola.

Abdomen

REFERRING VET

Dr. Hellwarth

The surrounding bony structures are within normal limits.

No abnormalities of the extraabdominal soft tissues are noted. The abdominal wall is smooth and thin.

The serosal detail is maintained throughout the peritoneal and retroperitoneal space.

INVOICE

17085

The liver is appropriate in position, size and presents uniform opacity.

DATE

8/26/22



PATIENT The splenic head is in the anticipated position and within normal limits for size and opacity. The splenic body and tail are considered normal for position, size, shape and opacity.

Linda Trelles

Both kidneys are seen and present with normal size, shape, delineation and opacity. The urinary bladder is in its anticipated position. No radiopaque calculi are noted throughout the upper and lower urinary tract.

SPECIES

Canine

The stomach is in its anticipated position and presents normal content. The small intestinal loops are of even diameter and non-dilated, a small amount of gas is seen within the small intestinal loops and considered within normal limits.

BREED

Maltese

The colon is seen in the expected position and presents with appropriate content.

RADIOGRAPHIC DIAGNOSIS

SEX

Female

- Alveolar pattern ventral aspect right caudal lung lobe
- Mild left sided cardiomegaly without signs of decompensation
- Normal abdomen

INTERPRETATION OF THE FINDINGS & FURTHER RECOMMENDATIONS

AGE

11 Years

The alveolar pattern of the most ventral aspect of the right middle lung lobe is suggestive for pneumonia – might be chronic with hepatization of the lung parenchyma as there is no recent history of cough. Potentials can include hemorrhage or neoplastic infiltration. If not done so yet, recommend complete blood work to screen for inflammatory changes (e.g. leukocytosis, crp). Follow up radiographs in 2-4 weeks can be used to screen if the alveolar region is regressive or stationary, ultrasound FNA sampling can be considered as advanced diagnostic tool as well.

INTERPRETED BY

Sebastian Schaub,
DVM Dr. med. vet.
DipECVDD

HOSPITAL NAME

Animal Paradise
Hospital

REFERRING VET

Dr. Hellwarth



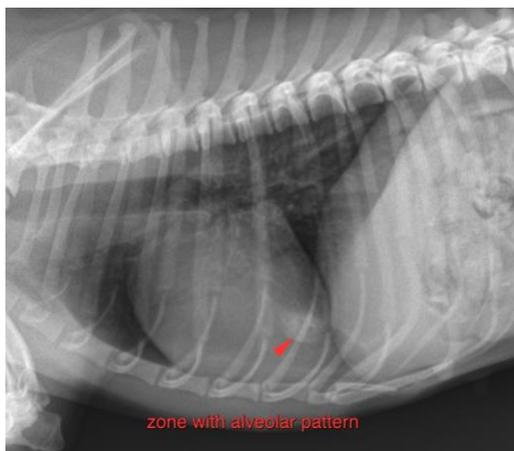

INVOICE

17085

The information and recommendations provided are based on the images presented by the referring veterinarian/sonographer. No evaluation can be communicated regarding pathology that was not visible in the image/video clips provided.

DATE

8/26/22



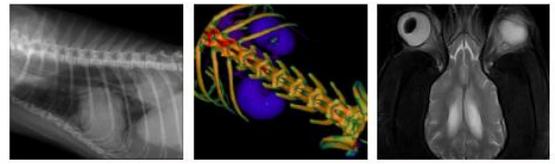

PATIENT

Linda Trelles

Thank you for this referral. If the clinical or image interpretation does not parallel your findings or if I can be of any further assistance please contact me.

SPECIES

Canine

Sebastian Schaub, Sebastian Schaub, DVM, Dr. med. vet. DipECVDI
sebast.schaub@gmail.com

BREED

Maltese

SEX

Female

AGE

11 Years

INTERPRETED BY

Sebastian Schaub,
DVM Dr. med. vet.
DipECVDI

HOSPITAL NAME

Animal Paradise
Hospital

REFERRING VET

Dr. Hellwarth

INVOICE

17085

DATE

8/26/22