



PATIENT PRESENTING CLINICAL SIGNS

Ally Wilhelm Approximately 2 weeks ago was noted to have decreased appetite with intermittent vomiting and reluctance to play with litter mate At times seems restless and reluctant to settle Some improvement with gabapentin

SPECIES Abnormal PE/Chem/CBC/UA Results: Stiff in the left hip Chronic history of bilateral luxating patellas Some reluctance to bend neck to the left

Canine

RADIOGRAPHIC STUDY OF THE PELVIS

Radiographs of the pelvis in two imaging planes are provided for review. Radiographs are provided in JPEG file format.

BREED

Bichon Frise

RADIOGRAPHIC FINDINGS

SEX

The osseous and surrounding soft tissue structures of the pelvis are within normal limits. Both coxofemoral joints present mild medially diverging joint space. The center of the femoral heads is level with the dorsal acetabular rim. A sclerotic line is visible level with the transition between the femoral head & neck.

FS

RADIOGRAPHIC DIAGNOSIS

AGE

- Mild hip dysplasia

2 Years

INTERPRETED BY

INTERPRETATION OF THE FINDINGS & FURTHER RECOMMENDATIONS

The appreciated changes indicate mild dysplasia of the coxofemoral joints, the findings are of questionable clinical relevance.

Sebastian Schaub, DVM
Dr. med. vet. DipECVDI

HOSPITAL NAME

Wellington Animal
Hospital

REFERRING VET

Dr. Liz Dennis

INVOICE

59943

DATE

8-25-23





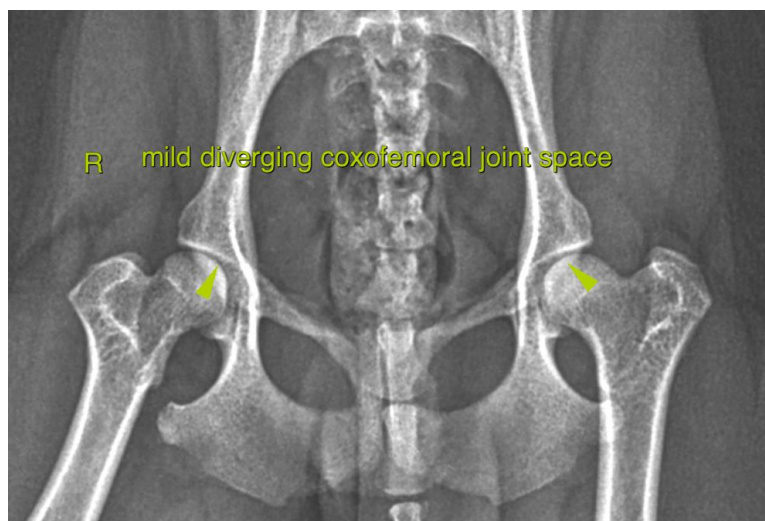

PATIENT The information and recommendations provided are based on the images presented by the referring veterinarian/sonographer. No evaluation can be communicated regarding pathology that was not visible in the image/video clips provided.

Ally Wilhelm

Thank you for this referral. If the clinical or image interpretation does not parallel your findings or if I can be of any further assistance please contact me.

SPECIES

Canine

Sebastian Schaub, Sebastian Schaub, DVM, Dr. med. vet. DipECVDI
info@sonopath.com

BREED

Bichon Frise

SEX

FS

AGE

2 Years

INTERPRETED BY

Sebastian Schaub, DVM
Dr. med. vet. DipECVDI

HOSPITAL NAME

Wellington Animal
Hospital

REFERRING VET

Dr. Liz Dennis

INVOICE

59943

DATE

8-25-23