



**PATIENT PRESENTING CLINICAL SIGNS**

**PATIENT**  
Brisket Linden  
History: 8 month old male corgi presented for vomiting throughout last night. Owner tells me that he ate a nyla bone and is throwing up pieces. Pet's behavior is on the quiet side but still had an appetite when offered white rice(vomited 20 min later).

**SPECIES**  
Canine  
Abnormal PE/Chem/CBC/UA Results: Physical Examination Key -- (N= Normal, A= Abnormal)  
CV/Respiratory: Normal heart rate and rhythm, no murmur, pulses strong and synchronous, normal bronchovesicular sounds. EENT: Clear OU and AU. No nasal discharge. No cough on tracheal palpation. Oral cavity: N Musculoskeletal: BCS = 5/9. Ambulatory x 4. Uro/Perineum: Intact male, 2 descended testicles Abd/GI: Painful, tense. No obvious FB, masses or fluid wave palpated Lymph Nodes: No peripheral lymphadenopathy Neurological: Alert and appropriate. No significant abnormalities Skin: Good hair coat. No ectoparasites seen Mentation: BAR Hydration: ~5 dehydration Fecal: Not performed today Diagnostic Testing Needed: CBC/CHEM/cPL, Abdominal radiographs Declined Diagnostics/Treatments: None Findings: 1) CBC: NSF 2) CHEM: CI 107 (109-122) 3) cPL: NORMAL 4) Abdominal radiographs: No obvious intestinal obstruction

**BREED**

Corgi Welsh

**SEX**

Male

**RADIOGRAPHIC STUDY OF THE ABDOMEN**

Radiographs of the abdomen in two orthogonal imaging planes are provided for review.

**RADIOGRAPHIC FINDINGS**

**AGE**

8 Months

The surrounding bony structures are within normal limits.

No abnormalities of the extraabdominal soft tissues are noted. The abdominal wall is smooth and thin.

**INTERPRETED BY**

Sebastian Schaub, DVM  
Dr. med. vet. DipECVDI

The serosal detail is maintained throughout the peritoneal and retroperitoneal space.

The liver is appropriate in position, size and presents uniform opacity.

**HOSPITAL NAME**

DPC Veterinary Hospital

The splenic head is in the anticipated position and within normal limits for size and opacity. The splenic body and tail are considered normal for position, size, shape and opacity.

Both kidneys are seen and present with normal size, shape, delineation and opacity. The urinary bladder is in its anticipated position. No radiopaque calculi are noted throughout the upper and lower urinary tract.

**REFERRING VET**

Dr. Rivera

The stomach is in its anticipated position and empty.

In the mid abdomen, an intestinal loop, containing a small amount of foamy material is seen, without overt distension of the respective intestinal segment. The small intestinal loops are of even diameter and non-dilated, a small amount of gas is seen within the small intestinal loops and considered within normal limits.

**INVOICE**

53618

The colon is seen in the expected position and empty.

**RADIOGRAPHIC DIAGNOSIS**

- Mild amount of foamy material in an intestinal segment

**DATE**

8-21-22

**INTERPRETATION OF THE FINDINGS & FURTHER RECOMMENDATIONS**

The appreciated foamy material in an intestinal segment can present either small amount of chymus in the small intestinal tract or fecal material in the region of the cecum. There are no signs



**PATIENT**

Brisket Linden

for mechanical gastrointestinal obstruction. Consider empirical management for possible gastritis/gastroenteritis. If clinical signs are refractory to therapy, recommend follow up radiographs or a complete abdominal ultrasound examination.

**SPECIES**

Canine

**BREED**

Corgi Welsh

**SEX**

Male

**AGE**

8 Months

**INTERPRETED BY**

Sebastian Schaub, DVM  
Dr. med. vet. DipECVDI

**HOSPITAL NAME**

DPC Veterinary  
Hospital

**REFERRING VET**

Dr. Rivera

**INVOICE**

53618

**DATE**

8-21-22



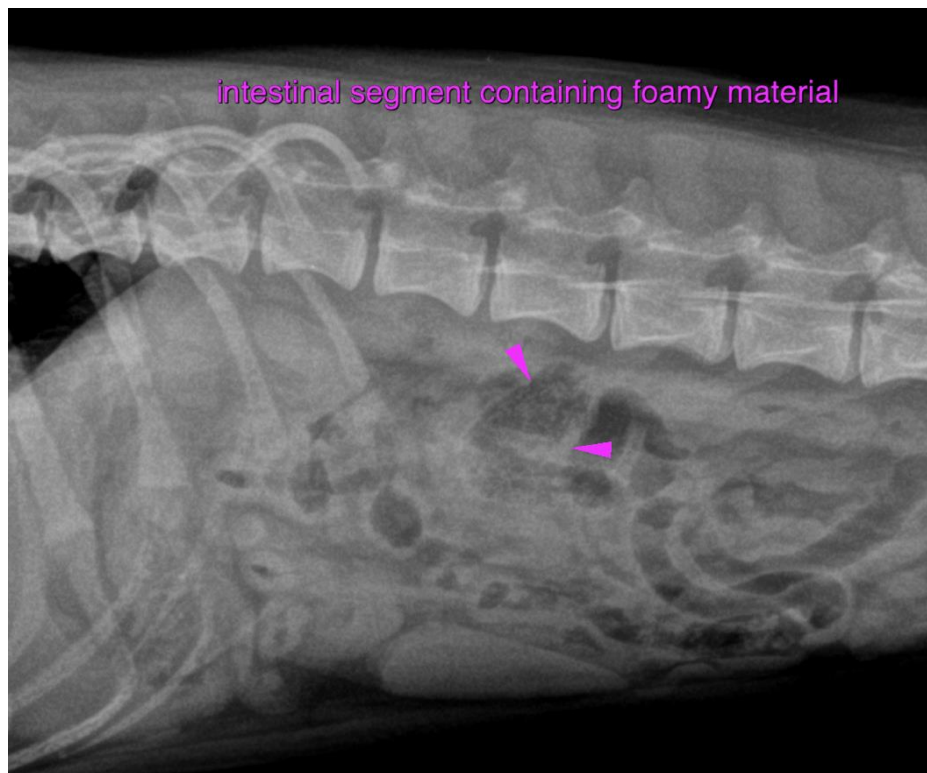

The information and recommendations provided are based on the images presented by the referring veterinarian/sonographer. No evaluation can be communicated regarding pathology that was not visible in the image/video clips provided.

Thank you for this referral. If the clinical or image interpretation does not parallel your findings or if I can be of any further assistance please contact me.

**Sebastian Schaub**, Sebastian Schaub, DVM, Dr. med. vet. DipECVDI  
sebast.schaub@gmail.com