



PATIENT PRESENTING CLINICAL SIGNS

PATIENT Vyacheslav St. John **PRESENTING CLINICAL SIGNS** History: o reports frequent hard swallowing with some neck extension, no obvious findings on intubation/oral exam e/d well, no vomiting

SPECIES Abnormal PE/Chem/CBC/UA Results: unremarkable cbc/chem in house

Canine COMPUTED TOMOGRAPHIC STUDY OF THE NECK

A high-resolution plain CT study of the neck is provided for review.

BREED COMPUTED TOMOGRAPHIC FINDINGS

DLH The pictured parts of the dentition are complete and unremarkable in all jaw quadrants.

SEX The nasal cavity presents the expected aerated spaces between thin & even conchae and turbinates with smooth mucosal lining.

Neutered Male

Both temporomandibular joints present congruent joint spaces with even subchondral bone surfaces and are considered within normal limits.

AGE

11 Months

Both tympanic bullae are aerated, the mucosal lining is not seen, the bony wall is smooth and thin. The external ear canals are within normal limits.

INTERPRETED BY The submandibular and medial retropharyngeal lymph nodes are moderately enlarged.

Sebastian Schaub,
DVM Dr. med. vet.
DipECVDI

In the subcutaneous tissue at the right ventral aspect of the neck, in the region of the jugular vein, a mild soft tissue swelling with small gas inclusions is appreciated – likely secondary to preceding venipuncture.

HOSPITAL NAME COMPUTED TOMOGRAPHIC DIAGNOSIS

Queen Creek VC

- Lymphadenopathy mandibular and medial retropharyngeal lymph nodes bilaterally

INTERPRETATION OF THE FINDINGS & FURTHER RECOMMENDATIONS

REFERRING VET

Dr. Mackenzie Kurth

The lymphadenopathy of the tributary lymph nodes of the skull can be caused by reactive hyperplasia, distinctive lymph node hyperplasia of young cats or is a sequela to malignant infiltrative disease.

INVOICE Recommend FNA sampling of the respective lymph nodes.

24003

DATE

8/18/23



PATIENT

Vyacheslav St. John

SPECIES

Canine

BREED

DLH

SEX

Neutered Male

AGE

11 Months



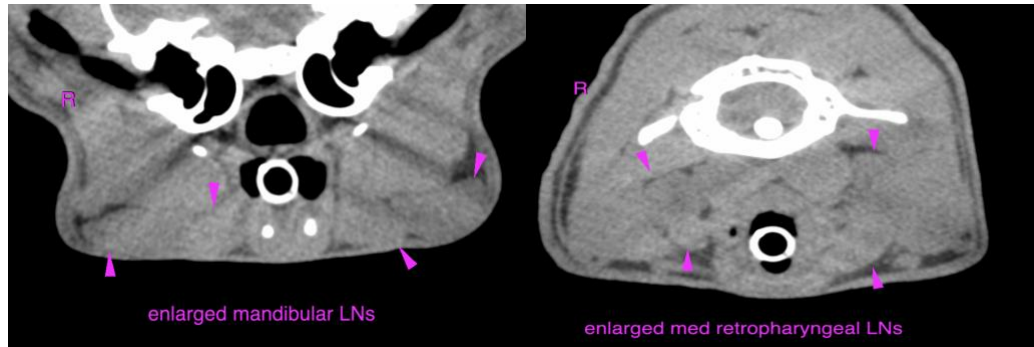

The information and recommendations provided are based on the images presented by the referring veterinarian/sonographer. No evaluation can be communicated regarding pathology that was not visible in the image/video clips provided.

Thank you for this referral. If the clinical or image interpretation does not parallel your findings or if I can be of any further assistance please contact me.

Sebastian Schaub, Sebastian Schaub, DVM, Dr. med. vet. DipECVDI
info@sonopath.com

INTERPRETED BY

Sebastian Schaub,
DVM Dr. med. vet.
DipECVDI

HOSPITAL NAME

Queen Creek VC

REFERRING VET

Dr. Mackenzie Kurth

INVOICE

24003

DATE

8/18/23