



PATIENT PRESENTING CLINICAL SIGNS

PATIENT Marcelo Ordenana **PRESENTING CLINICAL SIGNS** History: Pet is here for nail issue hind right leg, O took him to another veterinarian, they sent him medications two months ago, they placed a very small cone and that made him continue to hurt the wound

SPECIES Abnormal PE/Chem/CBC/UA Results:

Canine RADIOGRAPHIC STUDY OF THE THORAX AND RIGHT HIND PAW

A complete set of radiographs of the thorax and the right hind paw is provided for review.

BREED RADIOGRAPHIC FINDINGS

Shih Tzu

Thorax:

SEX The periarticular bones of both shoulder joints present moderate osteophyte new bone formation.

Male The extrathoracic soft tissues present homogeneous without abnormalities.

AGE The heart is of normal size and shape, there is no evidence of cardiac chamber or vascular enlargement. The pulmonary vasculature is within normal limits.

9 Years The cranial mediastinum presents the expected soft tissue opacity. The mediastinal width is less than twice the width of the vertebral column at the same level.

INTERPRETED BY The trachea is normal in diameter and presents the anticipated course. The luminal outline of the trachea is smooth.

Sebastian Schaub,
DVM Dr. med. vet.
DipECVDI

The bronchial tree presents with thin walls and tapers uniformly towards the periphery as expected. The lung parenchyma presents the expected architecture and opacity; the intrapulmonary vascular branching is seen up to the third order lung vessels.

HOSPITAL NAME

Animal Paradise H The diaphragm is well delineated with even surface and the expected mild cranial bulging of the diaphragmatic cupola.

REFERRING VET

Dr. Hellwarth

Right Hind Paw:

The second digit presents a moderate to marked circumferential, mild heterogeneous, soft tissue swelling level with the middle and distal phalanx. The distal phalanx presents advanced lysis of the unguis process and the nail is absent.

INVOICE

12537 The remainder of the osseous and soft tissue structures of the right hind paw are within normal limits.

DATE

8/15/21

RADIOGRAPHIC DIAGNOSIS



PATIENT

Marcelo Ordenana

- Monostotic aggressive osteolytic lesion distal phalanx second digit right hind limb with accompanying marked soft tissue swelling
- Degenerative osteoarthritis shoulder joints bilaterally
- No evidence of pulmonary metastatic disease

SPECIES

Canine

INTERPRETATION OF THE FINDINGS & FURTHER RECOMMENDATIONS

The findings are equivocal for either severe onychitis or neoplasia (e.g. squamous cell carcinoma) of the second phalanx of the right hind limb. Amputation of the affected digit is the therapy of choice.

BREED

Shih Tzu

SEX

Male

AGE

9 Years



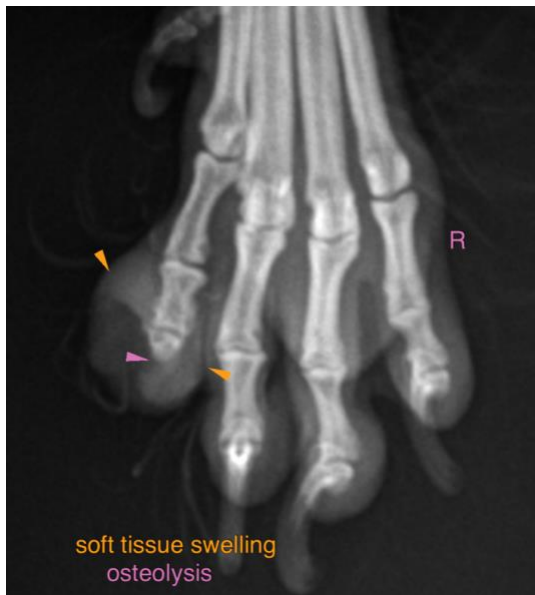

INTERPRETED BY

Sebastian Schaub,
DVM Dr. med. vet.
DipECVDI

HOSPITAL NAME

Animal Paradise H

The information and recommendations provided are based on the images presented by the referring veterinarian. No evaluation can be communicated regarding pathology that was not visible in the image/video clips provided.

REFERRING VET

Dr. Hellwarth

Thank you for this referral. If the clinical or image interpretation does not parallel your findings or if I can be of any further assistance please contact me.

Sebastian Schaub, Sebastian Schaub, DVM, Dr. med. vet. DipECVDI
sebast.schaub@gmail.com

INVOICE

12537

DATE

8/15/21



PATIENT

Marcelo Ordenana

SPECIES

Canine

BREED

Shih Tzu

SEX

Male

AGE

9 Years

INTERPRETED BY

Sebastian Schaub,
DVM Dr. med. vet.
DipECVDI

HOSPITAL NAME

Animal Paradise H

REFERRING VET

Dr. Hellwarth

INVOICE

12537

DATE

8/15/21