



PATIENT PRESENTING CLINICAL SIGNS

Rusty Dent History: Rough housing with other dog. Came up acutely lame on RF.
Abnormal PE/Chem/CBC/UA Results: T=101.6. Acute RF Non weight bearing lameness. Painful on extension of elbow r/o fracture vs soft tissue.

SPECIES RADIOGRAPHIC STUDY OF THE ELBOW JOINTS

Canine A complete set of radiographs of the elbow joints is provided for review.

BREED RADIOGRAPHIC FINDINGS

Dachshund Mix Both elbow joints present smooth margins of the subchondral bone. No abnormalities of the surrounding soft tissue structures.

SEX RADIOGRAPHIC DIAGNOSIS

Neutered Male

- Normal elbow joints

AGE INTERPRETATION OF THE FINDINGS & FURTHER RECOMMENDATIONS

7 Years The current set of radiographs of the elbow joints presents without abnormalities, there is no evidence of fracture. The presumptive diagnosis is contusion. Check clinically for any open wounds, by radiography no gas inclusions are appreciated.

INTERPRETED BY

Sebastian Schaub,
DVM Dr. med. vet.
DipECVDI

HOSPITAL NAME

Bergen County VC

REFERRING VET

Dr. Lewis

INVOICE

12532

DATE

8/14/21



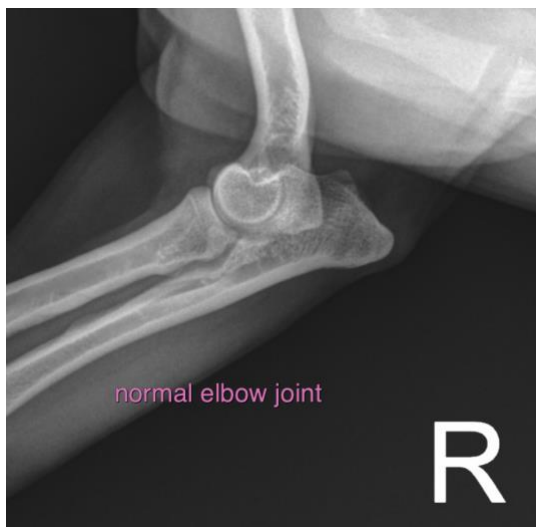

The information and recommendations provided are based on the images presented by the referring veterinarian. No evaluation can be communicated regarding pathology that was not visible in the image/video clips provided.



PATIENT

Rusty Dent

Thank you for this referral. If the clinical or image interpretation does not parallel your findings or if I can be of any further assistance please contact me.

SPECIES

Canine

Sebastian Schaub, Sebastian Schaub, DVM, Dr. med. vet. DipECVDI
sebast.schaub@gmail.com

BREED

Dachshund Mix

SEX

Neutered Male

AGE

7 Years

INTERPRETED BY

Sebastian Schaub,
DVM Dr. med. vet.
DipECVDI

HOSPITAL NAME

Bergen County VC

REFERRING VET

Dr. Lewis

INVOICE

12532

DATE

8/14/21