



**PATIENT PRESENTING CLINICAL SIGNS**

Toby Vocaturo was crying in pain and sensitive on touching his back he is improving over gabapentin and prednison  
Abnormal PE/Chem/CBC/UA Results: lumbar spinal hyperesthesia

**SPECIES RADIOGRAPHIC STUDY OF THE LUMBAR SPINE**

Canine Radiographs of the lumbar spine in two orthogonal imaging planes are provided for review.

**RADIOGRAPHIC FINDINGS**

**BREED** Generalized ventral and/or lateral spondylosis formation is seen along the lumbar spine.

Lab The intervertebral disc space T13/L1 is narrowed. No additional abnormalities of the osseous and surrounding soft tissue structures of the lumbar spine.

**RADIOGRAPHIC DIAGNOSIS**

- SEX**
- Discopathy T13/L1
  - Spondylosis deformans, along the lumbar spine
- MN**

**AGE INTERPRETATION OF THE FINDINGS & FURTHER RECOMMENDATIONS**

8 Years The discopathy T13/L1 may or may not be associated with compressive myelopathy as cause for the presenting clinical signs. If clinical signs deteriorate again or neurological deficits develop, recommend cross-sectional imaging of the spine.

**INTERPRETED BY**

Sebastian Schaub, DVM  
Dr. med. vet. DipECVDI

**HOSPITAL NAME**

CJAH

**REFERRING VET**

Gabriel

**INVOICE**

59668

**DATE**

8-13-23



**PATIENT**

Toby Vocaturo

**SPECIES**

Canine

**BREED**

Lab

**SEX**

MN

**AGE**

8 Years

**INTERPRETED BY**

Sebastian Schaub, DVM  
Dr. med. vet. DipECVDI

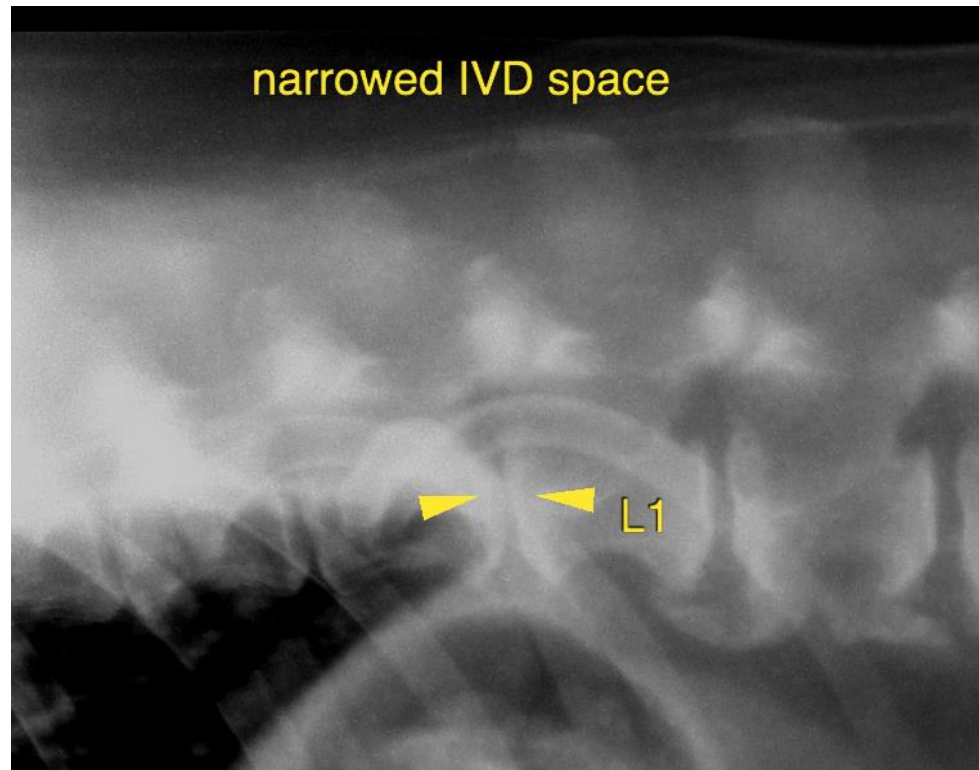

**HOSPITAL NAME**

CJAH

**REFERRING VET**

Gabriel

The information and recommendations provided are based on the images presented by the referring veterinarian/sonographer. No evaluation can be communicated regarding pathology that was not visible in the image/video clips provided.

Thank you for this referral. If the clinical or image interpretation does not parallel your findings or if I can be of any further assistance please contact me.

**Sebastian Schaub**, Sebastian Schaub, DVM, Dr. med. vet. DipECVDI  
[info@sonopath.com](mailto:info@sonopath.com)

**INVOICE**

59668

**DATE**

8-13-23