



**PATIENT PRESENTING CLINICAL SIGNS**

Ruby Scharmer Acute injury with lameness in the right pelvic limb  
Abnormal PE/Chem/CBC/UA Results: None

**SPECIES RADIOGRAPHIC STUDY OF THE PELVIS**

Canine A complete set of radiographs of the pelvis is provided for review.

**BREED RADIOGRAPHIC FINDINGS**

Schnauzer The colon is seen in the expected position and presents with appropriate content.

Regarding the visible growth plates of the patient, the age is considered  $\leq 10$  months.

Female Spayed The coxofemoral joints present smooth margins of the periarticular bones. The joint space of the coxofemoral joints is widened and the center of the femoral heads is lateral to the dorsal acetabular rim, R>L. The acetabular groove bilaterally is mildly shallow.

**SEX RADIOGRAPHIC DIAGNOSIS**

- Hip dysplasia with laxity of the coxofemoral joints, R>L

**AGE INTERPRETATION OF THE FINDINGS & FURTHER RECOMMENDATIONS**

3.5 Years The clinical relevance of the hip dysplasia for the acute presenting clinical signs is unclear. No additional clinically relevant abnormalities are appreciated, explaining the acute hind limb lameness.

**INTERPRETED BY**

Sebastian Schaub, DVM  
Dr. med. vet. DipECVDI

**HOSPITAL NAME**

Friendship Springs  
Veterinary Care

**REFERRING VET**

Trae Cutchin

**INVOICE**

59605

**DATE**

8-1-23





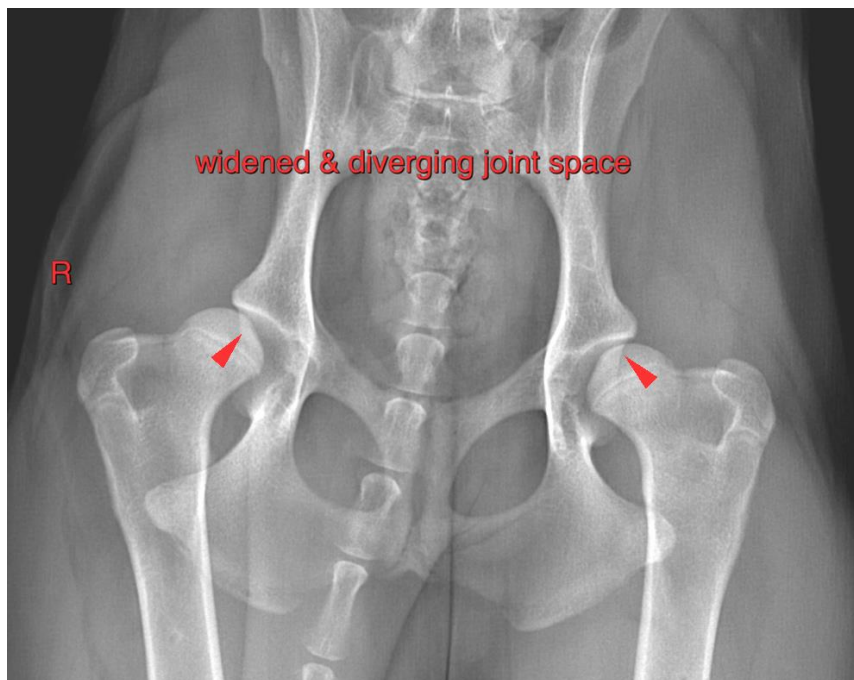

**PATIENT**

Ruby Scharmer

The information and recommendations provided are based on the images presented by the referring veterinarian/sonographer. No evaluation can be communicated regarding pathology that was not visible in the image/video clips provided.

**SPECIES**

Canine

Thank you for this referral. If the clinical or image interpretation does not parallel your findings or if I can be of any further assistance please contact me.

**BREED**

Schnauzer

**Sebastian Schaub**, Sebastian Schaub, DVM, Dr. med. vet. DipECVDI  
[info@sonopath.com](mailto:info@sonopath.com)

**SEX**

Female Spayed

**AGE**

3.5 Years

**INTERPRETED BY**

Sebastian Schaub, DVM  
Dr. med. vet. DipECVDI

**HOSPITAL NAME**

Friendship Springs  
Veterinary Care

**REFERRING VET**

Trae Cutchin

**INVOICE**

59605

**DATE**

8-1-23