



PATIENT PRESENTING CLINICAL SIGNS

PATIENT Bentley Vazquez
SPECIES Canine
BREED Cavalier
SEX NM
AGE 2 Years, 5 Months

Reason for Visit: anorexia / vomiting / soft stool History: 2.5y mn sweet , shy , vaccinated KCK. Owner reports : 6 days ago: decreased appetite 3 days ago began vomiting food Past 3 days ANOREXIC (drinking water okay & keeping it down) Yesterday "vomited bile ALOT"
 Abnormal PE/Chem/CBC/UA Results: Physical Examination Key -- (N= Normal, A= Abnormal)
 Mentation: BAR EENT: OU clear. AU clear, no debris. No cough on tracheal palpation. Oral cavity: No dental tartar. Lymph Nodes: Submandibular, prescapular and popliteal lymph nodes normal size, shape and consistency Skin: Healthy hair coat. No ectoparasites seen, skin clean dry and intact. CV/Respiratory: Normal heart rate and rhythm, no murmur, pulses strong and synchronous, normal bronchovesicular sounds. Abd/GI: Soft, non-painful, no fluid wave, no palpable masses or organomegaly. Rectal exam = NSF Uro/Perineum: No lesions or abnormalities. Musculoskeletal: BCS = 5/9. Ambulatory x 4, normal gait, normal palpation all 4 limbs. Neurological: Alert and appropriate. No deficits noted. Diagnostic Testing Needed: Blood work, CPL, Abdominal radiographs and consultation Declined Diagnostics/Treatments: N/A

RADIOGRAPHIC STUDY OF THE ABDOMEN

Radiographs of the abdomen in two orthogonal imaging planes are provided for review.

RADIOGRAPHIC FINDINGS

Stationary advanced degenerative osteoarthritis of the coxofemoral joints due to hip dysplasia.

No abnormalities of the extraabdominal soft tissues are noted. The abdominal wall is smooth and thin.

The serosal detail is maintained throughout the peritoneal and retroperitoneal space.

The liver is appropriate in position, size and presents uniform opacity.

The splenic head is in the anticipated position and within normal limits for size and opacity. The splenic body and tail are considered normal for position, size, shape and opacity.

Both kidneys are seen and present with normal size, shape, delineation and opacity. The urinary bladder is in its anticipated position. No radiopaque calculi are noted throughout the upper and lower urinary tract.

The stomach is in its anticipated position and contains a small amount of gas.

The small intestinal loops are of even diameter and non-dilated, a small amount of gas is seen within the small intestinal loops and considered within normal limits.

The colon is seen in the expected position and is empty but a small amount of gas and fluid. The colon appears rigid.

RADIOGRAPHIC DIAGNOSIS

- Empty gastrointestinal tract
- Hypodynamic appearing colon
- Stationary advanced degenerative osteoarthritis coxofemoral joints bilaterally, due to hip dysplasia

INVOICE

52688

DATE

7-5-22

Sebastian Schaub, DVM
 Dr. med. vet. DipECVDI

HOSPITAL NAME

DPC Veterinary Hospital

REFERRING VET

Dr. Oldenhoff



PATIENT

Bentley Vazquez

SPECIES

Canine

BREED

Cavalier

SEX

NM

AGE

2 Years, 5 Months

INTERPRETED BY

Sebastian Schaub, DVM
Dr. med. vet. DipECVDI

HOSPITAL NAME

DPC Veterinary
Hospital

REFERRING VET

Dr. Oldenhoff

INVOICE

52688

DATE

7-5-22

INTERPRETATION OF THE FINDINGS & FURTHER RECOMMENDATIONS

There is no evidence of radiopaque foreign material or signs for gastrointestinal mechanical obstruction. The overall empty gastrointestinal tract and rigid appearing colon are suggestive for gastroenteritis. Rule out underlying dietary indiscretion, parasitic infection, dysbacteriosis, other.



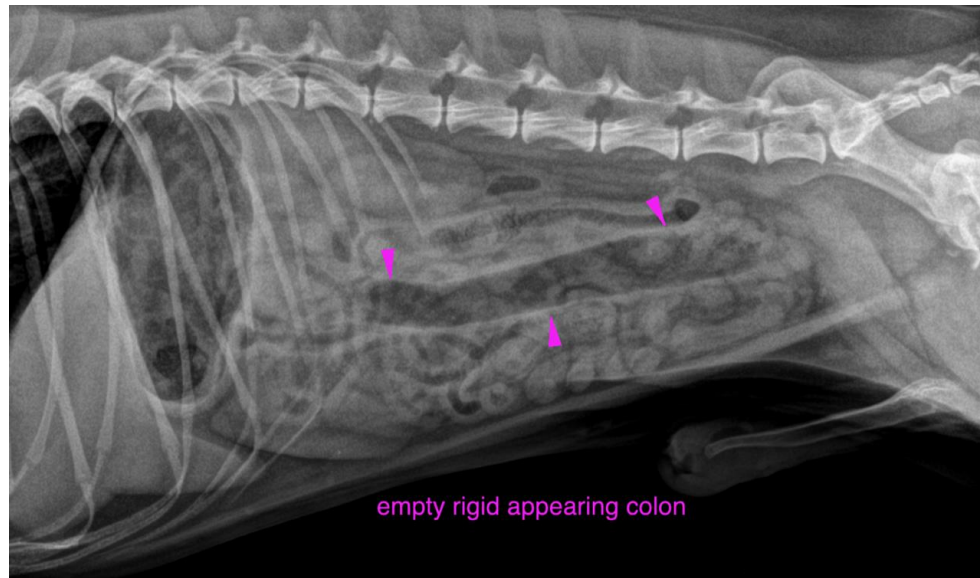

The information and recommendations provided are based on the images presented by the referring veterinarian/sonographer. No evaluation can be communicated regarding pathology that was not visible in the image/video clips provided.

Thank you for this referral. If the clinical or image interpretation does not parallel your findings or if I can be of any further assistance please contact me.

Sebastian Schaub, Sebastian Schaub, DVM, Dr. med. vet. DipECVDI
sebast.schaub@gmail.com