



PATIENT PRESENTING CLINICAL SIGNS

Harley Perez

Reason for Visit: URINARY History: p is a 1y4m old indoor/outdoor kitty presenting for urinary concern. o states p does not use a litter box anymore and has not since January. Monday p was in and out of the litter box 4 times within 45 mins. o did see urine in box and did not note any hematuria. yesterday p used box twice and o notes normal amount of urine as well. o not sure if p is coming in more due to hot weather, is concerned due to p's hx of urinary issue. otherwise p acting himself

SPECIES

Feline

BREED

DSH

SEX

NM

Abnormal PE/Chem/CBC/UA Results: Hydration: Adequate Mentation: BAR EENT: OU clear. AU clear, no debris. No cough on tracheal palpation. Oral cavity: No dental tartar. Lymph Nodes: Submandibular, prescapular and popliteal lymph nodes normal size, shape and consistency Skin: Healthy hair coat. No ectoparasites seen, skin clean dry and intact. CV/Respiratory: Normal heart rate and rhythm, no murmur, pulses strong and synchronous, normal bronchovesicular sounds. Abd/GI: Caudal abdomen--marked pain on bladder palpation, bladder is medium sized and fluctuant. Otherwise no fluid wave, no palpable masses or organomegaly. Uro/Perineum: No lesions or abnormalities. Musculoskeletal: BCS = 5/9. Ambulatory x 4, normal gait, normal palpation all 4 limbs. Neurological: Alert and appropriate. No deficits noted. Diagnostic Testing: UA via cysto--USG > 1.050, quiet sediment pH=6.5

RADIOGRAPHIC STUDY OF THE ABDOMEN

AGE

Radiographs of the abdomen in two imaging planes are provided for review.

1 Year, 4 Months

RADIOGRAPHIC FINDINGS

INTERPRETED BY

The surrounding bony structures are within normal limits.

Sebastian Schaub, DVM
Dr. med. vet. DipECVDI

No abnormalities of the extraabdominal soft tissues are noted. The abdominal wall is smooth and thin.

The serosal detail is maintained throughout the peritoneal and retroperitoneal space.

HOSPITAL NAME

The liver is appropriate in position, size and presents uniform opacity.

DPC Veterinary Hospital

The splenic head is in the anticipated position and within normal limits for size and opacity. The splenic body and tail are considered normal for position, size, shape and opacity.

REFERRING VET

Both kidneys are seen and present with normal size, shape, delineation and opacity. The urinary bladder is in its anticipated position. No radiopaque calculi are noted throughout the upper and lower urinary tract.

Ward

The stomach is in its anticipated position and presents normal content.

INVOICE

The small intestinal loops are of even diameter and non-dilated, a small amount of gas is seen within the small intestinal loops and considered within normal limits.

53142

The colon is seen in the expected position and presents with appropriate content.

DATE

- Normal abdomen

7-28-22

RADIOGRAPHIC DIAGNOSIS



PATIENT

Harley Perez

INTERPRETATION OF THE FINDINGS & FURTHER RECOMMENDATIONS

The radiographic study is negative for pathology, rule out feline idiopathic cystitis as possible underlying cause. An abdominal ultrasound examination will be beneficial to rule out structural changes of the urinary bladder, predisposing for reoccurring cystitis.

SPECIES

Feline

BREED

DSH

SEX

NM

AGE

1 Year, 4 Months

INTERPRETED BY

Sebastian Schaub, DVM
Dr. med. vet. DipECVDI

HOSPITAL NAME

DPC Veterinary
Hospital

REFERRING VET

Ward

INVOICE

53142

DATE

7-28-22



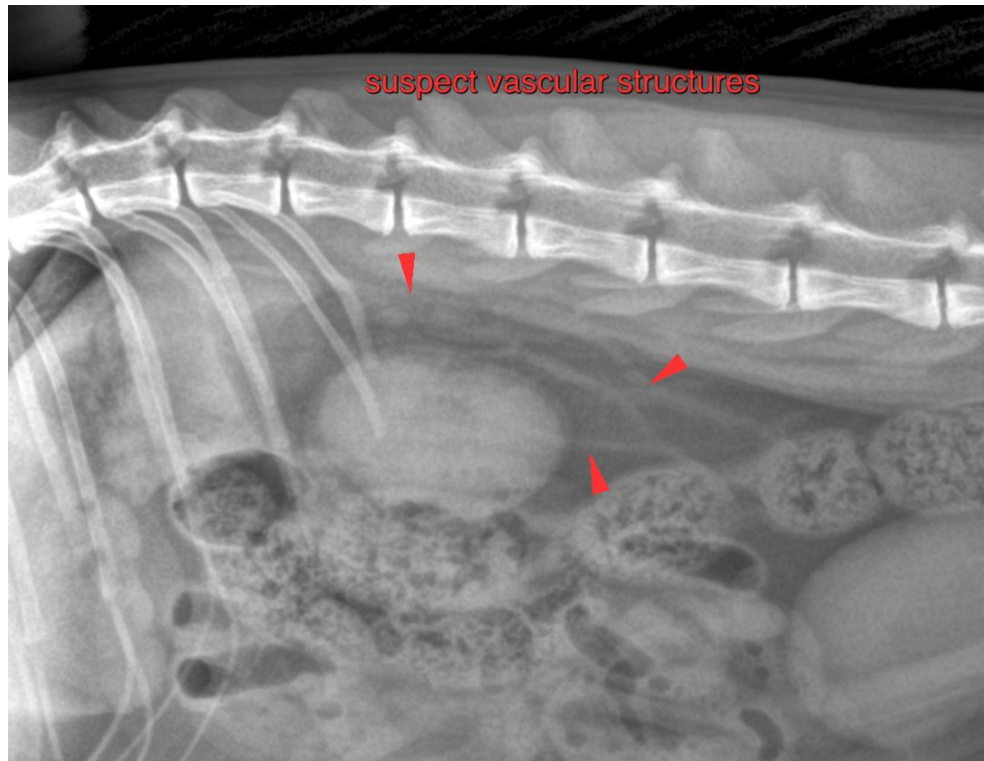

The information and recommendations provided are based on the images presented by the referring veterinarian/sonographer. No evaluation can be communicated regarding pathology that was not visible in the image/video clips provided.

Thank you for this referral. If the clinical or image interpretation does not parallel your findings or if I can be of any further assistance please contact me.

Sebastian Schaub, Sebastian Schaub, DVM, Dr. med. vet. DipECVDI
sebast.schaub@gmail.com