


PATIENT PRESENTING CLINICAL SIGNS

Raven Richardson Raven presents for a consult for a possible upper GI scope/CT. Raven has a history of vomiting/regurgitating since April of this year. Owner reports in November of 2022 he had a mast cell tumor removed grade II. Raven was started on CCNU but was never given the last dose due to him having GI upset. Raven has been Vomiting/regurgitating on and off, the last time that he had an episode was in July 3. Raven was diagnosed at the age of 3 had FCE. Raven is currently on these medications. Raven is currently on Royal Canin GI Low Fat and Hills Low Fat Omeprazole: 30mg X2 a day Reglan: 10mg 1/2am 1/2 in afternoon 1/2pm Prozac: 1/2 in am weaning off Entyce: once a day

SPECIES

Canine

BREED

Boxer

COMPUTED TOMOGRAPHIC STUDY OF THE THORAX AND ABDOMEN

A high resolution pre- and post-contrast CT study of the thorax and a post-contrast CT study of the abdomen are provided for review.

SEX

Neutered Male

COMPUTED TOMOGRAPHIC FINDINGS
Thorax

Multifocal moderate spondylosis formation is seen along the thoracic spine.

AGE

8 Years

The sternal, cranial mediastinal and tracheobronchial lymph nodes are small elongated with a normal short-to-long-axis-ratio is < 0.5, the attenuation and contrast enhancement pattern is uniform and considered within normal limits.

The cardiovascular structures including the pulmonary vasculature are within normal limits.

INTERPRETED BY

 Sebastian Schaub,
 DVM Dr. med. vet.
 DipECVDI

The bronchial tree presents with regular branching and tapers uniformly towards the periphery as expected, the bronchial walls are thin and smooth. The bronchus-to-artery ratio is within normal limits.

The lung parenchyma presents the expected architecture and attenuation behavior.

Small incidental gas pockets are seen within the esophageal lumen, there is no evidence of abnormal dilation.

HOSPITAL NAME

 Critical Vet
 Care/Suncoast Vet

Abdomen

The caudal abdomen is cropped by the field of view.

The serosal fat presents normal attenuation behavior. There is no evidence of peritoneal effusion or peritonitis.

REFERRING VET

Dr. Young

Both kidneys present within normal limits for size, shape and organ architecture. After contrast administration a bilaterally symmetric and uniform nephro- and pyelogram is noted.

INVOICE

44400

The adrenal glands are within normal limits for size, shape and organ architecture.

Both liver and spleen present with normal shape, even surface, uniformly attenuating parenchyma and homogeneous contrast enhancement, unremarkable.

DATE

7/27/23

The pancreas is evenly contoured, the pancreatic parenchyma is homogeneous and presents uniform contrast enhancement.



PATIENT The gastric rugal folds appear mildly swollen. The position, delineation, wall and content of the included parts of the intestinal tract are considered within normal limits.

Raven Richardson

The bony and surrounding soft tissue structures reveal no abnormalities.

SPECIES **COMPUTED TOMOGRAPHIC DIAGNOSIS**

Canine

- Mild prominent gastric rugal folds
- Spondylosis deformans multifocal along the thoracic spine
- No evidence of pulmonary metastatic disease

BREED

Boxer

INTERPRETATION OF THE FINDINGS & FURTHER RECOMMENDATIONS

The mild thickened gastric rugal folds can indicate gastritis. No additional clinically relevant abnormalities are appreciated.

SEX

Neutered Male

AGE

8 Years



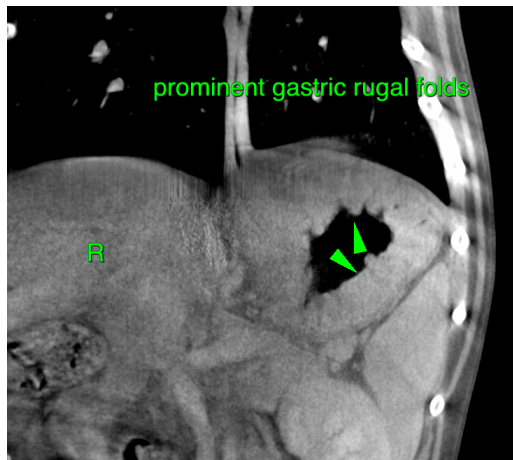

INTERPRETED BY

Sebastian Schaub,
 DVM Dr. med. vet.
 DipECVDI

HOSPITAL NAME

Critical Vet
 Care/Suncoast Vet

The information and recommendations provided are based on the images presented by the referring veterinarian. No evaluation can be communicated regarding pathology that was not visible in the image/video clips provided.

Thank you for this referral. If the clinical or image interpretation does not parallel your findings or if I can be of any further assistance please contact me.

REFERRING VET

Dr. Young

Sebastian Schaub, Sebastian Schaub, DVM, Dr. med. vet. DipECVDI
 sebast.schaub@gmail.com

INVOICE

44400

DATE

7/27/23