



PATIENT PRESENTING CLINICAL SIGNS

Meeko SAFE Team History of Asthma prev. on Flovent, o/ now just using prednisone. Has lost 800gm in last year. Abnormal PE/Chem/CBC/UA Results: Cardiovascular/Respiratory--no murmur or arrhythmia. All lung fields are normal on auscultation except for mild referred oropharyngeal sounds, but there is significant abdominal cmpt to expiration. No unusual nasal discharge. Normal trachea on palpation

SPECIES

Feline **RADIOGRAPHIC STUDY OF THE THORAX**

Radiographs of the thorax in two imaging planes are provided for review.

BREED

RADIOGRAPHIC FINDINGS

DSH

The body condition score is 8/9.

SEX

The thorax has a barrel-chested conformation and the ribs are mildly diverging.

Neutered Male

The extrathoracic soft tissues present homogeneous without abnormalities.

AGE

11

The heart is of normal size and shape, there is no evidence of cardiac chamber enlargement. The aortic arch takes a wide loop cranially and the cranial segment of the descending aorta has an undulating course. The pulmonary vasculature is within normal limits.

The cranial mediastinum presents the expected soft tissue opacity. The mediastinal width is less than twice the width of the vertebral column at the same level.

INTERPRETED BY

Sebastian Schaub,
DVM Dr. med. vet.
DipECVDI

The trachea is normal in diameter and presents the anticipated course. The luminal outline of the trachea is smooth.

A mild increased visibility of the bronchial walls is noted.

HOSPITAL NAME

River Valley VWC

The lung parenchyma presents a generalized increased radiopacity due to an unstructured reticular pattern. the intrapulmonary vascular branching is seen up to the third order lung vessels.

REFERRING VET

Dr. Jennifer Stelfox

The diaphragm is well delineated with even surface and the expected mild cranial bulging of the diaphragmatic cupola.

RADIOGRAPHIC DIAGNOSIS

INVOICE

23583

- Mild bronchial lung pattern with signs of mild air-trapping
- Obesity
- Redundant aortic arch -incidental

INTERPRETATION OF THE FINDINGS & FURTHER RECOMMENDATIONS

DATE

7/20/23



PATIENT Meeko SAFE Team
The increased thoracic volume is indicating air-trapping due to feline bronchial disease – commonly primary viral in origin. The generalized increased radiopacity of the lung field is likely a sequela to the obesity.

SPECIES

Feline

BREED

DSH

SEX

Neutered Male

AGE

11



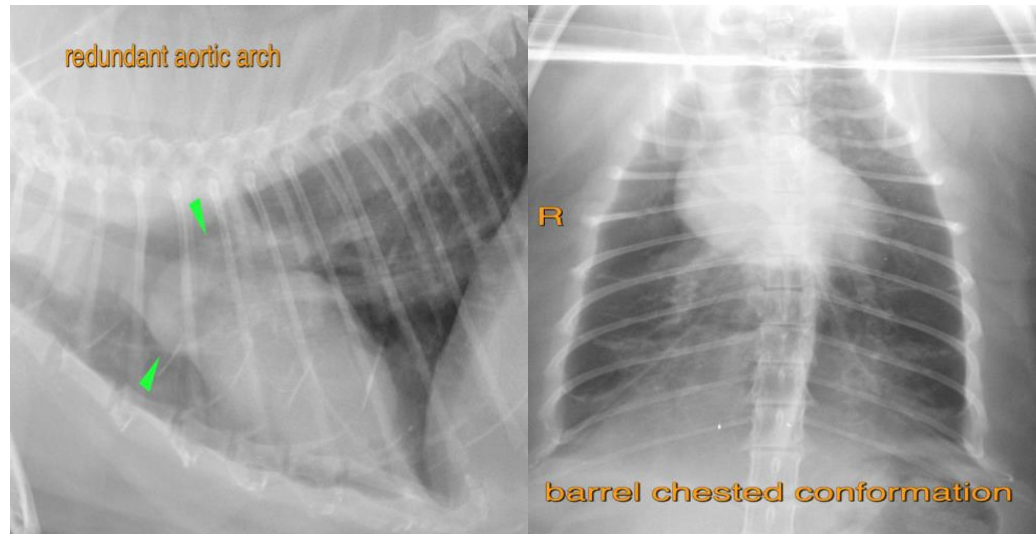

The information and recommendations provided are based on the images presented by the referring veterinarian/sonographer. No evaluation can be communicated regarding pathology that was not visible in the image/video clips provided.

INTERPRETED BY

Sebastian Schaub,
DVM Dr. med. vet.
DipECVDI

Thank you for this referral. If the clinical or image interpretation does not parallel your findings or if I can be of any further assistance please contact me.

Sebastian Schaub, Sebastian Schaub, DVM, Dr. med. vet. DipECVDI
info@sonopath.com

HOSPITAL NAME

River Valley VWC

REFERRING VET

Dr. Jennifer Stelfox

INVOICE

23583

DATE

7/20/23