



**PATIENT**

Cesta Comeau

**PRESENTING CLINICAL SIGNS**

SWOLLEN RIGHT HND PAW  
Abnormal PE/Chem/CBC/UA Results: UNREMARKABLE

**SPECIES**

Canine

**RADIOGRAPHIC STUDY OF THE RIGHT HIND PAW**

Radiographs of the right hind paw are provided for review, including dorsoplantar and oblique projections

**BREED**

German Shepherd

**RADIOGRAPHIC FINDINGS**

The right hind paw presents a generalized mild to moderate diffuse homogeneous subcutaneous soft tissue swelling.

The osseous structures of the right hind paw are within normal limits.

**SEX**

Spayed Female

**RADIOGRAPHIC DIAGNOSIS**

- Circumferential soft tissue swelling right hind paw

**AGE**

6 Years

**INTERPRETATION OF THE FINDINGS & FURTHER RECOMMENDATIONS**

The radiographic study reveals no abnormality, explaining the soft tissue swelling and potentials include trauma, edema (e.g. insect bite), inflammation.

**INTERPRETED BY**

Sebastian Schaub, DVM  
Dr. med. vet. DipECVDI

**HOSPITAL NAME**

St. Catherine's Animal  
Hospital

**REFERRING VET**

Dr. Boctor

**INVOICE**

52961

**DATE**

7-19-22



**PATIENT**

Cesta Comeau

**SPECIES**

Canine

**BREED**

German Shepherd

**SEX**

Spayed Female

**AGE**

6 Years

**INTERPRETED BY**

Sebastian Schaub, DVM  
Dr. med. vet. DipECVDI



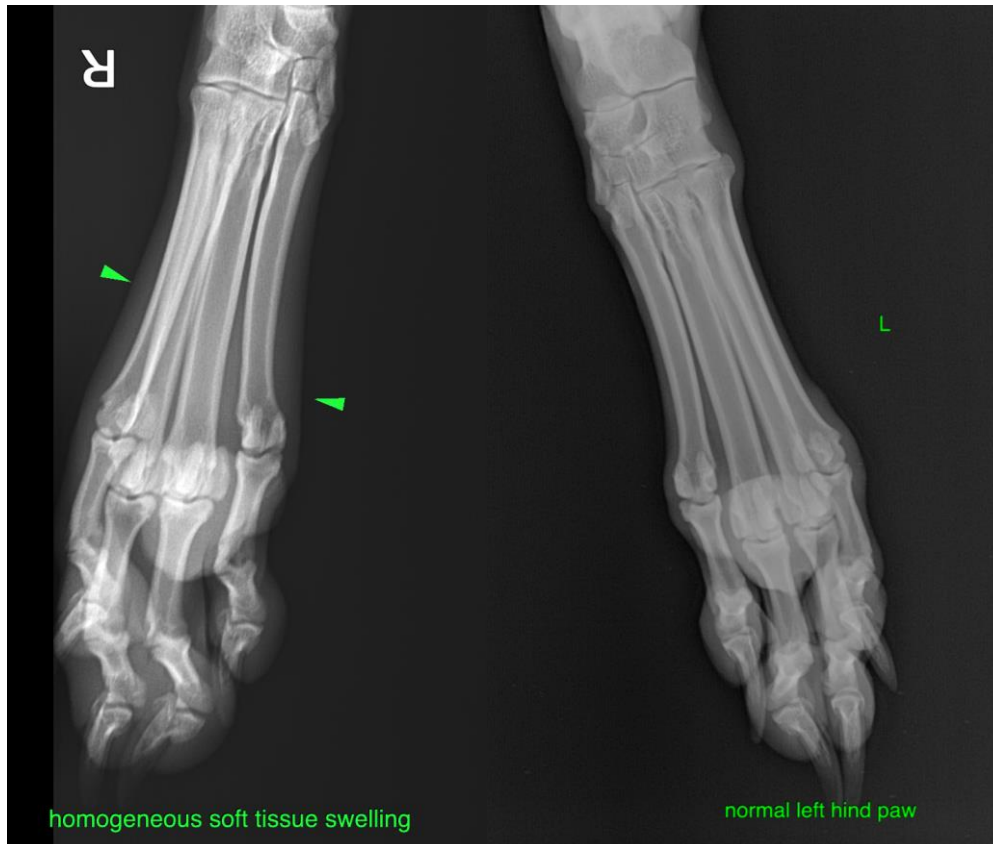

**HOSPITAL NAME**

St. Catherine's Animal  
Hospital

**REFERRING VET**

Dr. Boctor

**INVOICE**

52961

**DATE**

7-19-22

The information and recommendations provided are based on the images presented by the referring veterinarian/sonographer. No evaluation can be communicated regarding pathology that was not visible in the image/video clips provided.

Thank you for this referral. If the clinical or image interpretation does not parallel your findings or if I can be of any further assistance please contact me.

**Sebastian Schaub**, Sebastian Schaub, DVM, Dr. med. vet. DipECVDI  
sebast.schaub@gmail.com