SonoPath Teleradiology
EDUCATIONAL TELECONSULTATION SERVICES™

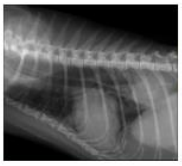
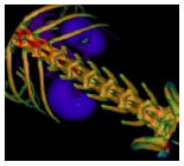
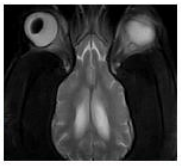

SonoPath.com
1-800-838-4268 info@sonopath.com

PATIENT

Samoa Fallon

SPECIES

Canine

BREED

Siberian Husky

SEX

Male

AGE

10 Months

INTERPRETED BY

Sebastian Schaub, DVM
Dr. med. vet. DipECVDI

HOSPITAL NAME

New Bridge
Veterinary Practice

REFERRING VET

Dr. Abina Glennon

INVOICE

52925

DATE

7-18-22

PRESENTING CLINICAL SIGNS

Abnormal gait

RADIOGRAPHIC STUDY OF THE PELVIS

A ventrodorsal extended view of the pelvis is provided for review.

RADIOGRAPHIC FINDINGS

The osseous and surrounding soft tissue structures of the pelvis are within normal limits. Both coxofemoral joints present smooth osseous margins; mild widening of the joint space of the right coxofemoral joint medially is appreciated. The center of both femoral heads is medial to the dorsal acetabular rim.

RADIOGRAPHIC DIAGNOSIS

- Very mild incongruity of the right coxofemoral joint

INTERPRETATION OF THE FINDINGS & FURTHER RECOMMENDATIONS

The radiographic study of the pelvis presents without significant changes but mild incongruity/laxity of the right coxofemoral joint with questionable clinical relevance. There are no signs for hip dysplasia. In case of strong clinical suspicion for significant laxity of the coxofemoral joint(s) radiographs of the pelvis under general anesthesia are recommended to induce muscle relaxation.

SonoPath Teleradiology

EDUCATIONAL TELECONSULTATION SERVICES™

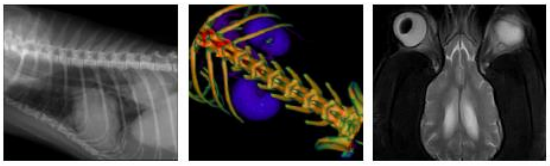

SonoPath.com
1-800-838-4268 info@sonopath.com

PATIENT

Samoa Fallon

SPECIES

Canine

BREED

Siberian Husky

SEX

Male

AGE

10 Months

INTERPRETED BY

Sebastian Schaub, DVM
Dr. med. vet. DipECVDI

HOSPITAL NAME

New Bridge
Veterinary Practice

REFERRING VET

Dr. Abina Glennon

INVOICE

52925

DATE

7-18-22

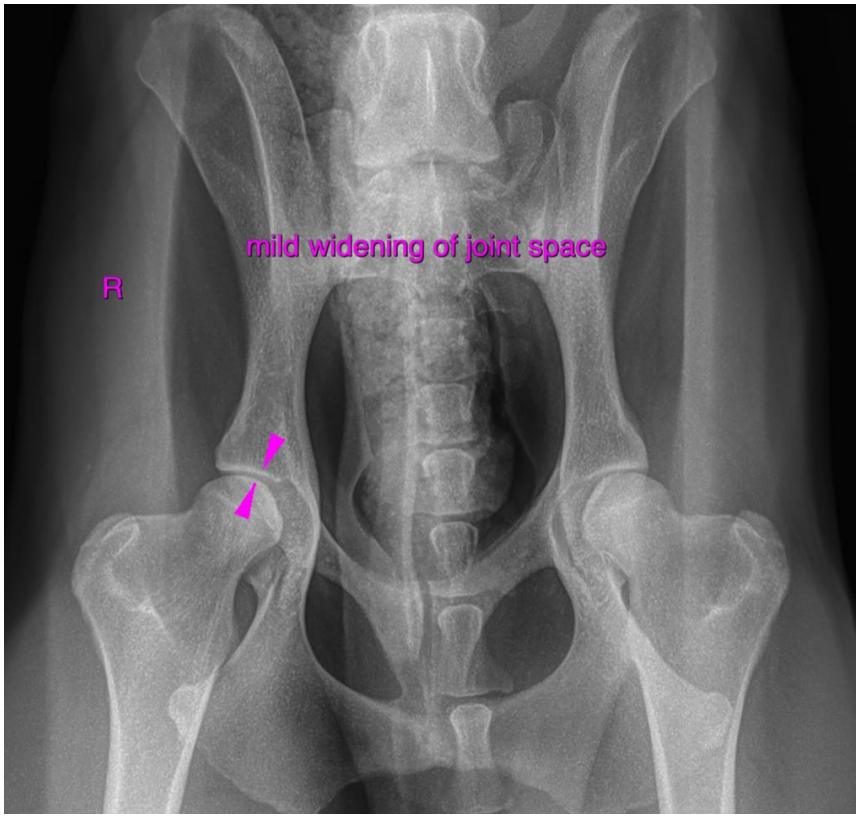

The information and recommendations provided are based on the images presented by the referring veterinarian/sonographer. No evaluation can be communicated regarding pathology that was not visible in the image/video clips provided.

Thank you for this referral. If the clinical or image interpretation does not parallel your findings or if I can be of any further assistance please contact me.

Sebastian Schaub, Sebastian Schaub, DVM, Dr. med. vet. DipECVDI
sebast.schaub@gmail.com