



PATIENT

Dixie Murphy

SPECIES

Canine

BREED

Terrier Mix

SEX

Female Spayed

AGE

7.5Y

WEIGHT

97lbs

INTERPRETED BY

Sebastian Schaub, DVM
Dr. med. vet.
DipECVDI

IMAGING PERFORMED BY

Dr. Abina Glennon

HOSPITAL NAME

New Bridge Veterinary
Practice

REFERRING VET

Dr. Abina Glennon

INVOICE

75287

DATE

6-3-26

PRESENTING CLINICAL SIGNS

Painful neck flexion
Mild lameness right thoracic limb
Grossly over weight
Wears a choke collar

RADIOGRAPHIC STUDY OF THE NECK AND FRONT PAWS

Radiographs of the neck in a lateral view and the front paws in a dorsopalmar view are provided for review.

RADIOGRAPHIC FINDINGS

The radiograph of the neck is moderately rotated. The osseous and surrounding soft tissue structures reveal no overt abnormalities.

The front paws reveal no abnormalities of the osseous and surrounding soft tissue structures.

RADIOGRAPHIC DIAGNOSIS

- Normal appearing cervical spine
- Normal front paws

INTERPRETATION OF THE FINDINGS & FURTHER RECOMMENDATIONS

The radiographic study of the neck and front paws reveals no abnormalities that do explain the front limb lameness. Check the elbow joints as they present signs of degenerative joint disease – test clinically if pain can be elicited by pressure on the medial compartment of the elbow joints, indicative for pathology of the medial coronoid process.



PATIENT

Dixie Murphy

SPECIES

Canine

BREED

Terrier Mix

SEX

Female Spayed

AGE

7.5Y

WEIGHT

97lbs

INTERPRETED BY

Sebastian Schaub, DVM
Dr. med. vet.
DipECVDI

IMAGING PERFORMED BY

Dr. Abina Glennon

HOSPITAL NAME

New Bridge Veterinary
Practice

REFERRING VET

Dr. Abina Glennon

INVOICE

75287

DATE

6-3-26



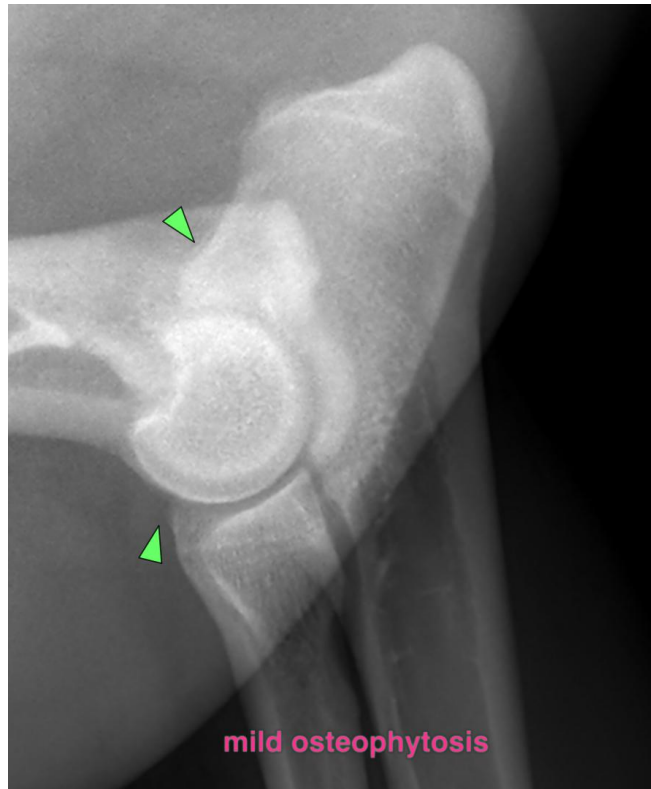

The information and recommendations provided are based on the images presented by the referring veterinarian/sonographer. No evaluation can be communicated regarding pathology that was not visible in the image/video clips provided.

Thank you for this referral. If the clinical or image interpretation does not parallel your findings or if I can be of any further assistance please contact me.

Sebastian Schaub, Sebastian Schaub, DVM, Dr. med. vet. DipECVDI
info@sonopath.com