

**PATIENT PRESENTING CLINICAL SIGNS**

Teddy Suteau Assessment: Sore/swelling on the base of the nail/nail bed on RFL, digit 2, red, swollen, inflamed, has a draining tract with serum oozing out, but no purulent discharge. Palpated for any FB's, cannot feel any stuck in there. Toenail itself looks normal.

SPECIES RADIOGRAPHIC STUDY OF THE FRONT PAWS

Canine Radiographs of the right front paw in two orthogonal imaging planes and the left front paw in a dorsopalmar projection are provided for review.

BREED RADIOGRAPHIC FINDINGS

Poodle The third digit of the right front paw presents a circumferential homogeneous soft tissue swelling – accentuated at the abaxial aspect. The osseous structures of the third digit of the right front paw are within normal limits. The remainder of the osseous and soft tissue structures of the right front paw are within normal limits.

SEX

No abnormalities of the osseous and soft tissue structures of the left front paw are appreciated.

MN**RADIOGRAPHIC DIAGNOSIS**

- Soft tissue swelling third digit right front paw without evidence of osseous involvement

AGE

5

INTERPRETATION OF THE FINDINGS & FURTHER RECOMMENDATIONS**INTERPRETED BY**

The soft tissue swelling of the third digit of the right front paw is not specific, regarding the clinical findings an inflammatory origin is likely (e.g. migrating foreign body, interdigital furunculosis). The odds for neoplastic disease are considered lower. Workup can be complemented by an ultrasound examination of the swelling to screen for foreign material.

Sebastian Schaub, DVM
Dr. med. vet. DipECVDI

HOSPITAL NAME

River Valley
Veterinary Wellness
Clinic

REFERRING VET

Dr. Devashree Pala

INVOICE

58951

DATE

6-21-23



PATIENT

Teddy Suteau

SPECIES

Canine

BREED

Poodle

SEX

MN

AGE

5

INTERPRETED BY

Sebastian Schaub, DVM
Dr. med. vet. DipECVDI

HOSPITAL NAME

River Valley
Veterinary Wellness
Clinic

REFERRING VET

Dr. Devashree Pala

INVOICE

58951

DATE

6-21-23



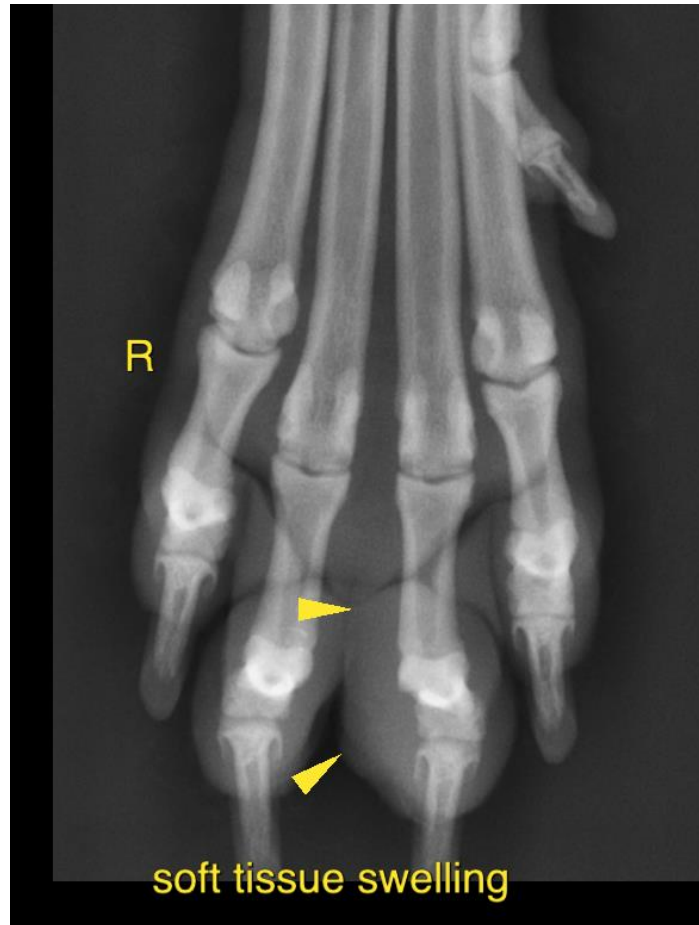

The information and recommendations provided are based on the images presented by the referring veterinarian/sonographer. No evaluation can be communicated regarding pathology that was not visible in the image/video clips provided.

Thank you for this referral. If the clinical or image interpretation does not parallel your findings or if I can be of any further assistance please contact me.

Sebastian Schaub, Sebastian Schaub, DVM, Dr. med. vet. DipECVDI
info@sonopath.com