



**PATIENT PRESENTING CLINICAL SIGNS**

**Midnight Montinard** Shaking and limping in both hind legs for the past few months. NSAIDS has been helping pet for the past week.

**SPECIES** History of kennel cough/ pneumonia, partially responded to doxycycline in August of 2022. Great improvement with baytril in March of 2023. O then noticed hacking symptoms again in June of 2023.  
**Canine** Abnormal PE/Chem/CBC/UA Results: In January of 2023, bloodwork was within normal limits.

**RADIOGRAPHIC STUDY OF THE THORAX & PELVIS**

**BREED** Radiographs of the thorax in three imaging planes and the pelvis in two orthogonal imaging planes are provided for review.

**Husky Mix**

**RADIOGRAPHIC FINDINGS**

Thorax

**SEX** The surrounding bony structures are within normal limits.

**Female Spayed** The extrathoracic soft tissues present homogeneous without abnormalities.

**AGE** The heart is of normal size and shape, there is no evidence of cardiac chamber or vascular enlargement. The pulmonary vasculature is within normal limits.

**1 Year** The cranial mediastinum presents the expected soft tissue opacity. The mediastinal width is less than twice the width of the vertebral column at the same level.

**INTERPRETED BY**

The trachea is normal in diameter and presents the anticipated course. The luminal outline of the trachea is smooth.

Sebastian Schaub, DVM  
 Dr. med. vet. DipECVDI

A mild increased visibility of the bronchial walls is appreciated.

**HOSPITAL NAME**

The lung parenchyma presents the expected architecture and opacity; the intrapulmonary vascular branching is seen up to the third order lung vessels.

Denville Animal Hospital

The diaphragm is well delineated with even surface and the expected mild cranial bulging of the diaphragmatic cupola.

Pelvis

**REFERRING VET**

The spinous process of S1 is not fused with the spinous process of S2.

Doctor Reddy

The osseous and surrounding soft tissue structures of the pelvis are within normal limits. The periarticular bones of the right coxofemoral joint present mild osteophyte new bone formation. The sclerosis along the cranial lateral acetabular rim is laterally widened. The joint space of the right coxofemoral joint is widened and mildly incongruent.

**INVOICE**

58918

**RADIOGRAPHIC DIAGNOSIS**

- Mild bronchial lung pattern
- Mild degenerative osteoarthritis right coxofemoral joint, due to hip dysplasia
- Lumbosacral transitional vertebra, Type I

**DATE**

6-20-23



**PATIENT INTERPRETATION OF THE FINDINGS & FURTHER RECOMMENDATIONS**

Midnight Montinard

The bronchial lung pattern is suggestive for bronchitis and primary inflammatory non-infectious causes – such as lymphocytic plasmocytic, eosinophilic, mixed – and infectious causes (e.g. viral, bacterial, parasitic) need to be considered. As the patient is a Huskey mix, there might be an increased risk for eosinophilic bronchopneumopathy. Bronchoscopy including BAL can be used as advanced diagnostic tool.

**SPECIES**

Canine

The clinical relevance of the findings of the mild hip dysplasia of the right coxofemoral joint is unclear.

**BREED**

Husky Mix

**SEX**

Female Spayed

**AGE**

1 Year

**INTERPRETED BY**

Sebastian Schaub, DVM  
Dr. med. vet. DipECVDI

**HOSPITAL NAME**

Denville Animal  
Hospital

**REFERRING VET**

Doctor Reddy

**INVOICE**

58918

**DATE**

6-20-23





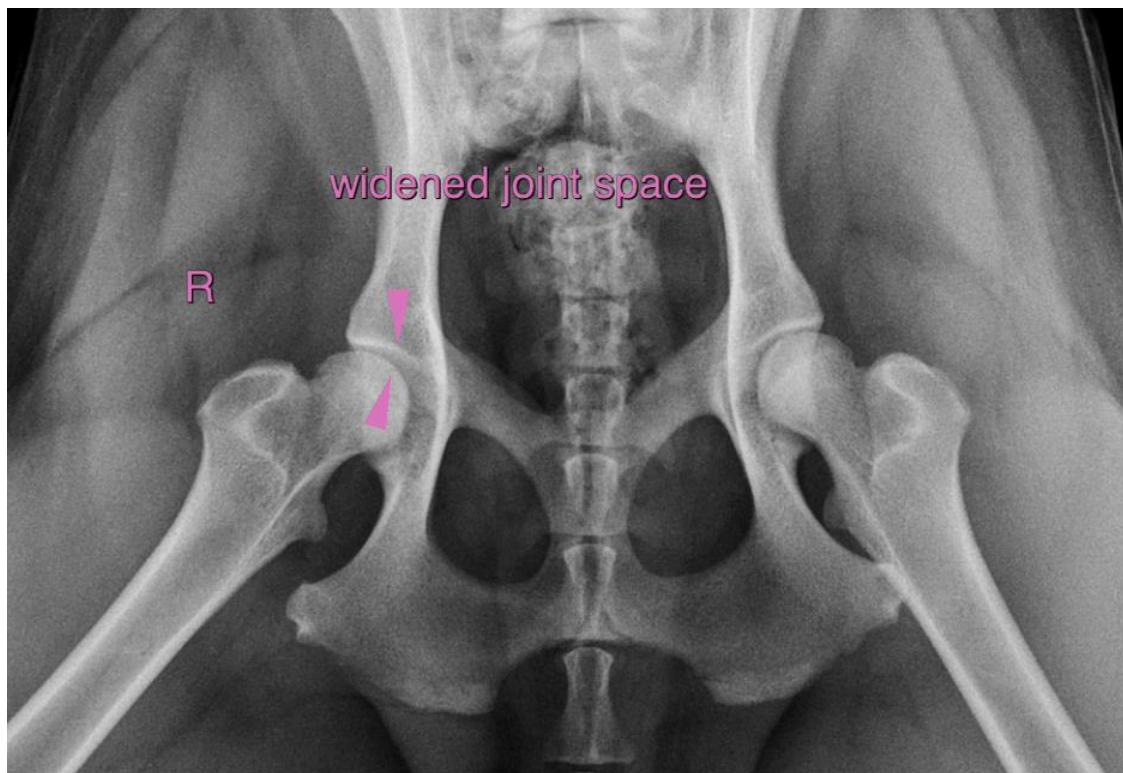

**PATIENT**

Midnight Montinard

**SPECIES**

Canine

**BREED**

Husky Mix

**SEX**

Female Spayed

**AGE**

1 Year

**INTERPRETED BY**

Sebastian Schaub, DVM  
Dr. med. vet. DipECVDI



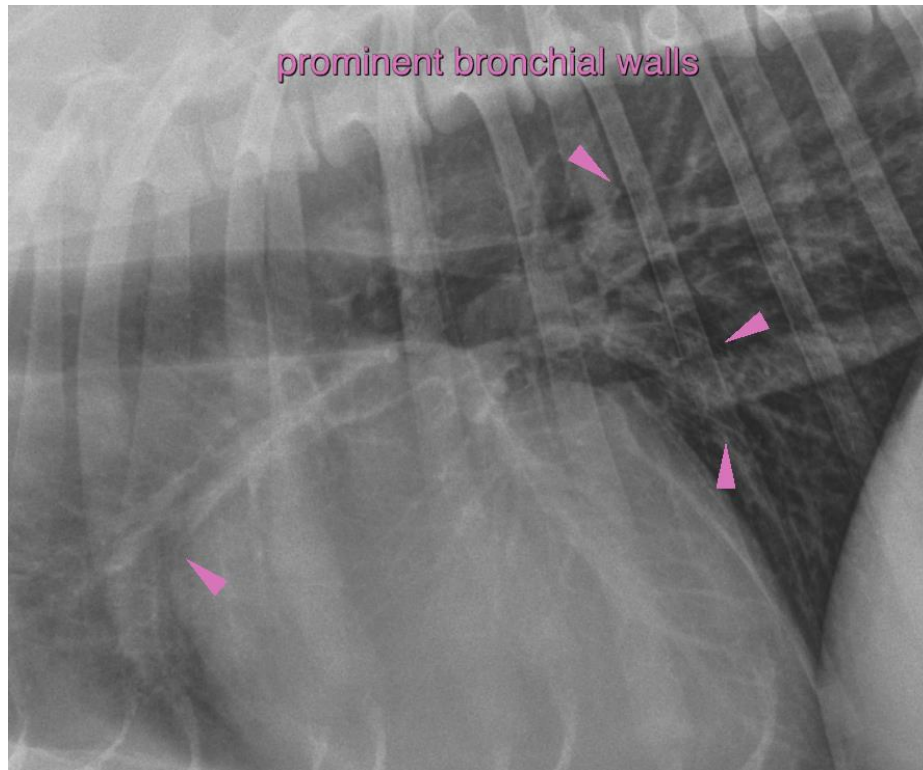

**HOSPITAL NAME**

Denville Animal  
Hospital

The information and recommendations provided are based on the images presented by the referring veterinarian/sonographer. No evaluation can be communicated regarding pathology that was not visible in the image/video clips provided.

Thank you for this referral. If the clinical or image interpretation does not parallel your findings or if I can be of any further assistance please contact me.

**REFERRING VET**

Doctor Reddy

**Sebastian Schaub**, Sebastian Schaub, DVM, Dr. med. vet. DipECVDI  
[info@sonopath.com](mailto:info@sonopath.com)

**INVOICE**

58918

**DATE**

6-20-23