



**PATIENT PRESENTING CLINICAL SIGNS**

Jake Gallo jake gallo- STAT please! 2 yr old dsha- presented for acute lethargy. hr=180, bp203/132, and 169/98, 219/132. rr/re wnl. temp wnl. has been fine up until this afternoon. normal auscultation, probnp is pending at this time. chem is normal. cbc on inhouse analyzer is sl low at 4k. all else is wnl. \*\*update on hx - the BNP was normal for this kitty, and that he may have eaten some of a Hydrangea plant....aspcapoisson shows that can cause mild GI signs, found some vomitus in the house

**SPECIES**

Feline

**RADIOGRAPHIC STUDY OF THE THORAX & ABDOMEN**

An overview study including the thorax and abdomen in three imaging planes is provided for review.

**BREED**

DSH

**RADIOGRAPHIC FINDINGS**

The body condition score is 7/9.

**SEX**

Male Neutered

Thorax

The surrounding bony structures are within normal limits.

The extrathoracic soft tissues present homogeneous without abnormalities.

**AGE**

2 Years

The heart is of normal size and shape, there is no evidence of cardiac chamber or vascular enlargement. The pulmonary vasculature is within normal limits.

The trachea is normal in diameter and presents the anticipated course. The luminal outline of the trachea is smooth.

**INTERPRETED BY**

The bronchial tree presents with thin walls and tapers uniformly towards the periphery as expected.

The lung parenchyma presents the expected architecture and opacity; the intrapulmonary vascular branching is seen up to the third order lung vessels.

The diaphragm is well delineated with even surface and the expected mild cranial bulging of the diaphragmatic cupola.

Abdomen

The surrounding bony structures are within normal limits.

**REFERRING VET**

Marcela Salas

No abnormalities of the extraabdominal soft tissues are noted. The abdominal wall is smooth and thin.

The serosal detail is maintained throughout the peritoneal and retroperitoneal space.

The liver is appropriate in position, size and presents uniform opacity.

**INVOICE**

The splenic head is in the anticipated position and within normal limits for size and opacity.

58875

Both kidneys are seen and present with normal size, shape, delineation and opacity. The urinary bladder is in its anticipated position. No radiopaque calculi are noted throughout the upper and lower urinary tract.

**DATE**

6-19-23

The stomach is in its anticipated position and is empty but a small amount of gas and fluid.

In the right caudal abdomen, multiple mild dilated small intestinal loops are present, containing fluid and mild striated soft tissue material. The remainder of the small intestinal tract non-dilated and contain a small amount of gas.

Sebastian Schaub, DVM  
Dr. med. vet. DipECVDI

**HOSPITAL NAME**

Tenafly Vet Center



**PATIENT** The colon is seen in the expected position and presents with appropriate content.

Jake Gallo

**RADIOGRAPHIC DIAGNOSIS**

- Segmental mild dilation of the small intestinal tract
- Normal thorax

**SPECIES**

Feline

**INTERPRETATION OF THE FINDINGS & FURTHER RECOMMENDATIONS**

**BREED**

DSH

The segmental dilation of the gastrointestinal tract can be caused by enteritis and segmental hypomotility. However, given the focal fluid pattern and mild striated appearance, foreign material such as grass or trichobezoar passing the intestinal tract and causing (sub)ileus are a consideration. If clinical signs are refractory to therapy, recommend follow up radiographs or a complete abdominal ultrasound examination.

**SEX**

Male Neutered

**AGE**

2 Years

**INTERPRETED BY**

Sebastian Schaub, DVM  
Dr. med. vet. DipECVDI

**HOSPITAL NAME**

Tenafly Vet Center

**REFERRING VET**

Marcela Salas

**INVOICE**

58875

**DATE**

6-19-23





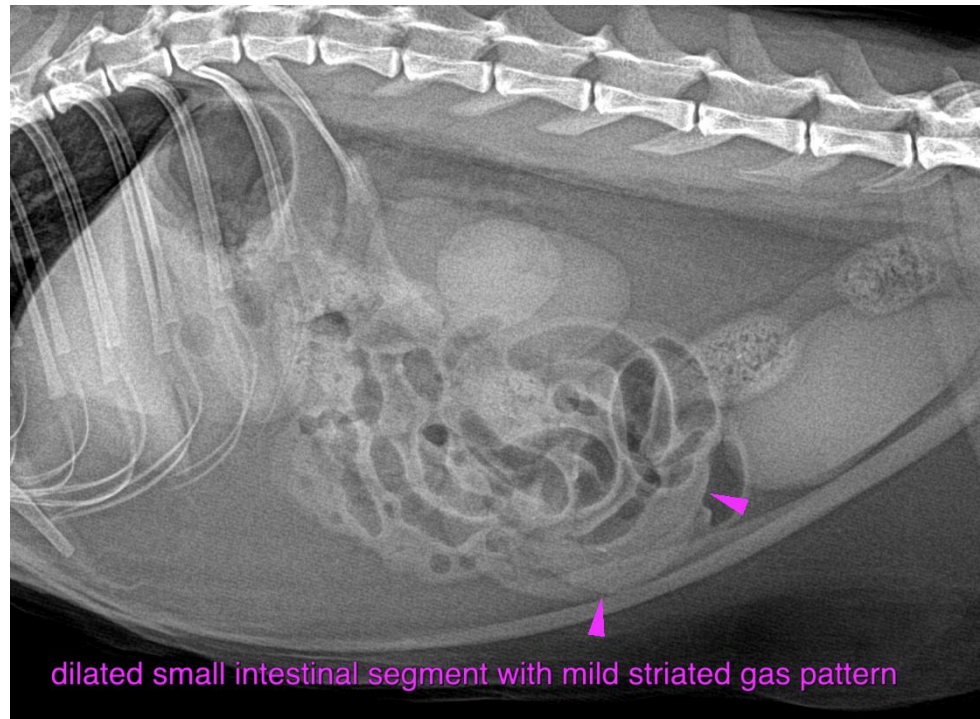

**PATIENT** The information and recommendations provided are based on the images presented by the referring veterinarian/sonographer. No evaluation can be communicated regarding pathology that was not visible in the image/video clips provided.

Jake Gallo

Thank you for this referral. If the clinical or image interpretation does not parallel your findings or if I can be of any further assistance please contact me.

**SPECIES**

Feline

**Sebastian Schaub**, Sebastian Schaub, DVM, Dr. med. vet. DipECVDI  
[info@sonopath.com](mailto:info@sonopath.com)

**BREED**

DSH

**SEX**

Male Neutered

**AGE**

2 Years

**INTERPRETED BY**

Sebastian Schaub, DVM  
Dr. med. vet. DipECVDI

**HOSPITAL NAME**

Tenafly Vet Center

**REFERRING VET**

Marcela Salas

**INVOICE**

58875

**DATE**

6-19-23