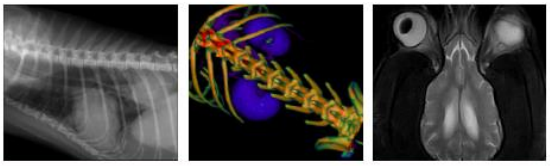

SonoPath.com
1-800-838-4268 info@sonopath.com

PATIENT

Zoe Gillies

SPECIES

Canine

BREED

Rottweiler

SEX

Spayed Female

AGE

9.5 Years

INTERPRETED BY

Sebastian Schaub, DVM
Dr. med. vet. DipECVDI

HOSPITAL NAME

Countryside Animal Clinic

REFERRING VET

Kristina F Cox

INVOICE

52503

DATE

6-17-22

PRESENTING CLINICAL SIGNS

Acute onset of pain in left front leg
Abnormal PE/Chem/CBC/UA Results: None

RADIOGRAPHIC STUDY OF THE SHOULDER JOINTS

Radiographs of the shoulder joints in two imaging planes are provided for review. Radiographs are provided in JPEG file format.

RADIOGRAPHIC FINDINGS

At the cranial aspect of the major tubercle of the right humerus, an irregular mineralized body is appreciated. The periarticular bones of the right shoulder joint present mild osteophyte new bone formation.

The left shoulder joint is superimposed on the cranioventral aspect of the thorax in the lateral view, the osseous margins appear smooth.

RADIOGRAPHIC DIAGNOSIS

- Suspect calcifying tendinopathy right supraspinatus muscle
- Mild degenerative osteoarthrosis right shoulder joint

INTERPRETATION OF THE FINDINGS & FURTHER RECOMMENDATIONS

The right shoulder joint presents with evidence of mild degenerative joint disease and calcifying tendinopathy of the right supraspinatus muscle. The clinical relevance of the findings is unclear as lameness is originating from the left front limb.

No abnormalities of the left shoulder joint are appreciated.

SonoPath Teleradiology

EDUCATIONAL TELECONSULTATION SERVICES™

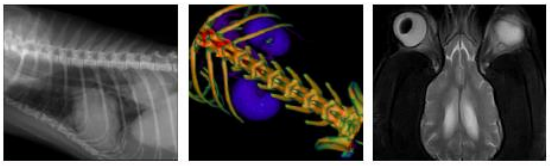

SonoPath.com
1-800-838-4268 info@sonopath.com

PATIENT

Zoe Gillies

SPECIES

Canine

BREED

Rottweiler

SEX

Spayed Female

AGE

9.5 Years

INTERPRETED BY

Sebastian Schaub, DVM
Dr. med. vet. DipECVDI

HOSPITAL NAME

Countryside Animal Clinic

REFERRING VET

Kristina F Cox

INVOICE

52503

DATE

6-17-22

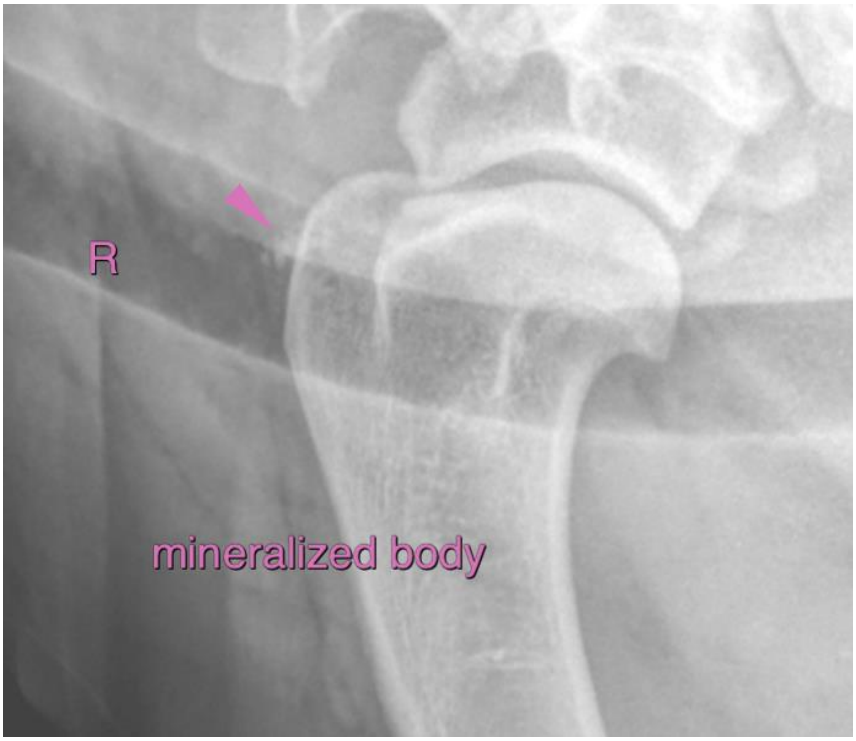

The information and recommendations provided are based on the images presented by the referring veterinarian/sonographer. No evaluation can be communicated regarding pathology that was not visible in the image/video clips provided.

Thank you for this referral. If the clinical or image interpretation does not parallel your findings or if I can be of any further assistance please contact me.

Sebastian Schaub, Sebastian Schaub, DVM, Dr. med. vet. DipECVDI
sebast.schaub@gmail.com