



PATIENT

Versace Baines

PRESENTING CLINICAL SIGNS

9.2y mn vaccinated, VERY shy, Yorkie. Owner reports 1 month intermittent "gagging" sound. Otherwise happy and BAR. DX pancreatitis January this year (resolved) although , he remains very food sensitive

SPECIES

Canine

RADIOGRAPHIC STUDY OF THE NECK

Radiographs of the neck in two imaging planes are provided for review.

BREED

Yorkie

RADIOGRAPHIC FINDINGS

Assessment of the cervical spine is limited by moderate rotation in the lateral view; no abnormalities of the cervical spine in the VD view are appreciated.

Mild mineralization of the laryngeal cartilages is appreciated. The trachea presents the anticipated course and presents smooth luminal margins. A thin soft tissue membrane is mildly bulging ventrally into the tracheal lumen.

SEX

MN

The soft tissue structures of the neck are within normal limits.

AGE

9 Years

RADIOGRAPHIC DIAGNOSIS

- Normal neck

INTERPRETED BY

Sebastian Schaub, DVM
Dr. med. vet. DipECVDI

INTERPRETATION OF THE FINDINGS & FURTHER RECOMMENDATIONS

The radiographic study of the neck presents without significant abnormalities. The thin tracheal soft tissue membrane is suggestive for redundant tracheal membrane with questionable clinical relevance.

HOSPITAL NAME

DPC Veterinary Hospital

REFERRING VET

Rivera

INVOICE

52430

DATE

6-13-22

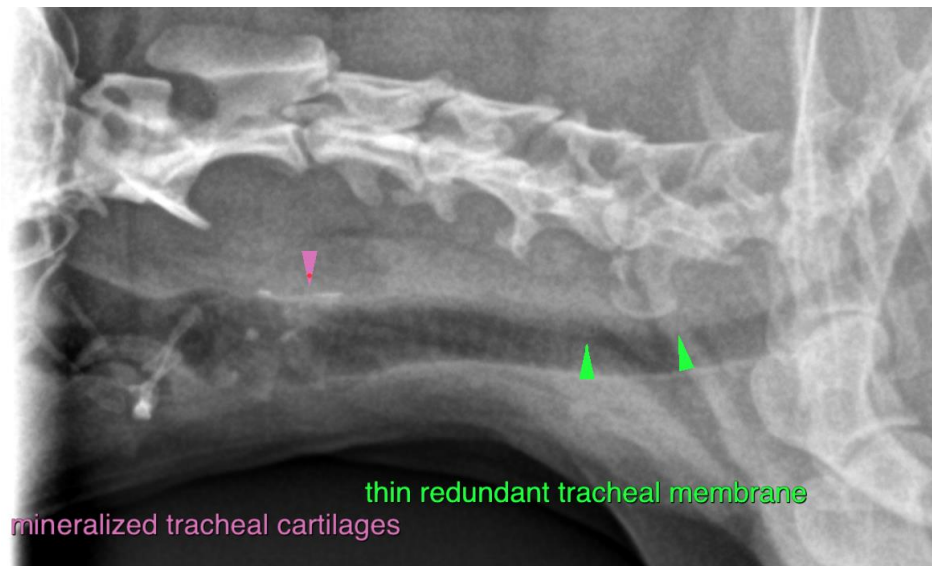



PATIENT

Versace Baines

The information and recommendations provided are based on the images presented by the referring veterinarian/sonographer. No evaluation can be communicated regarding pathology that was not visible in the image/video clips provided.

SPECIES

Canine

Thank you for this referral. If the clinical or image interpretation does not parallel your findings or if I can be of any further assistance please contact me.

BREED

Yorkie

Sebastian Schaub, Sebastian Schaub, DVM, Dr. med. vet. DipECVDI
sebast.schaub@gmail.com

SEX

MN

AGE

9 Years

INTERPRETED BY

Sebastian Schaub, DVM
Dr. med. vet. DipECVDI

HOSPITAL NAME

DPC Veterinary
Hospital

REFERRING VET

Rivera

INVOICE

52430

DATE

6-13-22