



PATIENT

Steven Walker

SPECIES

Canine

BREED

Lab X

SEX

Male

AGE

1Y

WEIGHT

36.4

INTERPRETED BY

Sebastian Schaub, DVM
Dr. med. vet.
DipECVDI

IMAGING PERFORMED BY

Technician

HOSPITAL NAME

Bay City Animal
Hospital

REFERRING VET

Hawlinston Lima

INVOICE

75228

DATE

6-1-26

PRESENTING CLINICAL SIGNS

Lyme positive- 5/8/2026
On doxycycline (100mg) two tablets, twice daily for 28 days

RADIOGRAPHIC STUDY OF THE RIGHT ELBOW JOINT

Radiographs of the right elbow joint in two orthogonal image planes are provided for review.

RADIOGRAPHIC FINDINGS

The periarticular bones of the right elbow joint present smooth margins. The contour of the medial coronoid process of the right elbow joint is well-defined and has a homogeneous density. The surrounding soft tissue structures of the right elbow joint reveals no abnormalities.

RADIOGRAPHIC DIAGNOSIS

- Normal right elbow joint

INTERPRETATION OF THE FINDINGS & FURTHER RECOMMENDATIONS

The radiographic study of the right elbow joint reveals no abnormalities; there are no signs of elbow dysplasia.





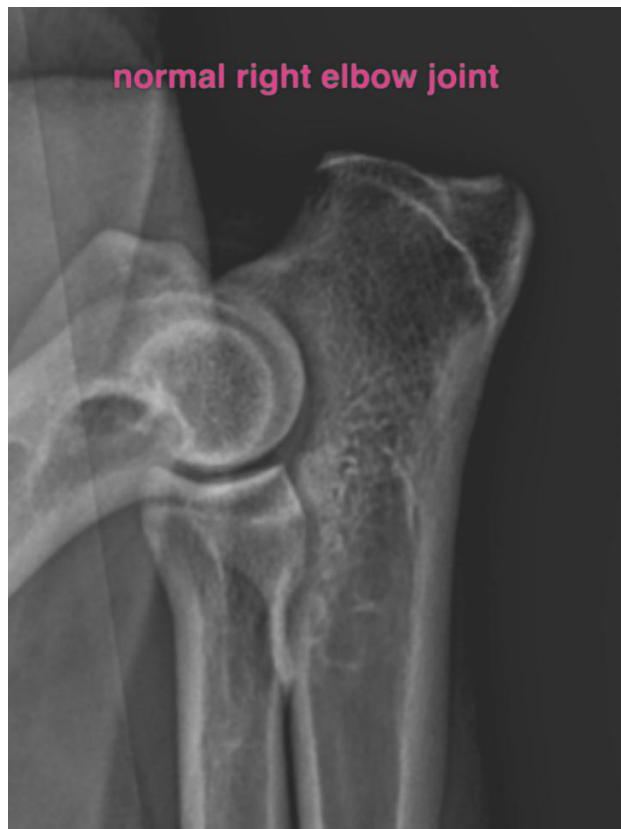

PATIENT

Steven Walker

SPECIES

Canine

BREED

Lab X

SEX

Male

AGE

1Y

WEIGHT

36.4

INTERPRETED BY

Sebastian Schaub, DVM
Dr. med. vet.
DipECVDI

IMAGING PERFORMED BY

Technician

HOSPITAL NAME

Bay City Animal
Hospital

REFERRING VET

Hawlinston Lima

INVOICE

75228

DATE

6-1-26

The information and recommendations provided are based on the images presented by the referring veterinarian/sonographer. No evaluation can be communicated regarding pathology that was not visible in the image/video clips provided.

Thank you for this referral. If the clinical or image interpretation does not parallel your findings or if I can be of any further assistance please contact me.

Sebastian Schaub, Sebastian Schaub, DVM, Dr. med. vet. DipECVDI
info@sonopath.com