



PATIENT PRESENTING CLINICAL SIGNS

Lily Gatchalian seems in pain today o/w fine hunched back pe--obese mild cervical and thoracic pain upon palpation ,swollen arthritic stifles from chronic mpl r/o disc and djd

SPECIES RADIOGRAPHIC STUDY OF THE CERVICAL SPINE & PELVIS

Canine Radiographs of the cervical spine and the pelvis in two orthogonal imaging planes are provided for review.

RADIOGRAPHIC FINDINGS

BREED The body condition score is 8/9.

Pug The intervertebral disc space C3/C4 is mildly narrowed in the VD view. The remainder of the osseous and surrounding soft tissue structures of the neck are within normal limits.

SEX The vertebral endplates L7/S1 present mild ventral spondylosis formation. Both coxofemoral joints present moderate osteophyte new bone formation. The joint space of the coxofemoral joints is incongruent.
Female Spayed

RADIOGRAPHIC DIAGNOSIS

- AGE**
- Possible discopathy C3/C4
 - Mild to moderate degenerative osteoarthritis coxofemoral joints bilaterally
 - Spondylosis deformans L7/S1
 - Obesity

INTERPRETED BY

Sebastian Schaub, DVM
Dr. med. vet. DipECVDI

INTERPRETATION OF THE FINDINGS & FURTHER RECOMMENDATIONS

The narrowed intervertebral disc space C3/C4 can indicate discopathy that might or might not be associated with compressive myelopathy as source for the pain.

HOSPITAL NAME

Tenafly Vet Center

REFERRING VET

Ohad Barnea

INVOICE

58199

DATE

5-9-23



PATIENT

Lily Gatchalian

SPECIES

Canine

BREED

Pug

SEX

Female Spayed

AGE

9 Years

INTERPRETED BY

Sebastian Schaub, DVM
Dr. med. vet. DipECVDI

HOSPITAL NAME

Tenafly Vet Center

REFERRING VET

Ohad Barnea

INVOICE

58199

DATE

5-9-23





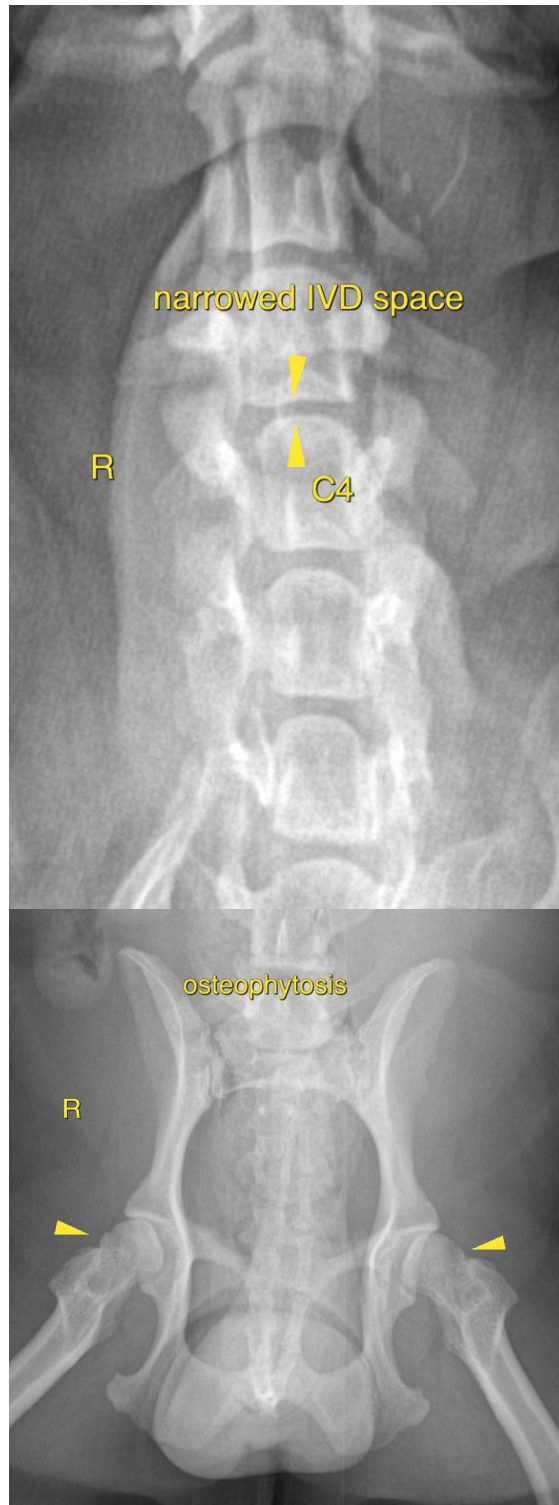

PATIENT

Lily Gatchalian

The information and recommendations provided are based on the images presented by the referring veterinarian/sonographer. No evaluation can be communicated regarding pathology that was not visible in the image/video clips provided.

SPECIES

Canine

Thank you for this referral. If the clinical or image interpretation does not parallel your findings or if I can be of any further assistance please contact me.

Sebastian Schaub, Sebastian Schaub, DVM, Dr. med. vet. DipECVDI
sebast.schaub@gmail.com

BREED

Pug

SEX

Female Spayed

AGE

9 Years

INTERPRETED BY

Sebastian Schaub, DVM
Dr. med. vet. DipECVDI

HOSPITAL NAME

Tenafly Vet Center

REFERRING VET

Ohad Barnea

INVOICE

58199

DATE

5-9-23