



PATIENT

Hank Padula

PRESENTING CLINICAL SIGNS

Left foreleg lameness, intermittent non-weight bearing x 24 hours. Painful at #5 (toe) and +/- carpus.

SPECIES

Canine

RADIOGRAPHIC STUDY OF THE LEFT FRONT PAW

Radiographs of left front paw in orthogonal imaging planes are provided for review.

BREED

Goldendoodle

RADIOGRAPHIC FINDINGS

The soft tissues at the dorsal and lateral/medial aspect of the left carpal joint are mildly prominent.

The osseous and surrounding soft tissue structures of the left front paw present without abnormalities.

SEX

M

RADIOGRAPHIC DIAGNOSIS

- Equivocal periarticular soft tissue swelling left carpal joint
- Normal left front paw

AGE

1 Year

INTERPRETATION OF THE FINDINGS & FURTHER RECOMMENDATIONS

The radiographic study of the left front paw presents no specific abnormality, explaining the lameness. There is no evidence of fracture. Check if a soft tissue swelling can be appreciated level with the left carpal joint, e.g. inflammatory or traumatic in origin.

INTERPRETED BY

Sebastian Schaub, DVM
Dr. med. vet. DipECVDI

HOSPITAL NAME

Four Corners
Veterinary Practice

REFERRING VET

Gregory Roccaro

INVOICE

51943

DATE

5-5-22



PATIENT

Hank Padula

SPECIES

Canine

BREED

Goldendoodle

SEX

M

AGE

1 Year

INTERPRETED BY

Sebastian Schaub, DVM
Dr. med. vet. DipECVDI

HOSPITAL NAME

Four Corners
Veterinary Practice

REFERRING VET

Gregory Roccaro

INVOICE

51943

DATE

5-5-22



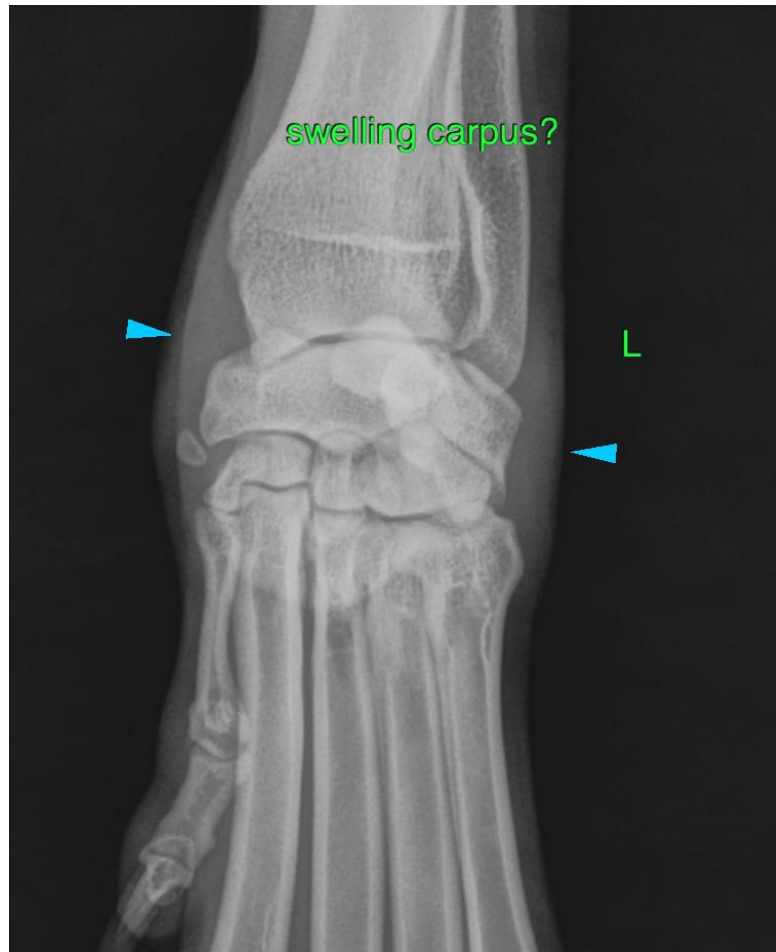

The information and recommendations provided are based on the images presented by the referring veterinarian/sonographer. No evaluation can be communicated regarding pathology that was not visible in the image/video clips provided.

Thank you for this referral. If the clinical or image interpretation does not parallel your findings or if I can be of any further assistance please contact me.

Sebastian Schaub, Sebastian Schaub, DVM, Dr. med. vet. DipECVDI
sebast.schaub@gmail.com