



## PATIENT

River Tattersal

## SPECIES

Canine

## BREED

Collie/Aussie Shepherd

## SEX

Neutered Male

## AGE

4

## WEIGHT

25

## INTERPRETED BY

Sebastian Schaub, DVM  
Dr. med. vet. DipECVDI

## IMAGING PERFORMED BY

Dr. Eamon

## HOSPITAL NAME

Belconnen Veterinary  
Centre

## REFERRING VET

Dr. Eamon

## INVOICE

16299

## DATE

05/15/26

## PRESENTING CLINICAL SIGNS

Reluctant to walk day after vigorous exercise

Abnormal PE/Chem/CBC/UA Results: cbc/chem/crp pending

## COMPUTED TOMOGRAPHIC STUDY OF THE SKULL, THORAX AND ABDOMEN

A pre- and post-contrast CT study of the lumbar spine is provided for review.

## COMPUTED TOMOGRAPHIC FINDINGS

The osseous and soft tissue structures of the lumbar spine reveal no abnormalities. The dural tube presents the expected diameter and attenuation behavior throughout; no pathological contrast uptake is appreciated.

The surrounding soft tissue structures of the lumbar spine are unremarkable.

## COMPUTED TOMOGRAPHIC DIAGNOSIS

- Normal lumbar spine

## INTERPRETATION OF THE FINDINGS & FURTHER RECOMMENDATIONS

The CT study reveals no abnormalities of the lumbar spine – there is no evidence of extradural myelocompression.



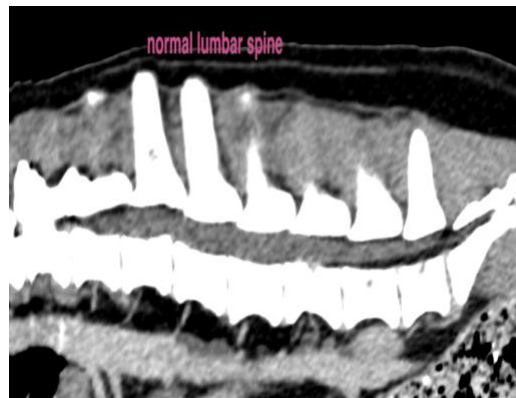

The information and recommendations provided are based on the images presented by the referring veterinarian/sonographer. No evaluation can be communicated regarding pathology that was not visible in the image/video clips provided.

Thank you for this referral. If the clinical or image interpretation does not parallel your findings or if I can be of any further assistance please contact me.

Sebastian Schaub, DVM, Dr. med. vet. DipECVDI  
[info@sonopath.com](mailto:info@sonopath.com)