



**PATIENT PRESENTING CLINICAL SIGNS**

Isabella Raneri Right pelvic limb lameness. Minimally weight bearing. evaluation of entire limb ideal. No specific pain response

**SPECIES RADIOGRAPHIC STUDY OF THE TARSAL JOINTS**

Canine Radiographs of the tarsal joints in two orthogonal imaging planes are provided for review.

**RADIOGRAPHIC FINDINGS**

**BREED** A moderate circumferential, homogeneous soft tissue swelling is seen level with the tibiotarsal joint. Very mild osteophyte new bone formation is seen along the dorsal aspect of the osseous structures of the right tarsal joint.

Chihuahua Mix

The dorsoplantar projections of the left tarsal joint are moderately rotated – no abnormalities of the osseous and soft tissue structures are appreciated.

**SEX RADIOGRAPHIC DIAGNOSIS**

FS

- Articular swelling right tibiotarsal joint

**AGE INTERPRETATION OF THE FINDINGS & FURTHER RECOMMENDATIONS**

5 Years The swelling level with the right tarsal joint can be a sequela to preceding trauma – no osseous changes are appreciated by radiography – ,inflammation or unlikely neoplasia. Recommend thorough clinical evaluation of the right tarsal joint to rule out instability or crepitus.

**INTERPRETED BY**

Sebastian Schaub, DVM  
Dr. med. vet. DipECVDI

**HOSPITAL NAME**

DTLAvets

**REFERRING VET**

Dr. Montoya

**INVOICE**

57594

**DATE**

4-3-23





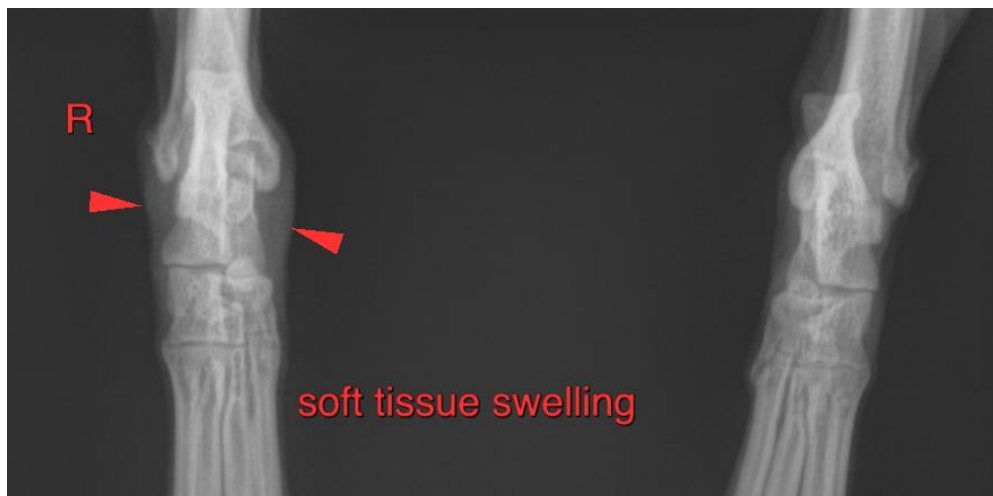

**PATIENT**

Isabella Raneri

**SPECIES**

Canine

**BREED**

Chihuahua Mix

**SEX**

FS

**AGE**

5 Years

**INTERPRETED BY**

Sebastian Schaub, DVM  
Dr. med. vet. DipECVDI



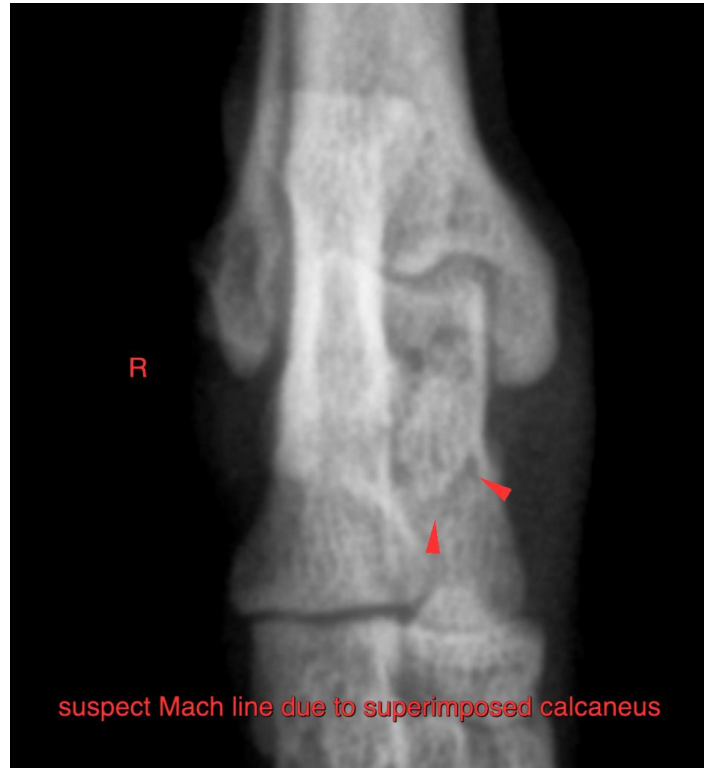

**HOSPITAL NAME**

DTLAvets

**REFERRING VET**

Dr. Montoya

The information and recommendations provided are based on the images presented by the referring veterinarian/sonographer. No evaluation can be communicated regarding pathology that was not visible in the image/video clips provided.

Thank you for this referral. If the clinical or image interpretation does not parallel your findings or if I can be of any further assistance please contact me.

**Sebastian Schaub**, Sebastian Schaub, DVM, Dr. med. vet. DipECVDI  
sebast.schaub@gmail.com

**INVOICE**

57594

**DATE**

4-3-23