



PATIENT PRESENTING CLINICAL SIGNS

Nico Cindrich History: Pet presented today for a dental cleaning
Abnormal PE/Chem/CBC/UA Results:

SPECIES COMPUTED TOMOGRAPHIC STUDY OF THE SKULL

Canine A high resolution pre- and post-contrast CT study of the skull is provided for review.

COMPUTED TOMOGRAPHIC FINDINGS

BREED

PitBull Triadan 101&102 present a significant periapical widening of the periodontal space with lysis of the dorsal osseous lamella and perforation of the nasal cavity. The remainder of the dentition present without evidence of relevant periodontal disease.

SEX

Neutered Male

The nasal cavity presents the expected aerated spaces between thin & even conchae and turbinates with smooth mucosal lining.

AGE

9 Years

Both tympanic bullae are aerated, the mucosal lining is not seen, the bony wall is smooth and thin. The external ear canals are within normal limits.

COMPUTED TOMOGRAPHIC DIAGNOSIS

- Periodontal granuloma triadan 101&102 with oronasal fistula formation

INTERPRETED BY

Sebastian Schaub,
DVM Dr. med. vet.
DipECVDI

INTERPRETATION OF THE FINDINGS & FURTHER RECOMMENDATIONS

Triadan 101&102 present evidence of periapical granuloma formation with potential oronasal fistula formation. A complete dental workup has already been performed.

HOSPITAL NAME

Cranberry Holistic PC

REFERRING VET

Dr. Cynthia Maro



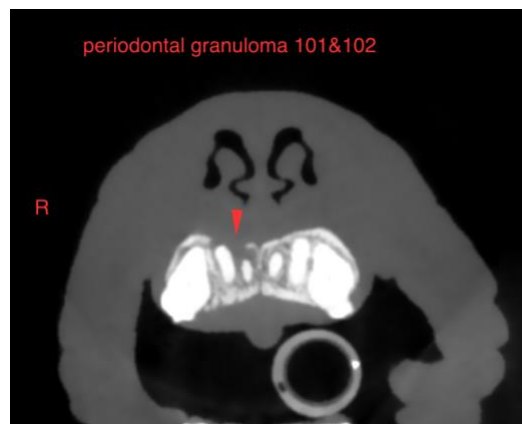

INVOICE

14948

DATE

4/29/22



PATIENT

Nico Cindrich

The information and recommendations provided are based on the images presented by the referring veterinarian/sonographer. No evaluation can be communicated regarding pathology that was not visible in the image/video clips provided.

SPECIES

Canine

Thank you for this referral. If the clinical or image interpretation does not parallel your findings or if I can be of any further assistance please contact me.

Sebastian Schaub, Sebastian Schaub, DVM, Dr. med. vet. DipECVDI
sebast.schaub@gmail.com

BREED

PitBull

SEX

Neutered Male

AGE

9 Years

INTERPRETED BY

Sebastian Schaub,
DVM Dr. med. vet.
DipECVDI

HOSPITAL NAME

Cranberry Holistic PC

REFERRING VET

Dr. Cynthia Maro

INVOICE

14948

DATE

4/29/22