

**PATIENT PRESENTING CLINICAL SIGNS**

Wilson Epstein Subcutaneous mass right dorsal shoulder. **MICROSCOPIC FINDINGS: PROBABLE MELANOMA**

COMPUTED TOMOGRAPHY OF THE THORAX

SPECIES A high resolution pre- and post-contrast CT study of the thorax is provided for review.

Canine **COMPUTED TOMOGRAPHIC FINDINGS**

In the subcutaneous tissue lateral to T8, a soft tissue attenuating nodule, measuring 16 mm in size is seen.

BREED

Standard Poodle

The sternal, cranial mediastinal and tracheobronchial lymph nodes are small elongated with a normal short-to-long-axis-ratio is < 0.5, the attenuation and contrast enhancement pattern is uniform and considered within normal limits.

SEX

Intact Male

The cardiovascular structures including the pulmonary vasculature are within normal limits.

The bronchial tree presents with regular branching and tapers uniformly towards the periphery as expected, the bronchial walls are thin and smooth. The bronchus-to-artery ratio is within normal limits.

AGE

2 Years

The lung parenchyma presents the expected architecture and attenuation behavior.

Small incidental gas pockets are seen within the esophageal lumen, there is no evidence of abnormal dilation.

COMPUTED TOMOGRAPHIC DIAGNOSIS**INTERPRETED BY**

Sebastian Schaub, DVM
Dr. med. vet. DipECVDI

- Subcutaneous nodule right dorsolateral thoracic wall, level with T8
- No evidence of pulmonary metastatic disease

HOSPITAL NAME

Mobile Pet Imaging

INTERPRETATION OF THE FINDINGS & FURTHER RECOMMENDATIONS

The subcutaneous nodule is considered as the described subcutaneous lesion – possible melanoma. Complete surgical excision of the nodule is feasible.

The remainder of the thorax present without abnormalities.

REFERRING VET

Meaux

INVOICE

51752

DATE

4-26-22



PATIENT

Wilson Epstein

SPECIES

Canine

BREED

Standard Poodle

SEX

Intact Male

AGE

2 Years

INTERPRETED BY

Sebastian Schaub, DVM
Dr. med. vet. DipECVDI

HOSPITAL NAME

Mobile Pet Imaging



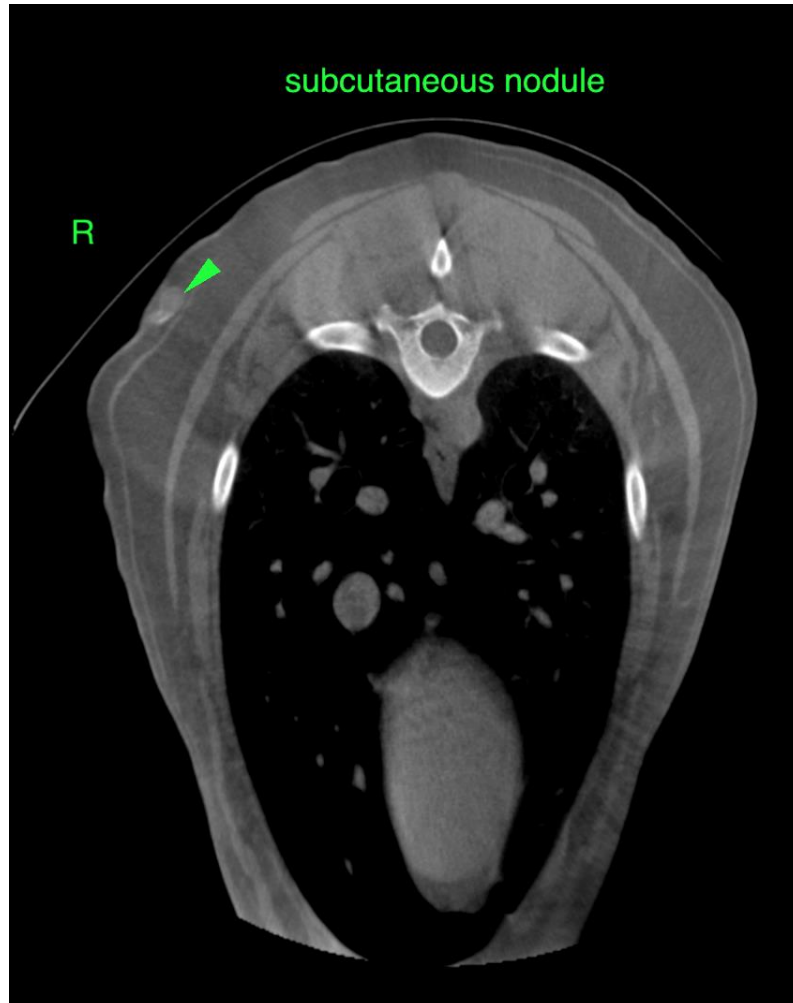

REFERRING VET

Meaux

The information and recommendations provided are based on the images presented by the referring veterinarian/sonographer. No evaluation can be communicated regarding pathology that was not visible in the image/video clips provided.

INVOICE

51752

Thank you for this referral. If the clinical or image interpretation does not parallel your findings or if I can be of any further assistance please contact me.

Sebastian Schaub, Sebastian Schaub, DVM, Dr. med. vet. DipECVDI
sebast.schaub@gmail.com

DATE

4-26-22