



PATIENT

Winslow Ramsey

SPECIES

Canine

BREED

English Lab

SEX

Neutered Male

AGE

7

WEIGHT

34

INTERPRETED BY

Sebastian Schaub, DVM
Dr. med. vet. DipECVCI

IMAGING PERFORMED BY

David

HOSPITAL NAME

ASC Oceanside

REFERRING VET

Dr. Infernuso

INVOICE

36741

DATE

4/23/26

PRESENTING CLINICAL SIGNS

History: stiff gait front limbs
Abnormal PE/Chem/CBC/UA Results:

COMPUTED TOMOGRAPHIC STUDY OF THE ELBOW JOINTS

A high-resolution plain CT study of the elbow joints is provided for review.

COMPUTED TOMOGRAPHIC FINDINGS

The periarticular bones of both elbow joints present moderate osteophyte new bone formation. The medial coronoid process of both elbow joints is irregular and has a heterogeneous density. At the craniomedial aspect of the medial coronoid process of the right elbow joint.

COMPUTED TOMOGRAPHIC DIAGNOSIS

- Fragmented medial coronoid process (FCP) right elbow joint
- Coronoid disease left elbow joint
- Osteoarthritis elbow joint bilaterally

INTERPRETATION OF THE FINDINGS & FURTHER RECOMMENDATIONS

The CT findings are consistent with bilateral elbow dysplasia and secondary degenerative joint disease of the elbow joints. Arthroscopy/arthrotomy may be considered to revise the elbow joints and remove the osseous fragment/nonvital tip of the medial coronoid process to avoid further damage. Due to the irreversible degenerative changes, lameness can persist or reoccur after exercise.



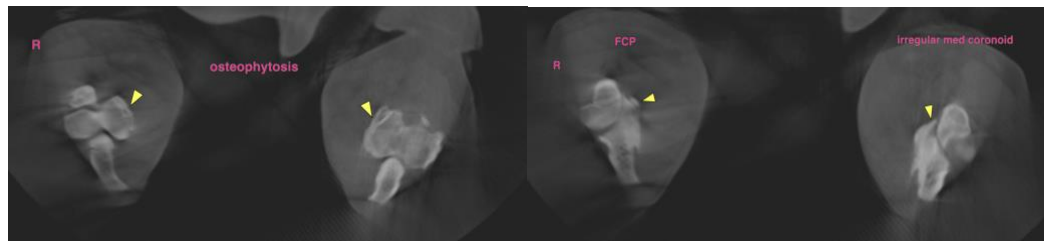

The information and recommendations provided are based on the images presented by the referring veterinarian/sonographer. No evaluation can be communicated regarding pathology that was not visible in the image/video clips provided.

Thank you for this referral. If the clinical or image interpretation does not parallel your findings or if I can be of any further assistance please contact me.

Sebastian Schaub, DVM, Dr. med. vet. DipECVCI
info@sonopath.com