



## PATIENT

Shilo Screen

## SPECIES

Canine

## BREED

Australian Kelpie

## SEX

FS

## AGE

10

## WEIGHT

25

## INTERPRETED BY

Sebastian Schaub, DVM  
Dr. med. vet.  
DipECVDI

## IMAGING PERFORMED BY

Henry Xue

## HOSPITAL NAME

Belconnen Veterinary  
Centre

## REFERRING VET

Henry Xue

## INVOICE

74762

## DATE

4-22-26

## PRESENTING CLINICAL SIGNS

lip SCC complete excision  
staging purpose  
bilaterally enlarged prescap lymph nodes  
Abnormal PE/Chem/CBC/UA Results: wnl

## COMPUTED TOMOGRAPHY OF THE THORAX AND ABDOMEN

A pre- and post-contrast CT study of the thorax and abdomen in a bone and soft tissue reconstruction is provided for review.

## COMPUTED TOMOGRAPHIC FINDINGS

### Thorax

Along the thoracic & lumbar spine, multifocal spondylosis formation is seen.

Multiple lipomas are seen along the thoracic wall.

The tendon of the left supraspinatus muscle presents moderate granular mineralization. The periarticular bones of both shoulder joints present mild to moderate osteophyte new bone formation.

The superficial cervical lymph nodes are considered normal in size and shape. The axillary lymph nodes are prominent.

The sternal, cranial mediastinal and tracheobronchial lymph nodes are small elongated with a normal short-to-long-axis-ratio is < 0.5, the attenuation and contrast enhancement pattern is uniform and considered within normal limits.

The cardiovascular structures including the pulmonary vasculature are within normal limits.

The bronchial tree presents with regular branching and tapers uniformly towards the periphery as expected, the bronchial walls are thin and smooth. The bronchus-to-artery ratio is within normal limits.

The lung parenchyma presents the expected architecture and attenuation behavior.

Small incidental gas pockets are seen within the esophageal lumen; there is no evidence of abnormal dilation.

### Abdomen

The serosal fat presents normal attenuation behavior. There is no evidence of peritoneal effusion or peritonitis.

Both kidneys present within normal limits for size, shape and organ architecture. After contrast administration, a bilaterally symmetric and uniform nephro- and pyelogram is noted.

The adrenal glands are within normal limits for size, shape and organ architecture.

Both liver and spleen present with normal shape, even surface, uniformly attenuating parenchyma and homogeneous contrast enhancement, unremarkable.

The portal vein presents a normal order of its tributary veins and intrahepatic branching. No abnormal vessel is noted inside and outside of the liver parenchyma.

The pancreas is evenly contoured; the pancreatic parenchyma is homogeneous and presents uniform contrast enhancement.



## PATIENT

Shilo Screen

## SPECIES

Canine

## BREED

Australian Kelpie

## SEX

FS

## AGE

10

## WEIGHT

25

## INTERPRETED BY

Sebastian Schaub, DVM  
Dr. med. vet.  
DipECVDI

## IMAGING PERFORMED BY

Henry Xue

## HOSPITAL NAME

Belconnen Veterinary  
Centre

## REFERRING VET

Henry Xue

## INVOICE

74762

## DATE

4-22-26

The position, delineation, wall and content of the gastrointestinal tract are considered within normal limits throughout.

Both coxofemoral joints present moderate osteophyte new bone formation.

## COMPUTED TOMOGRAPHIC DIAGNOSIS

- Mild lymphadenopathy axillary lymph node bilaterally
- Multiple lipomas along the thoracic wall
- Calcifying tendinopathy left supraspinatus tendon
- Osteoarthritis shoulder joints bilaterally
- Spondylosis deformans
- No evidence of pulmonary metastatic disease

## INTERPRETATION OF THE FINDINGS & FURTHER RECOMMENDATIONS

The prominent axillary lymph nodes are most consistent with reactive lymphoid hyperplasia – FNA sampling can be performed for specification.

No additional clinically relevant abnormalities are appreciated throughout the thorax and abdomen.



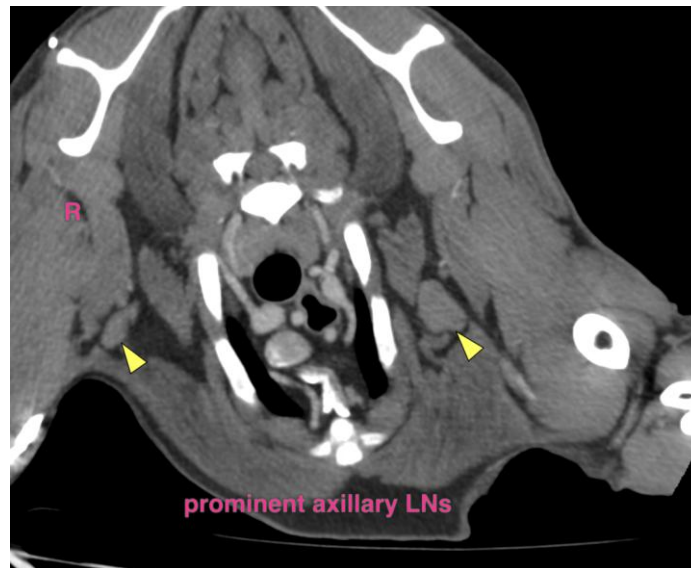

The information and recommendations provided are based on the images presented by the referring veterinarian/sonographer. No evaluation can be communicated regarding pathology that was not visible in the image/video clips provided.

Thank you for this referral. If the clinical or image interpretation does not parallel your findings or if I can be of any further assistance please contact me.

**Sebastian Schaub**, Sebastian Schaub, DVM, Dr. med. vet. DipECVDI  
[info@sonopath.com](mailto:info@sonopath.com)