



PATIENT

Harley Santopierto

SPECIES

Canine

BREED

Labradoodle

SEX

MN

AGE

6

WEIGHT

30.8

INTERPRETED BY

Sebastian Schaub, DVM
Dr. med. vet.
DipECVDI

IMAGING PERFORMED BY

David

HOSPITAL NAME

Animal Surgical Center
- Oceanside

REFERRING VET

Kam

INVOICE

74613

DATE

4-15-26

PRESENTING CLINICAL SIGNS

10x7 cm mass on left dorsal skull was palpated.
2x2 cm mass on left dorsal thorax region
mass dorsal skull r/o STS vs lipoma vs fibrosarcoma vs others

COMPUTED TOMOGRAPHY OF THE SKULL & THORAX

A high resolution pre- and post-contrast CT study of the skull and thorax are provided for review.

COMPUTED TOMOGRAPHIC FINDINGS

Skull

The pictured parts of the dentition are complete and unremarkable in all jaw quadrants.

The nasal cavity presents the expected aerated spaces between thin & even conchae and turbinates with smooth mucosal lining.

Both temporomandibular joints present congruent joint spaces with even subchondral bone surfaces and are considered within normal limits.

Both tympanic bullae are aerated, the mucosal lining is not seen, the bony wall is smooth and thin. The external ear canals are within normal limits.

The brain presents no deviation from normal anatomy and symmetry. The brain parenchyma is homogeneous and within normal limits for attenuation and distribution of contrast enhancement. The ventricular system is non-dilated and symmetric.

In the subcutaneous tissue at the left dorsolateral aspect of the calvarium, an ovoidal shaped, central mild hypoattenuating and peripherally contrast enhancing mass is seen; measuring 8.4 x 5.0 x 10.9 cm.

The medial of the right mandibular lymph nodes is mildly prominent.

Thorax

In the subcutaneous tissue at the left laterodorsal thoracic wall, level with the 9th and 10th, a well-defined, ovoid shaped soft tissue attenuating nodule is visible; measuring 2.7 x 1.4 x 3.2 cm.

At the cranioproximal aspect of the major tubercle of the left humerus, in the distal segment of the supraspinatus tendon, granular mineralization is appreciated.

The sternal, cranial mediastinal and tracheobronchial lymph nodes are small elongated with a normal short-to-long-axis-ratio is < 0.5, the attenuation and contrast enhancement pattern is uniform and considered within normal limits.

The cardiovascular structures including the pulmonary vasculature are within normal limits.

The bronchial tree presents with regular branching and tapers uniformly towards the periphery as expected, the bronchial walls are thin and smooth. The bronchus-to-artery ratio is within normal limits.

The lung parenchyma presents the expected architecture and attenuation behavior.

Small incidental gas pockets are seen within the esophageal lumen; there is no evidence of abnormal dilation.



PATIENT

Harley Santopierto

SPECIES

Canine

BREED

Labradoodle

SEX

MN

AGE

6

WEIGHT

30.8

INTERPRETED BY

Sebastian Schaub, DVM
Dr. med. vet.
DipECVDI

IMAGING PERFORMED BY

David

HOSPITAL NAME

Animal Surgical Center
- Oceanside

REFERRING VET

Kam

INVOICE

74613

DATE

4-15-26

COMPUTED TOMOGRAPHIC DIAGNOSIS

- Subcutaneous soft tissue mass left dorsal aspect of the neurocranium – possibly cavitated
- Subcutaneous soft tissue mass left laterodorsal thoracic wall
- Lymphadenopathy right mandibular lymph node
- No evidence of pulmonary metastatic disease

INTERPRETATION OF THE FINDINGS & FURTHER RECOMMENDATIONS

The subcutaneous mass at the left dorsolateral aspect of the neurocranium might be cavitory and can present either benign seroma or hematoma formation or (cystic) soft tissue neoplasia (e.g. sarcoma). Ultrasound can be used to confirm/rule out the supposed cystic character. Complete surgical resection appears feasible.

FNA sampling of the subcutaneous mass at the left thoracic wall can be performed for specification.





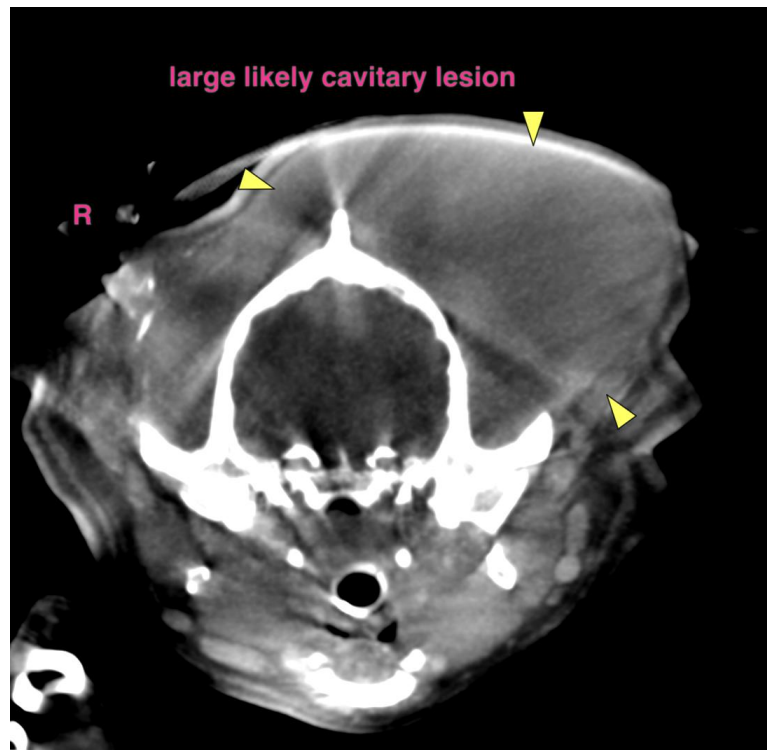

PATIENT

Harley Santopiero

SPECIES

Canine

BREED

Labradoodle

SEX

MN

AGE

6

WEIGHT

30.8

INTERPRETED BY

Sebastian Schaub, DVM
Dr. med. vet.
DipECVDI

IMAGING PERFORMED BY

David

HOSPITAL NAME

Animal Surgical Center
- Oceanside

REFERRING VET

Kam

INVOICE

74613

DATE

4-15-26





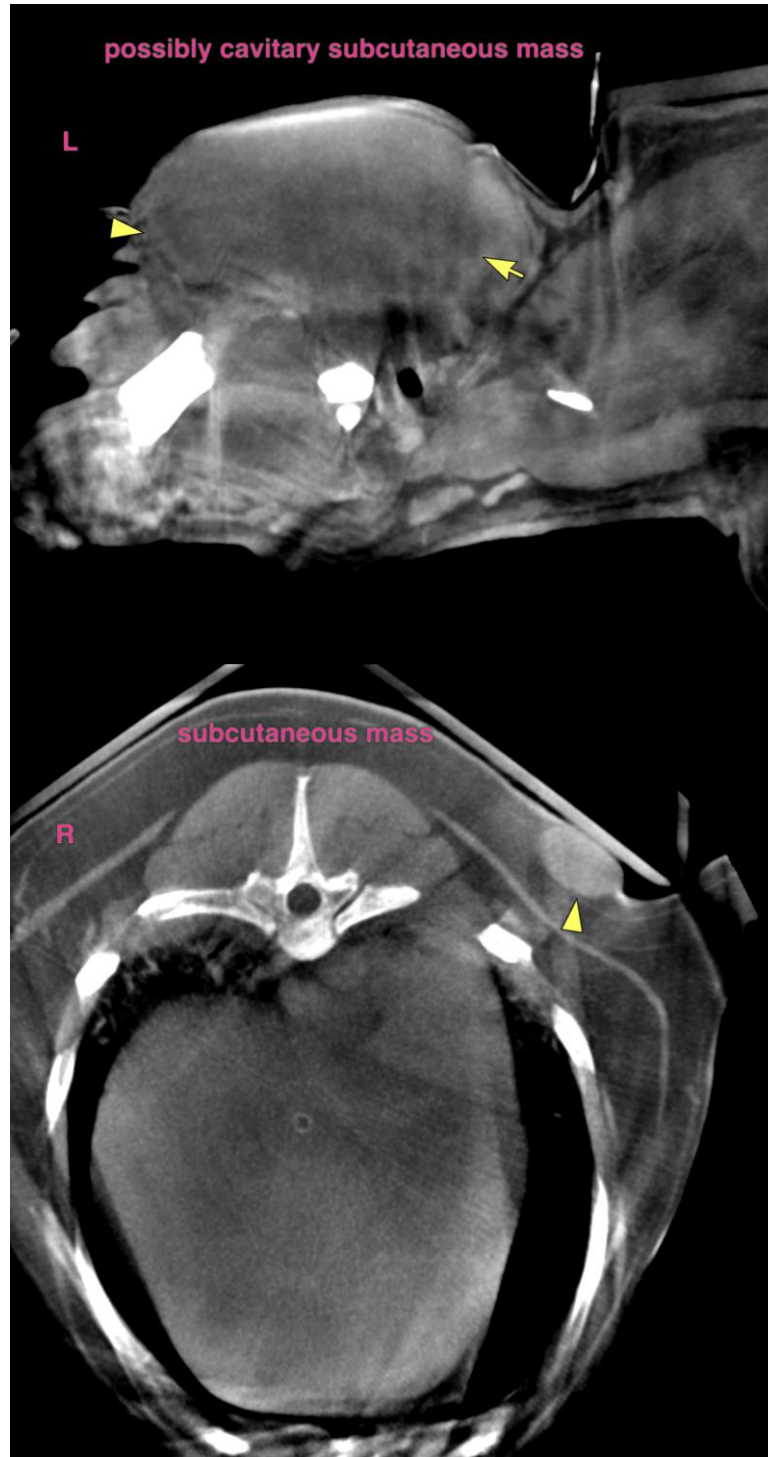

PATIENT

Harley Santopierito

SPECIES

Canine

BREED

Labradoodle

SEX

MN

AGE

6

WEIGHT

30.8

INTERPRETED BY

Sebastian Schaub, DVM
Dr. med. vet.
DipECVDI

IMAGING PERFORMED BY

David

HOSPITAL NAME

Animal Surgical Center
- Oceanside

REFERRING VET

Kam

INVOICE

74613

DATE

4-15-26

The information and recommendations provided are based on the images presented by the referring veterinarian/sonographer. No evaluation can be communicated regarding pathology that was not visible in the image/video clips provided.

Thank you for this referral. If the clinical or image interpretation does not parallel your findings or if I can be of any further assistance please contact me.

Sebastian Schaub, Sebastian Schaub, DVM, Dr. med. vet. DipECVDI
info@sonopath.com